虞列伊氏解剖訓蒙圖

坤

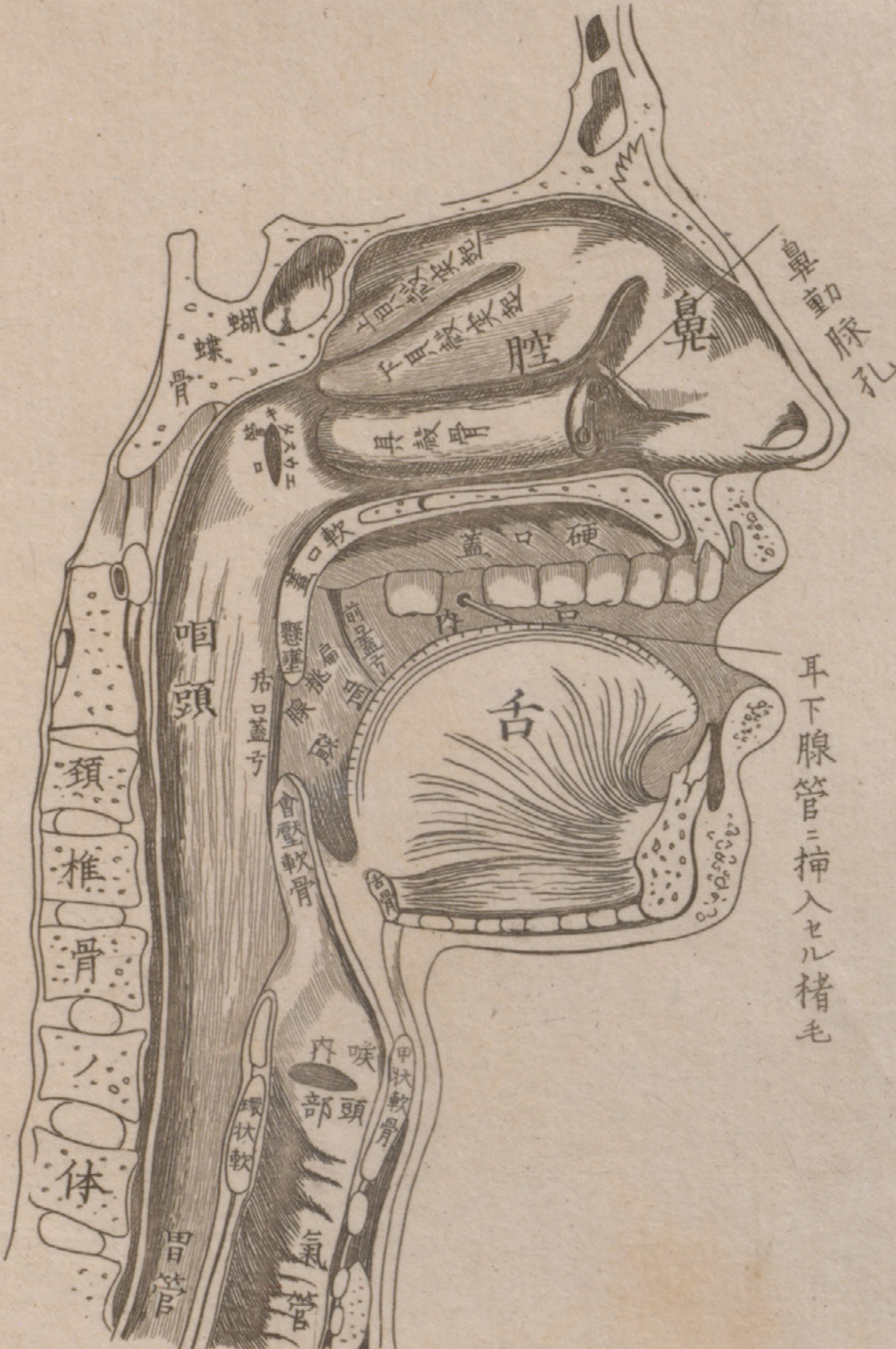
明治五壬申年刻成

官許

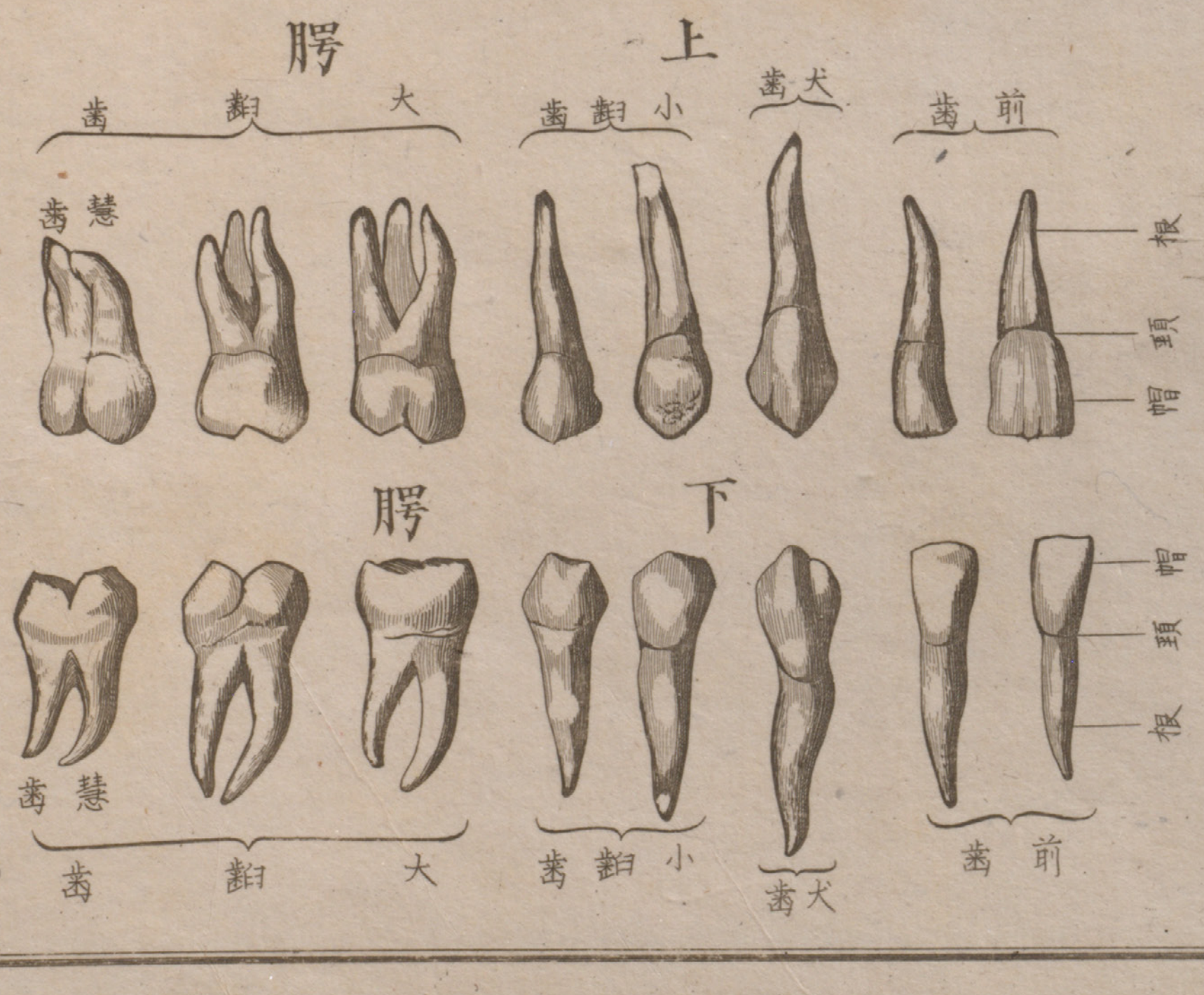
虞列伊氏解剖訓蒙圖

啓蒙義舎藏版

縦断鼻腔口内咽頭等之圖



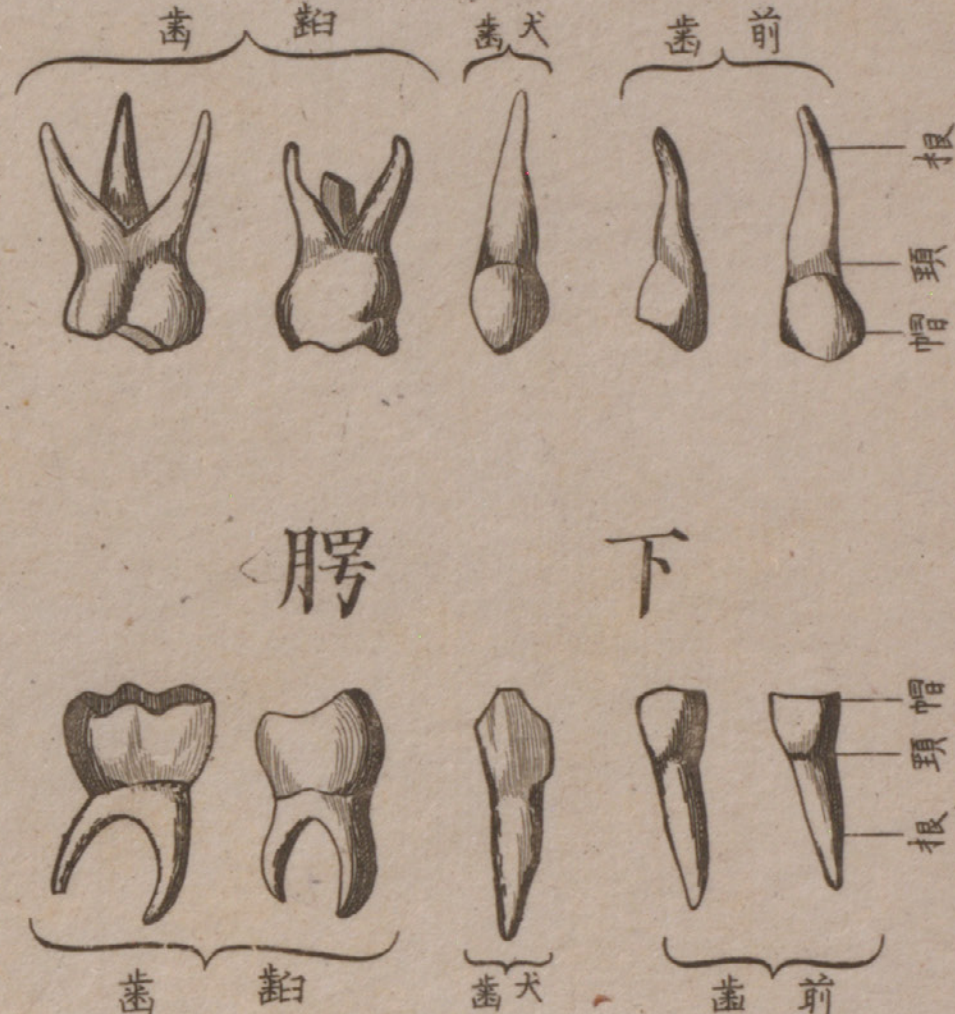
持久齒外見之圖



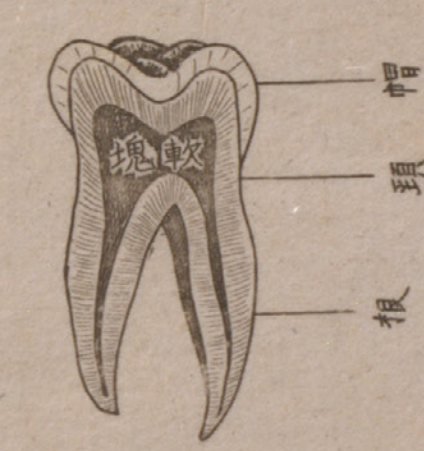
不久齒外見之圖

縦断齠

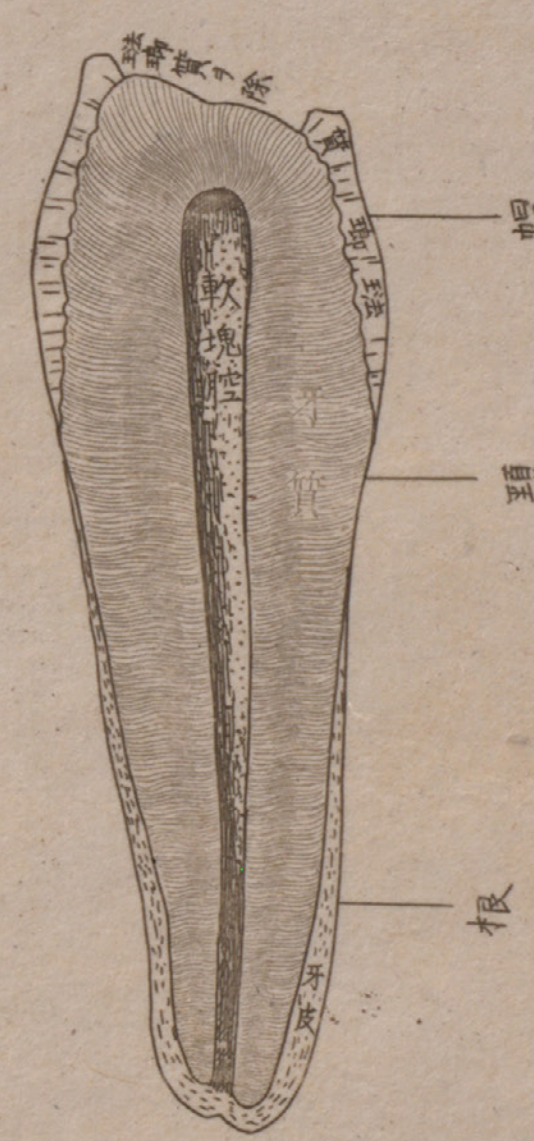
不久齒外見之圖



縦斷齣齒之圖



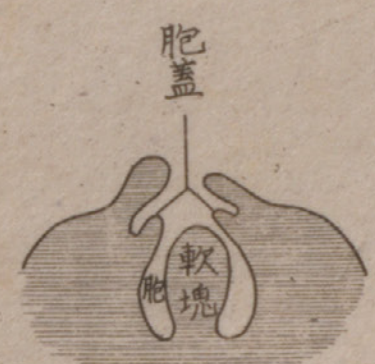
縦斷小齣齒之圖



乳頭期



胞狀期



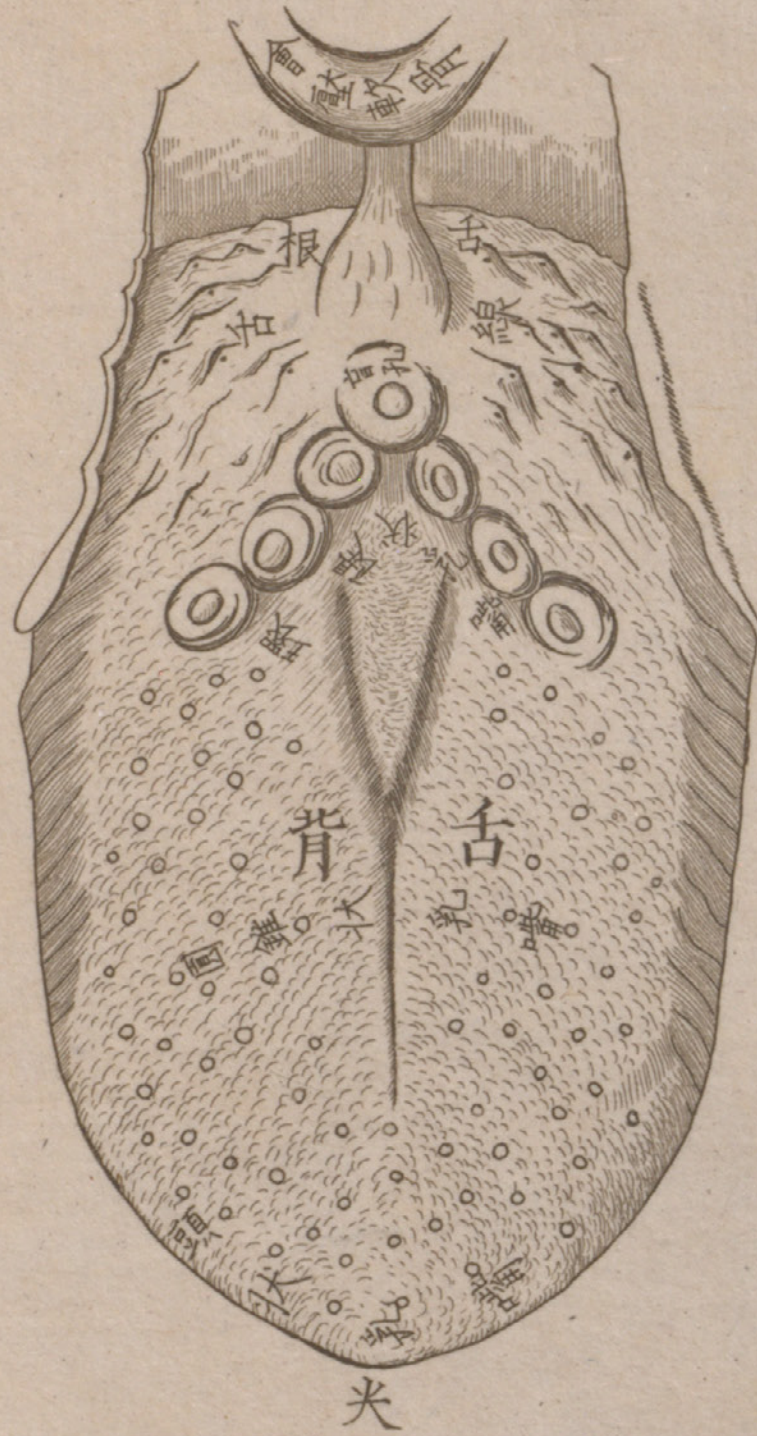
囊狀期



持久齒發育



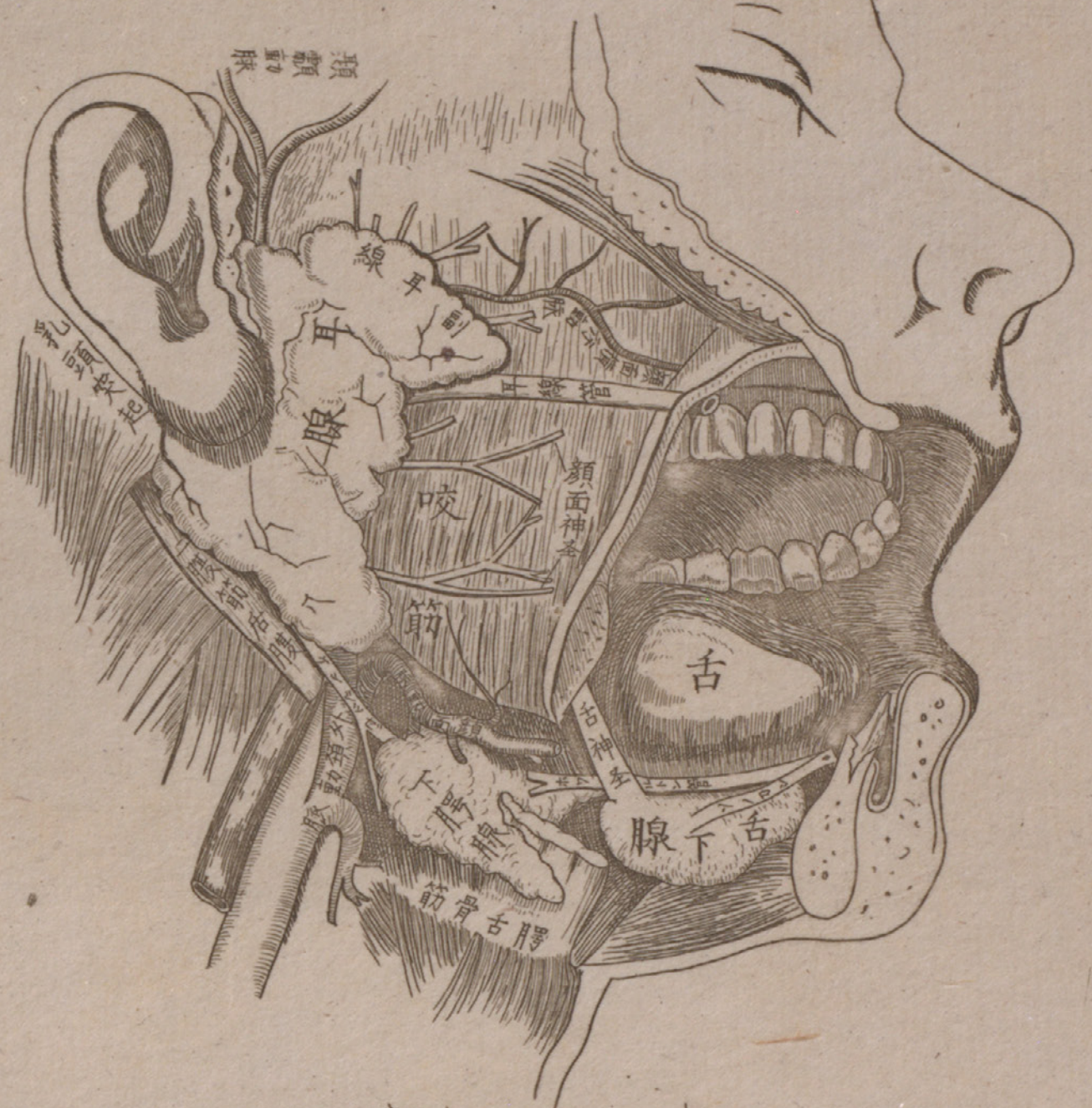
舌上面之圖



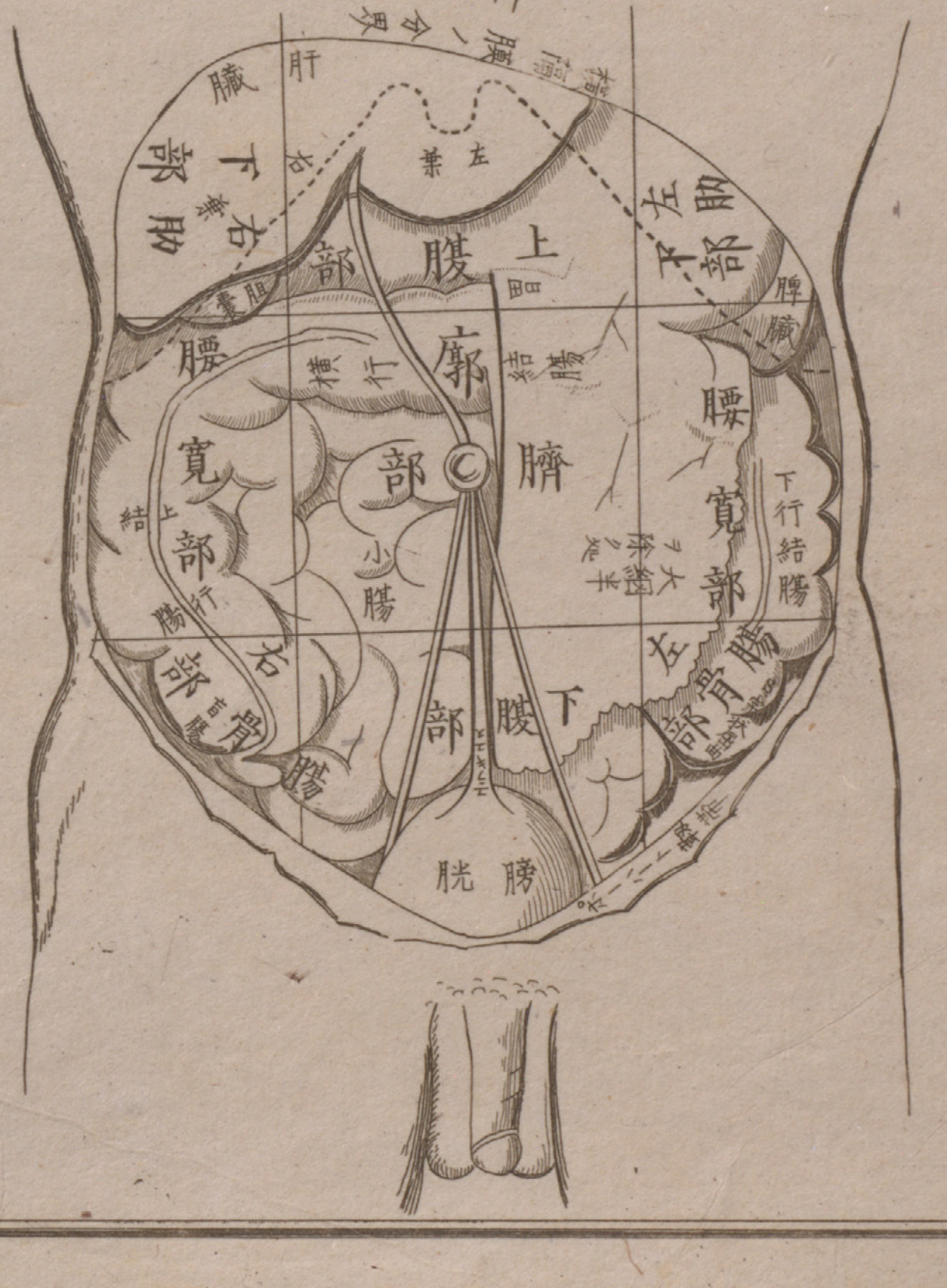
擴大三種之乳嘴之圖



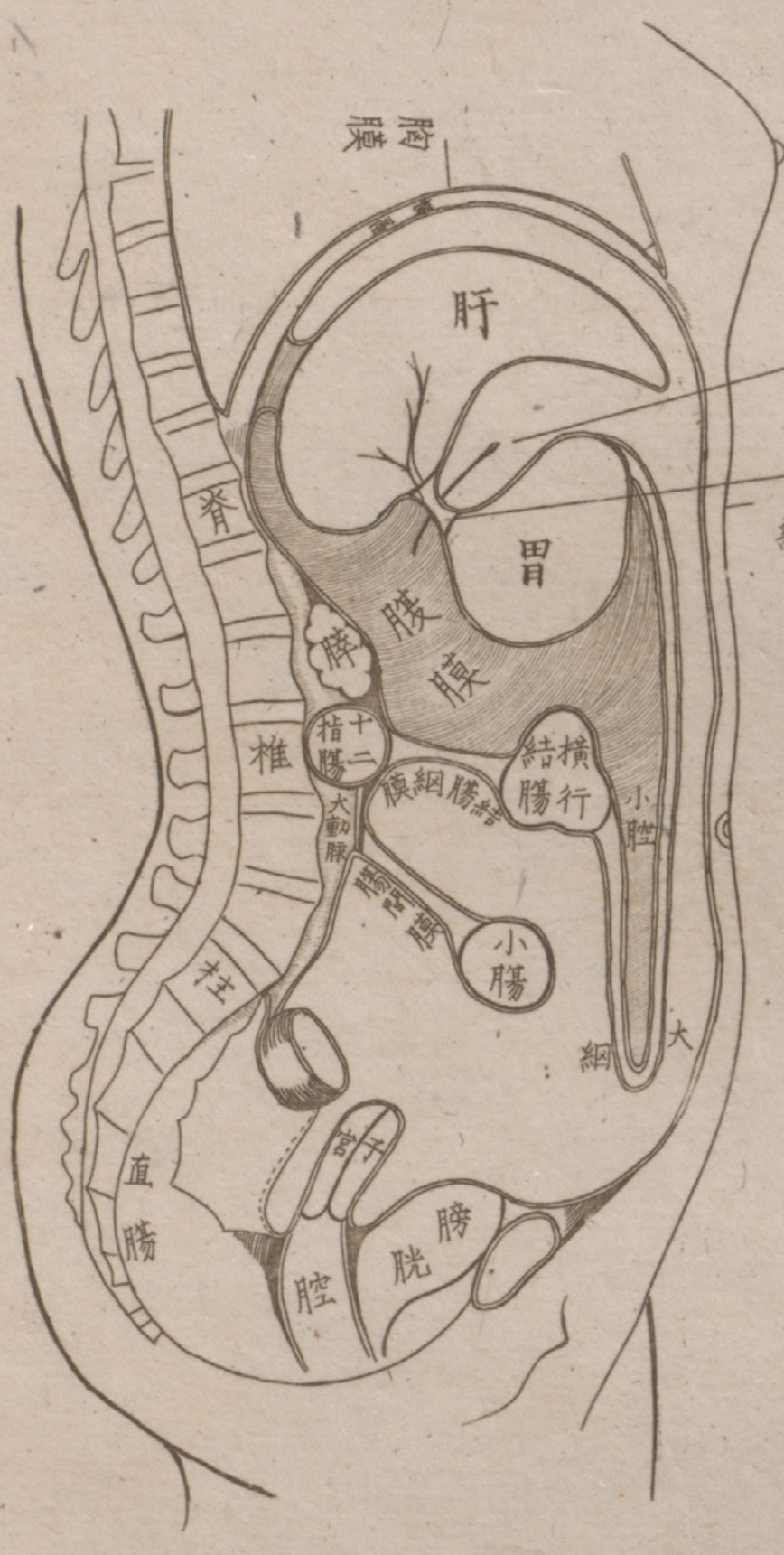
唾腺之圖



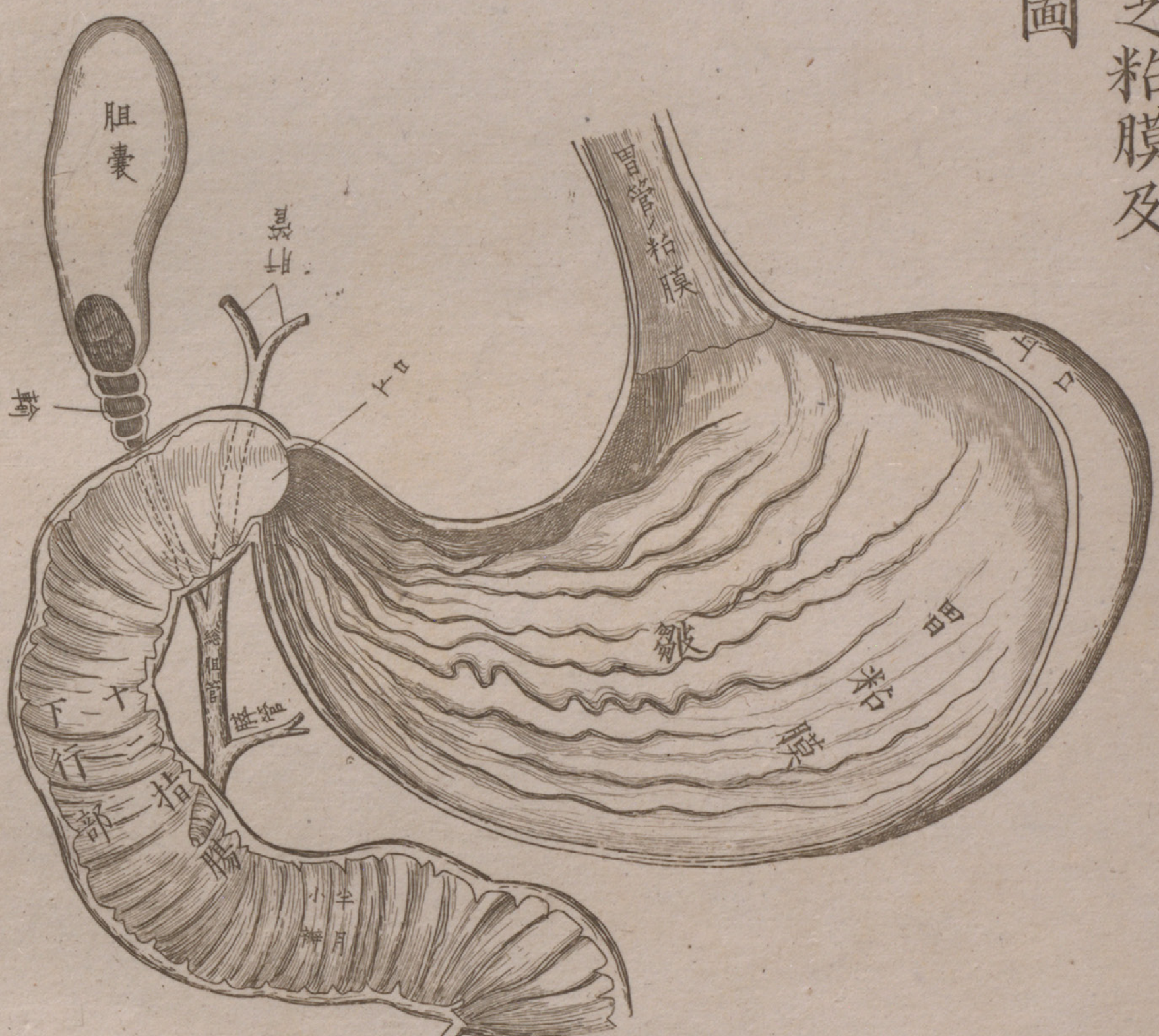
腹壁之各部及各臓位置之圖



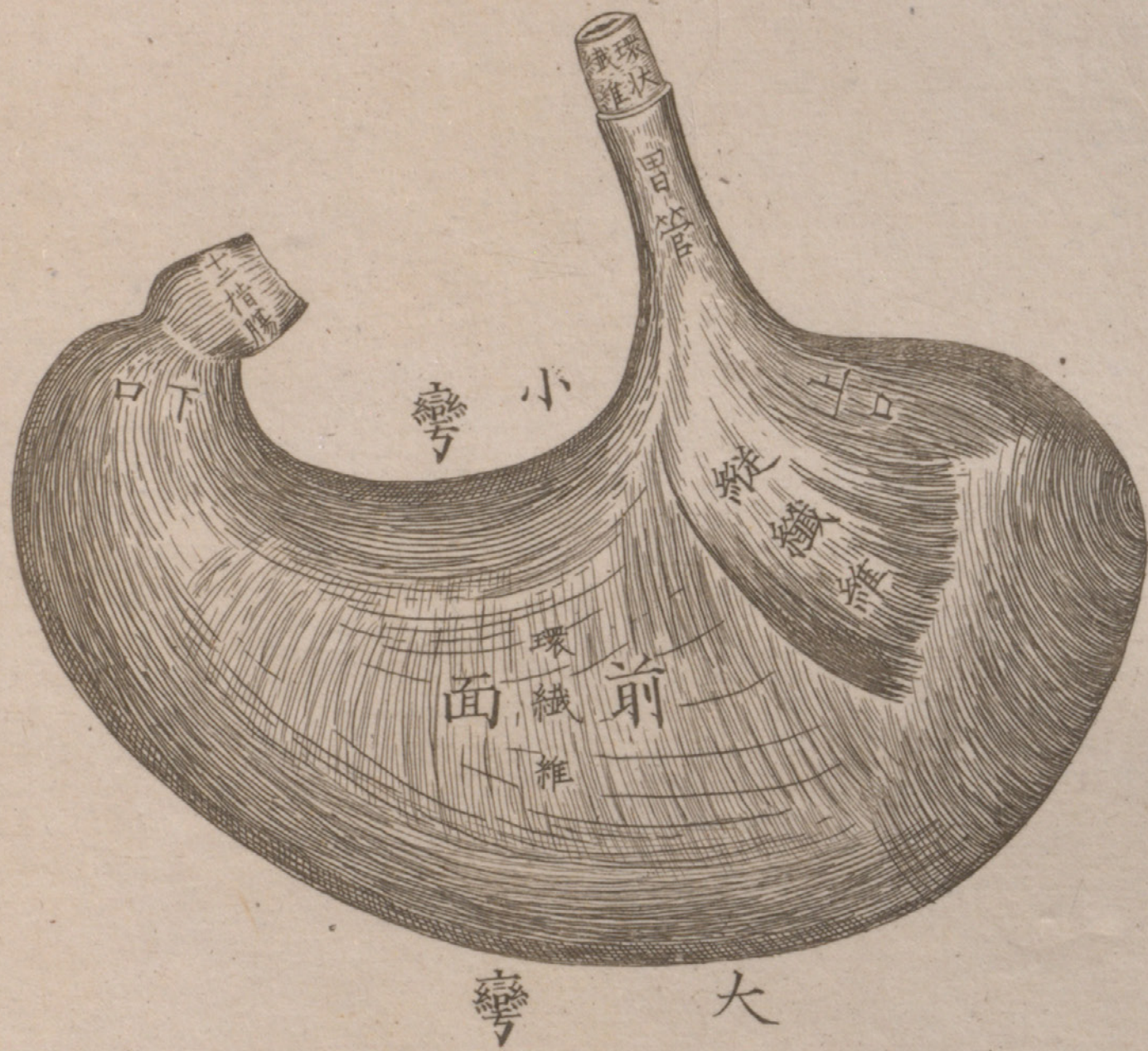
縦断腹腔示腹膜飜轉之圖



胃十二指腸之粘膜及胆汁管之圖



胃筋膜之圖



胃粘膜至細解剖之圖



腸瓣之圖



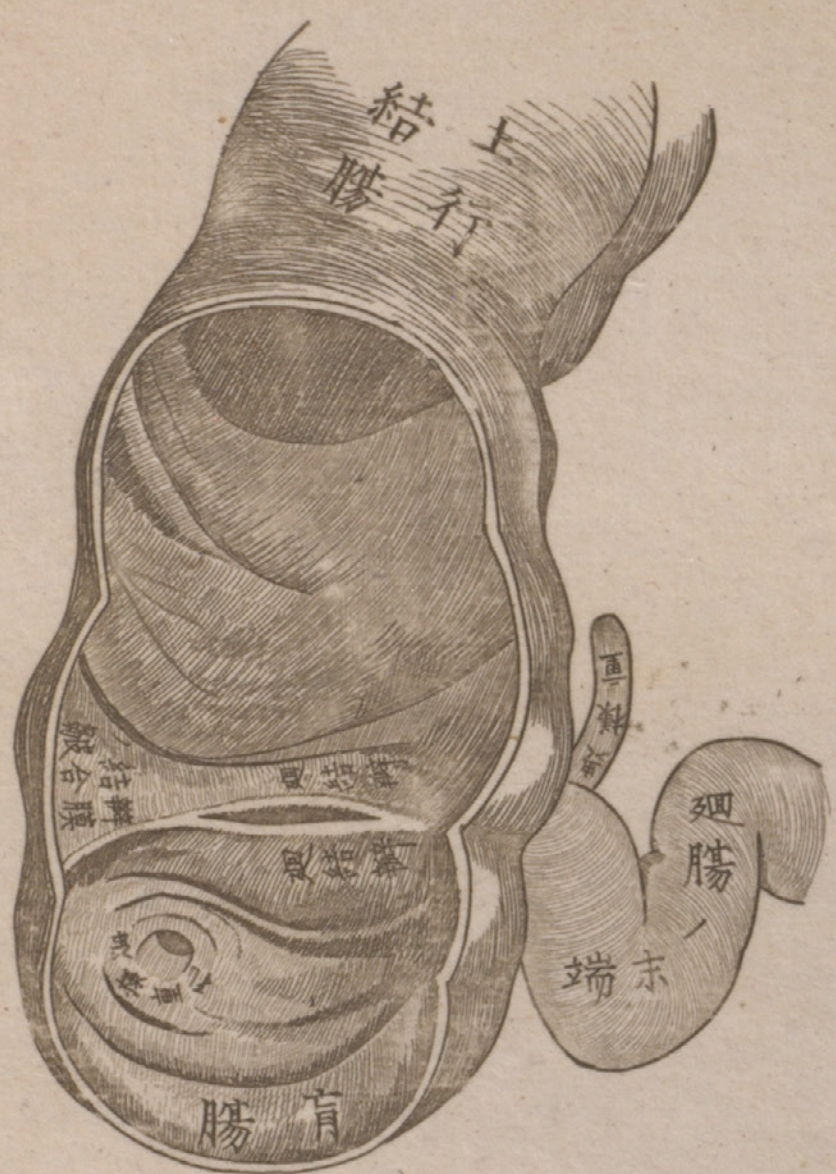
廻腸下部攢簇腺班之圖



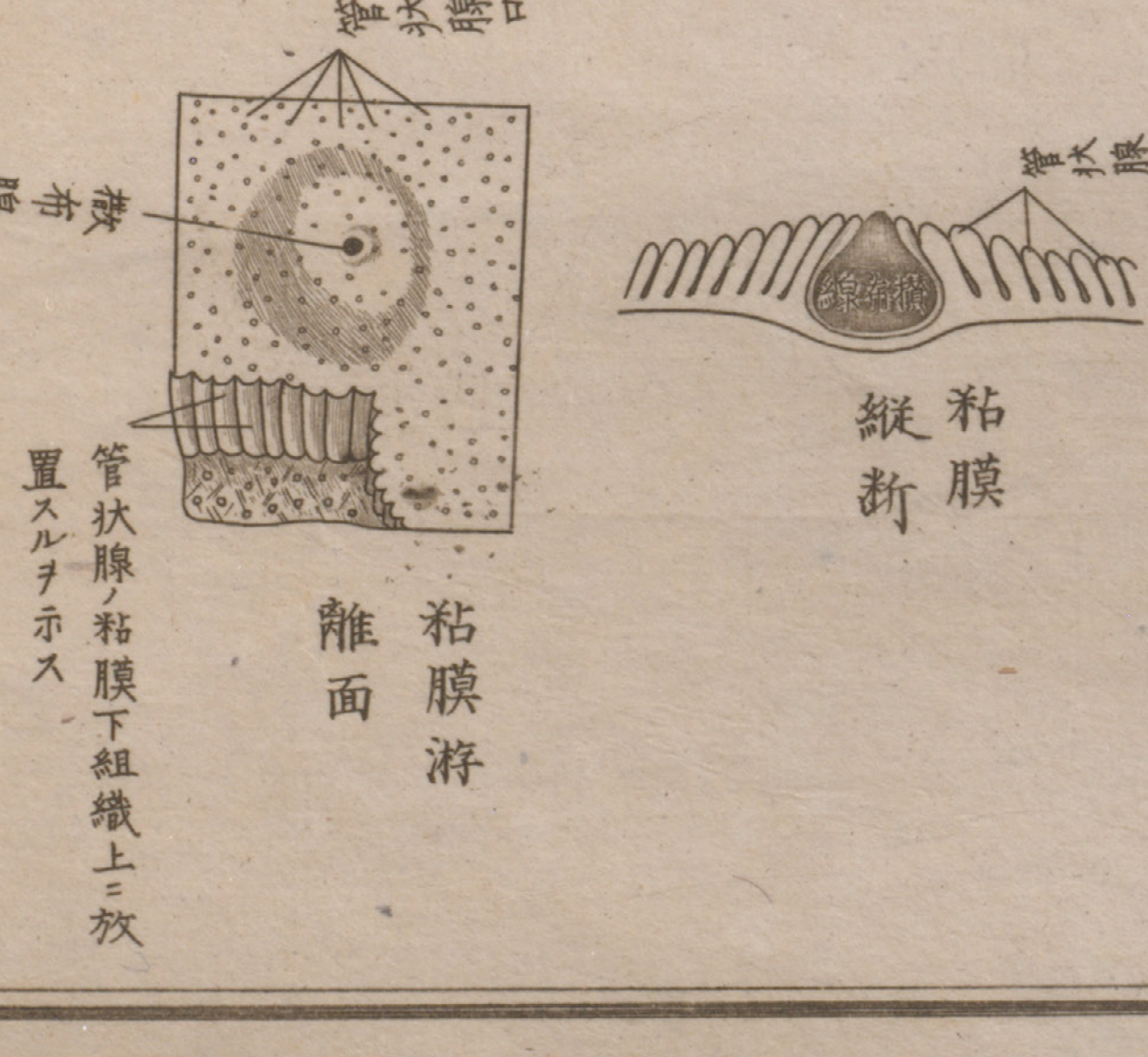
弘大上圖



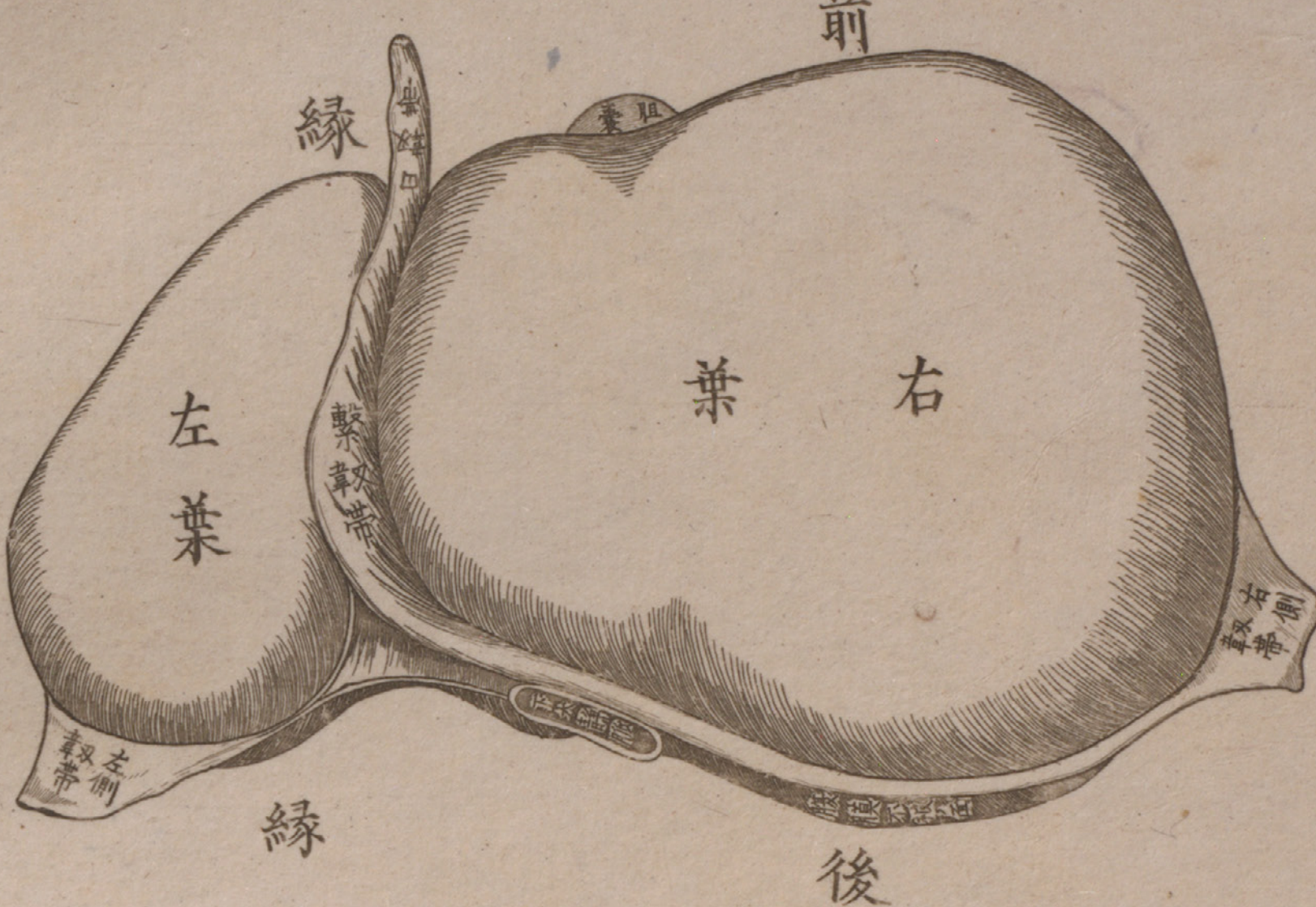
開盲腸結腸示廻結辯之圖



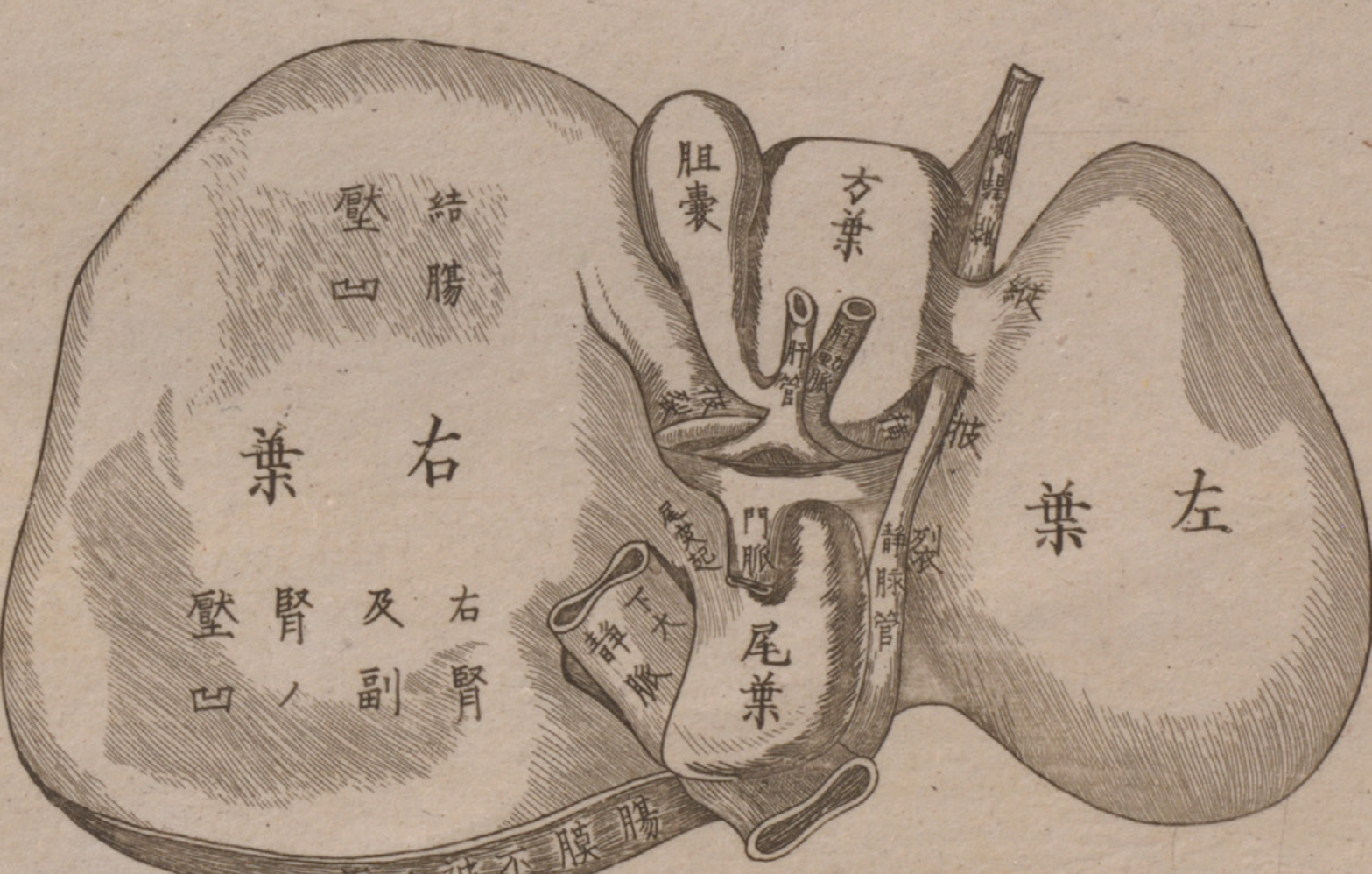
大腸微細組織之圖



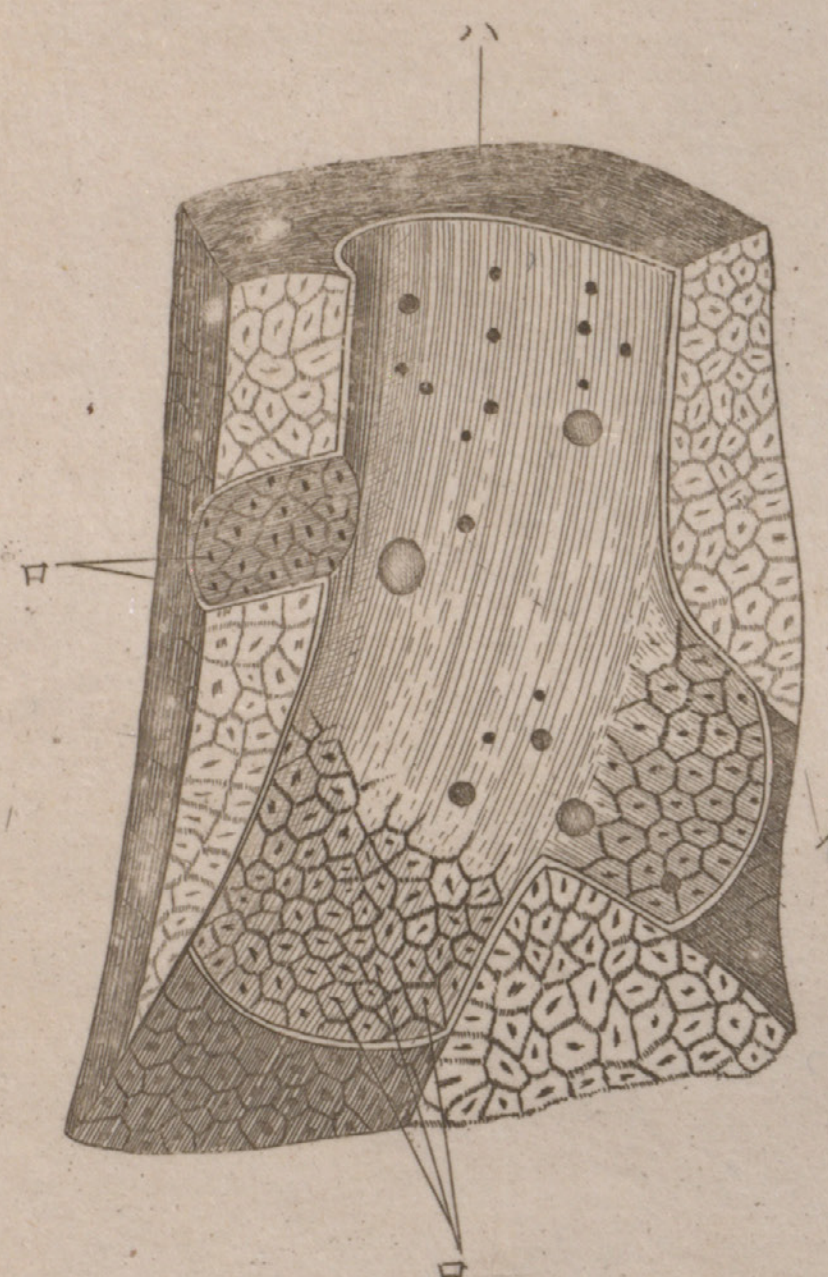
肝臓上面之圖



肝臓下面之圖

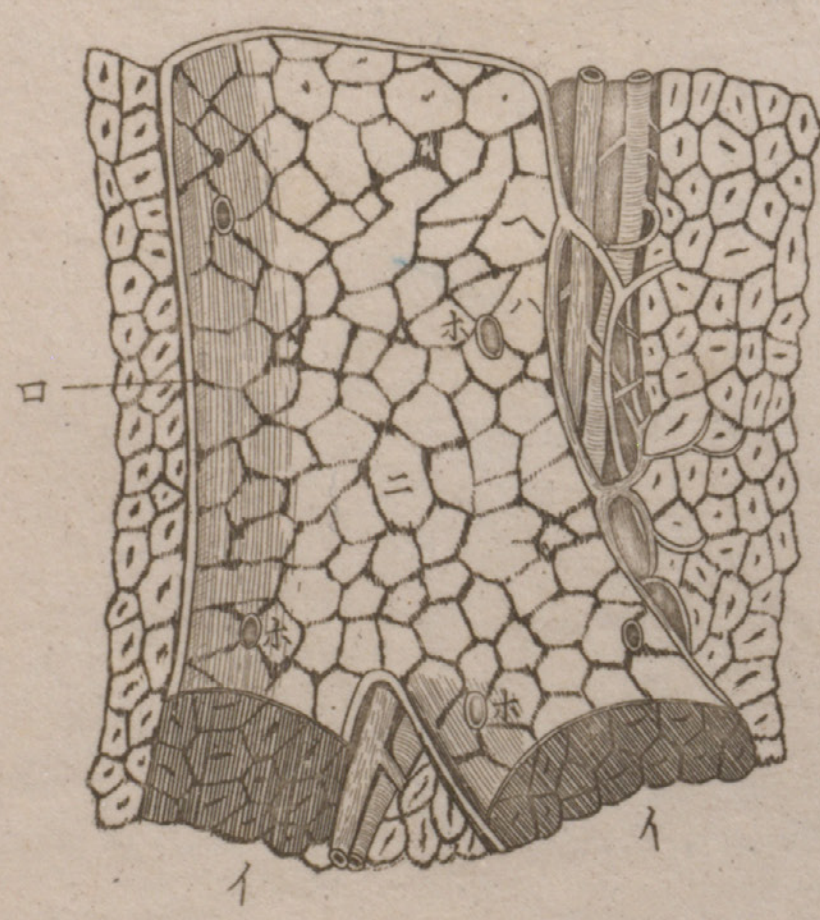


「ハ」ハ肝靜脈ノ縱斷「イ」ハ斷除セル靜脈ノ一部「ロ」ハ小葉ノ中心ニ於ケル末梢靜脈ノ口

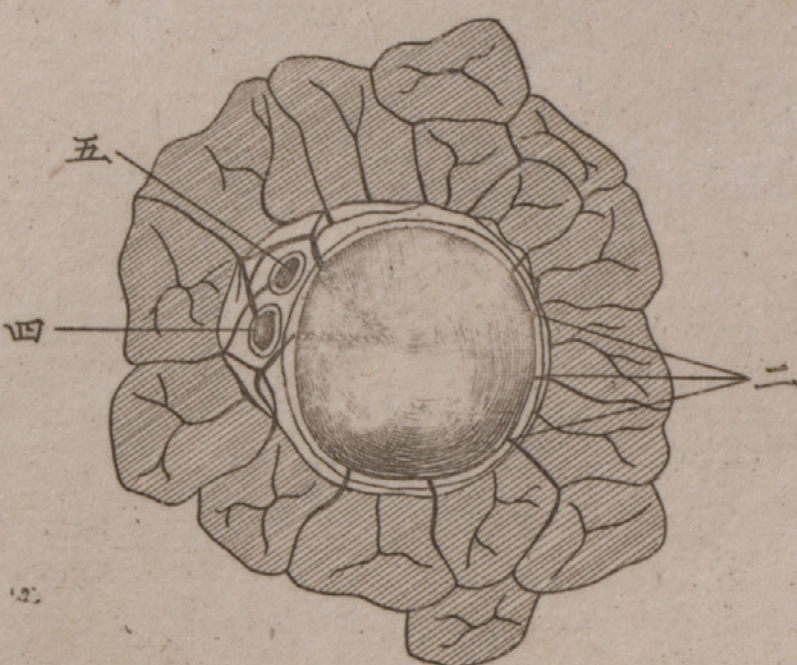


纖細門脈及門脈管縱斷之圖

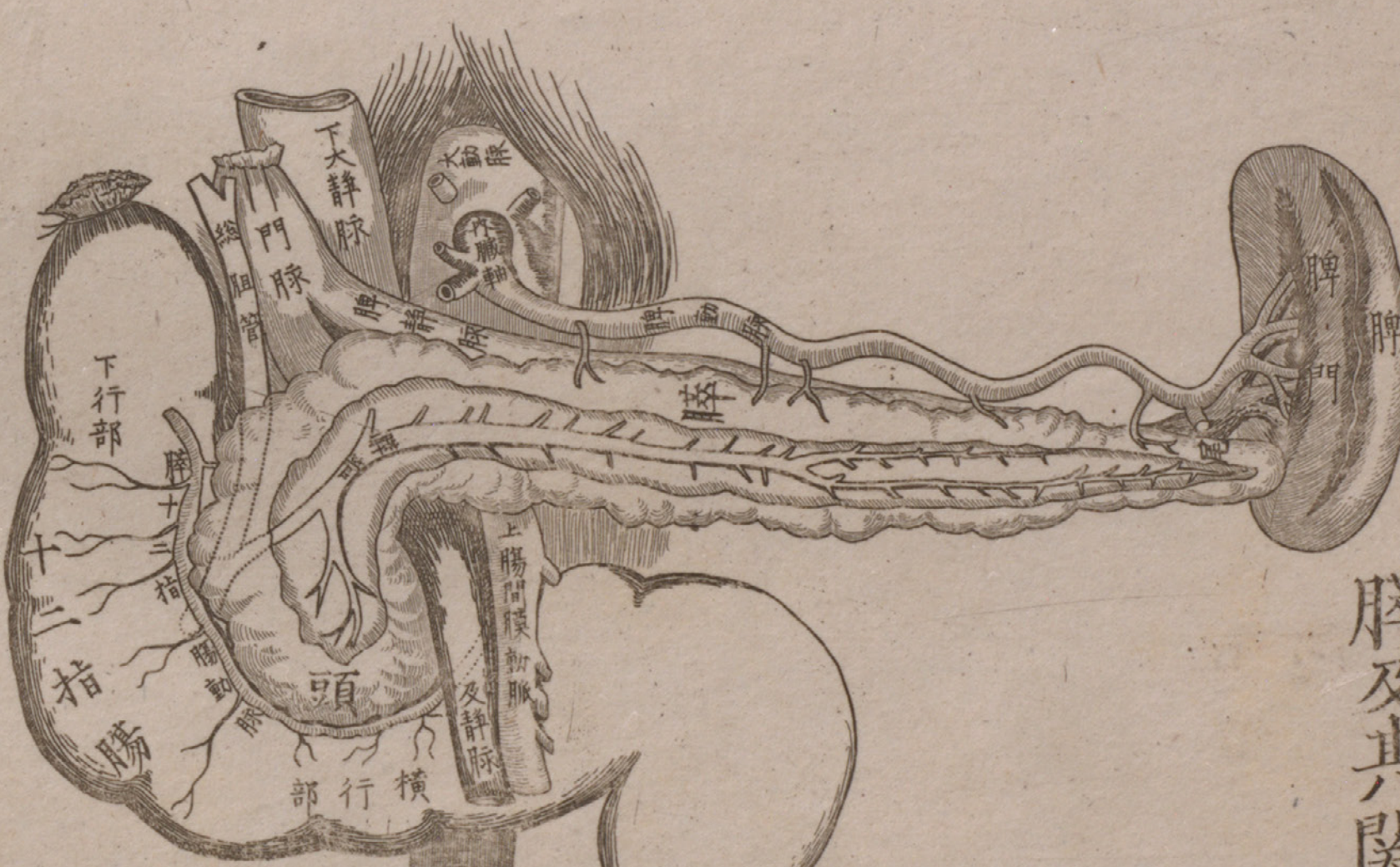
「イ」ハ斷除セル門脈ノ一部「ロ」ハ門脈管ト觸接セル脈壁「ハ」ハ肝動脈及胆管ニ因テ門脈管ヨリ分隔サレシ脈壁「ニ」ハ門脈ノ内面ニシテ其薄壁ヲ透過シ小葉ノ分畫且ツ其中間ニ位セル「ホ」ナル靜脈口ヲ見ルヲ示ス「ヘ」ハ「キールナム」氏ノ室靜脈「ト」ハ肝動脈「チ」ハ胆管



門脈管及其血管横斷之圖

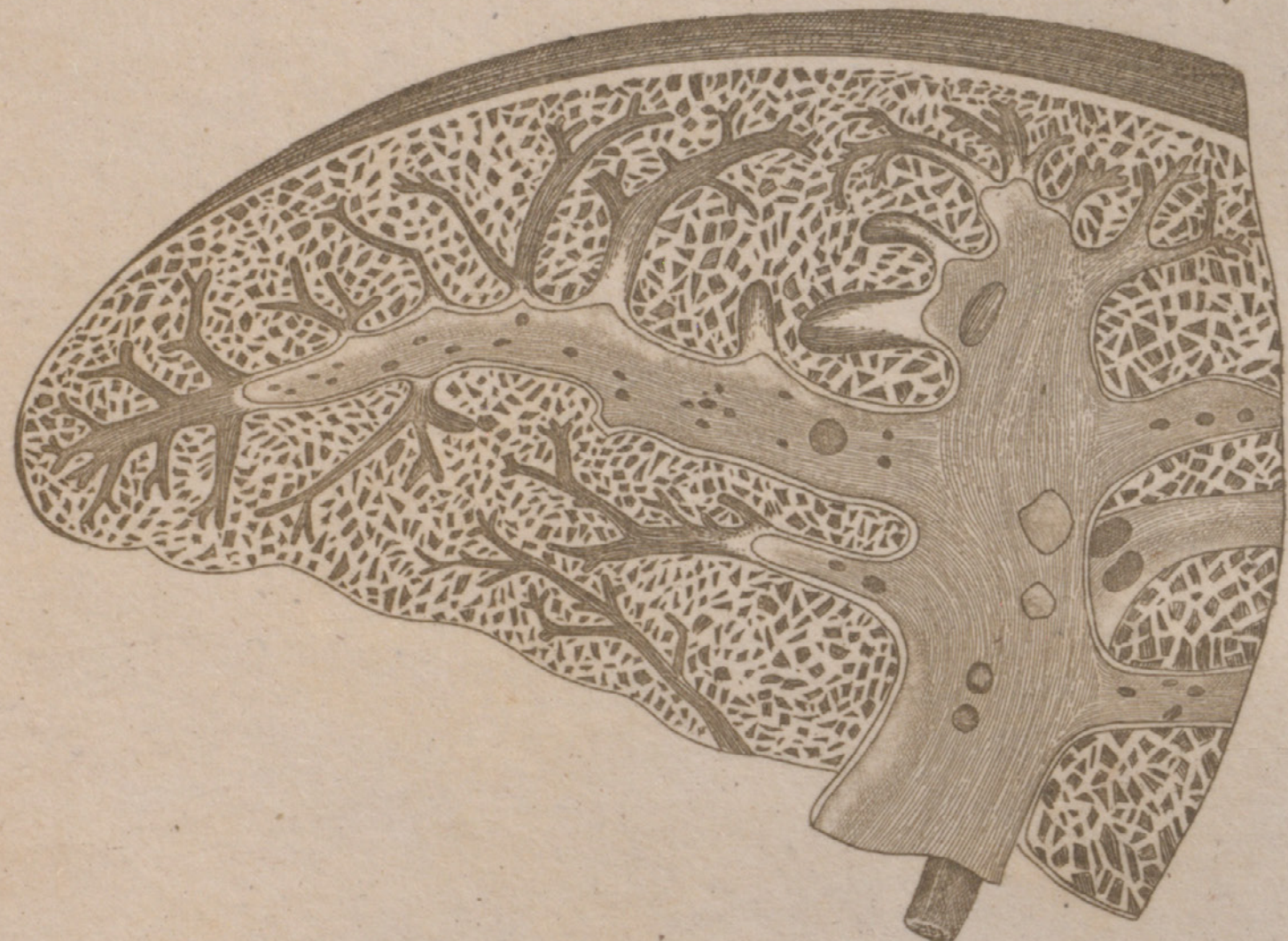


一ハ門脈二ハ小葉間枝
三ハ室静脈枝四ハ胆管
五ハ肝動脈



膵及其関係之圖

橫斷脾臟露出纖材脾靜脈及其分枝之圖



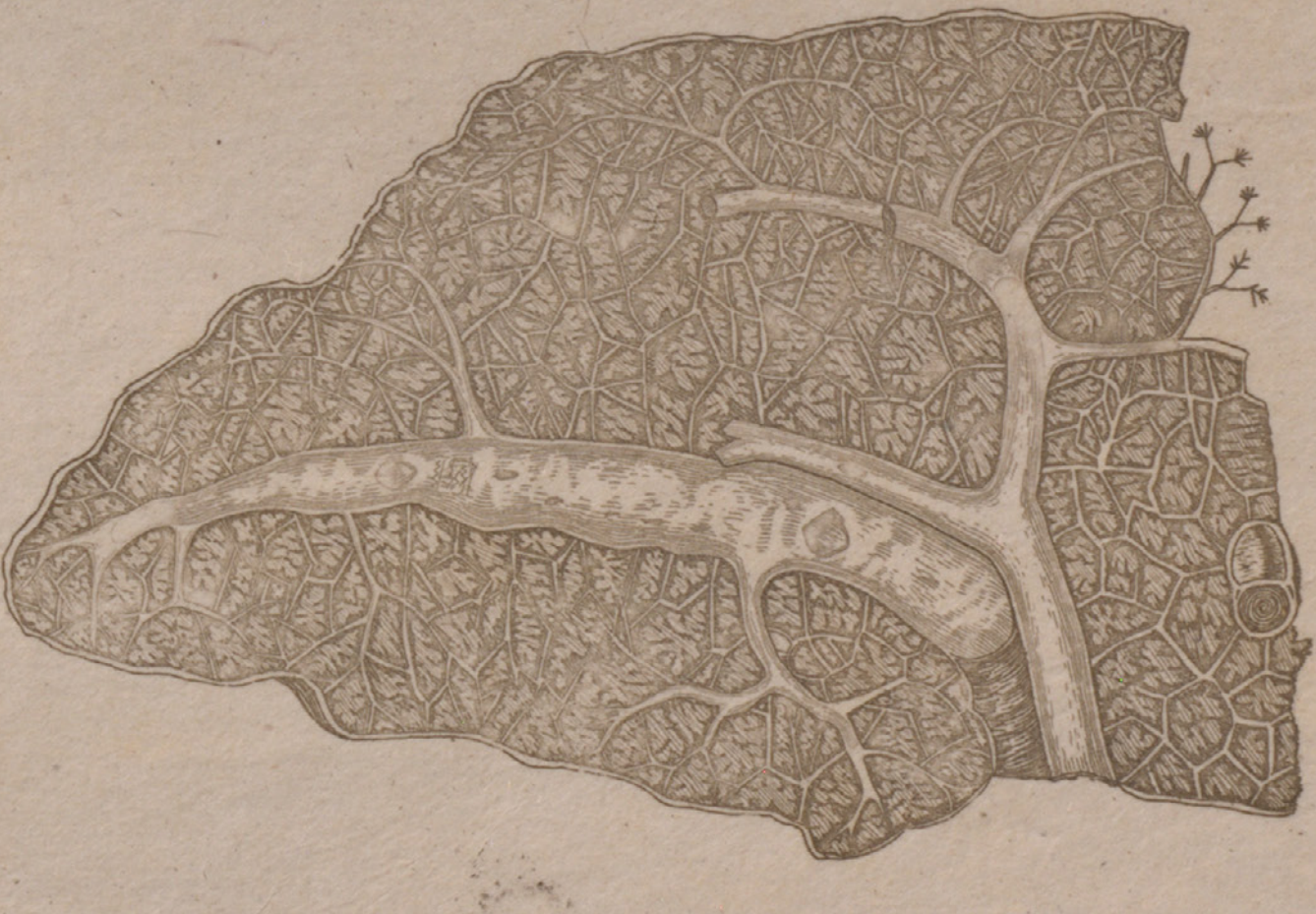
示脾球之關係於動脈及其分枝之圖



示一個球之関係扵血管之圖

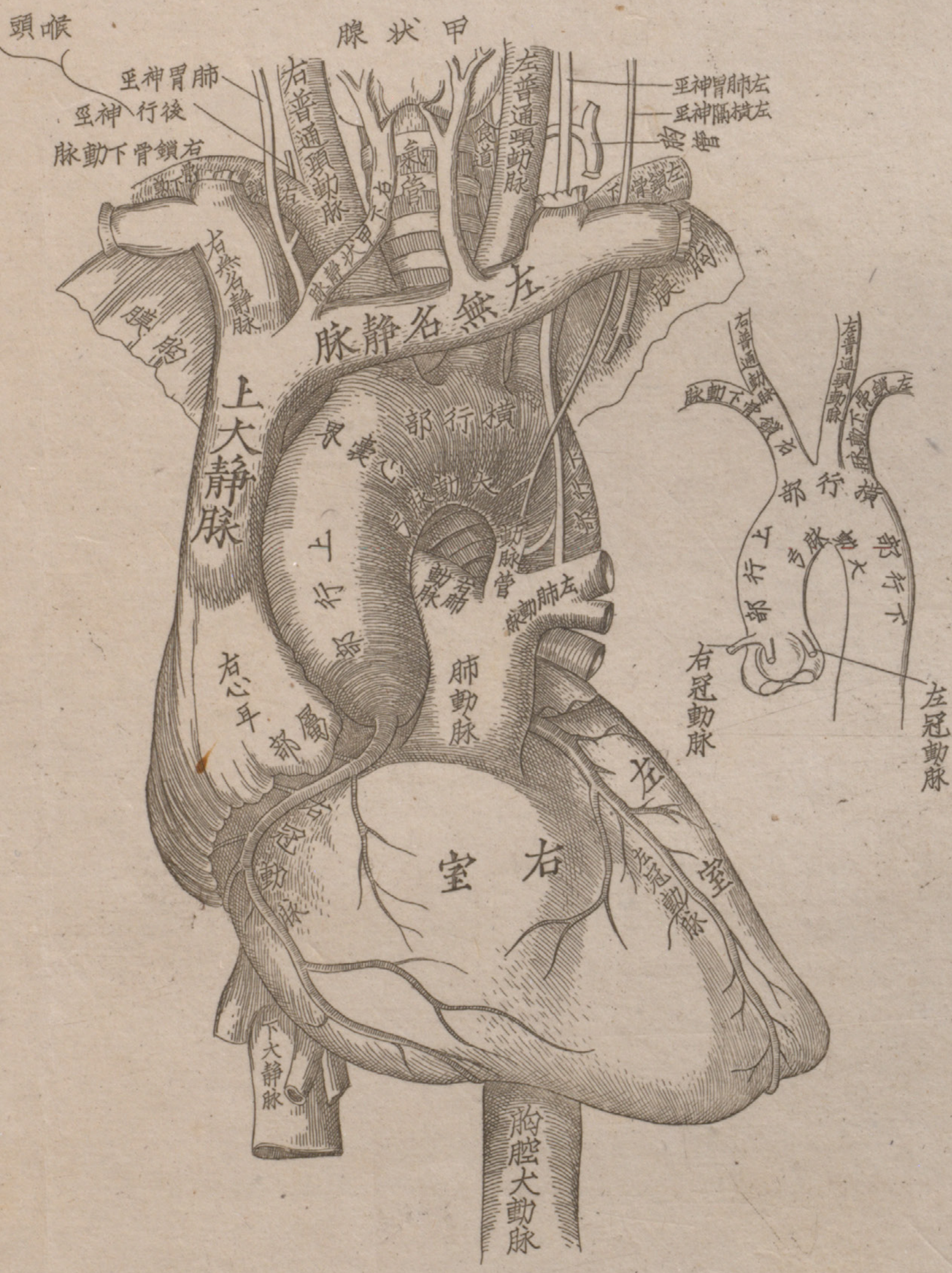


横斷人体之脾臓示其動脈及枝别之圖



水口鐫

大動脈弓及分支之圖

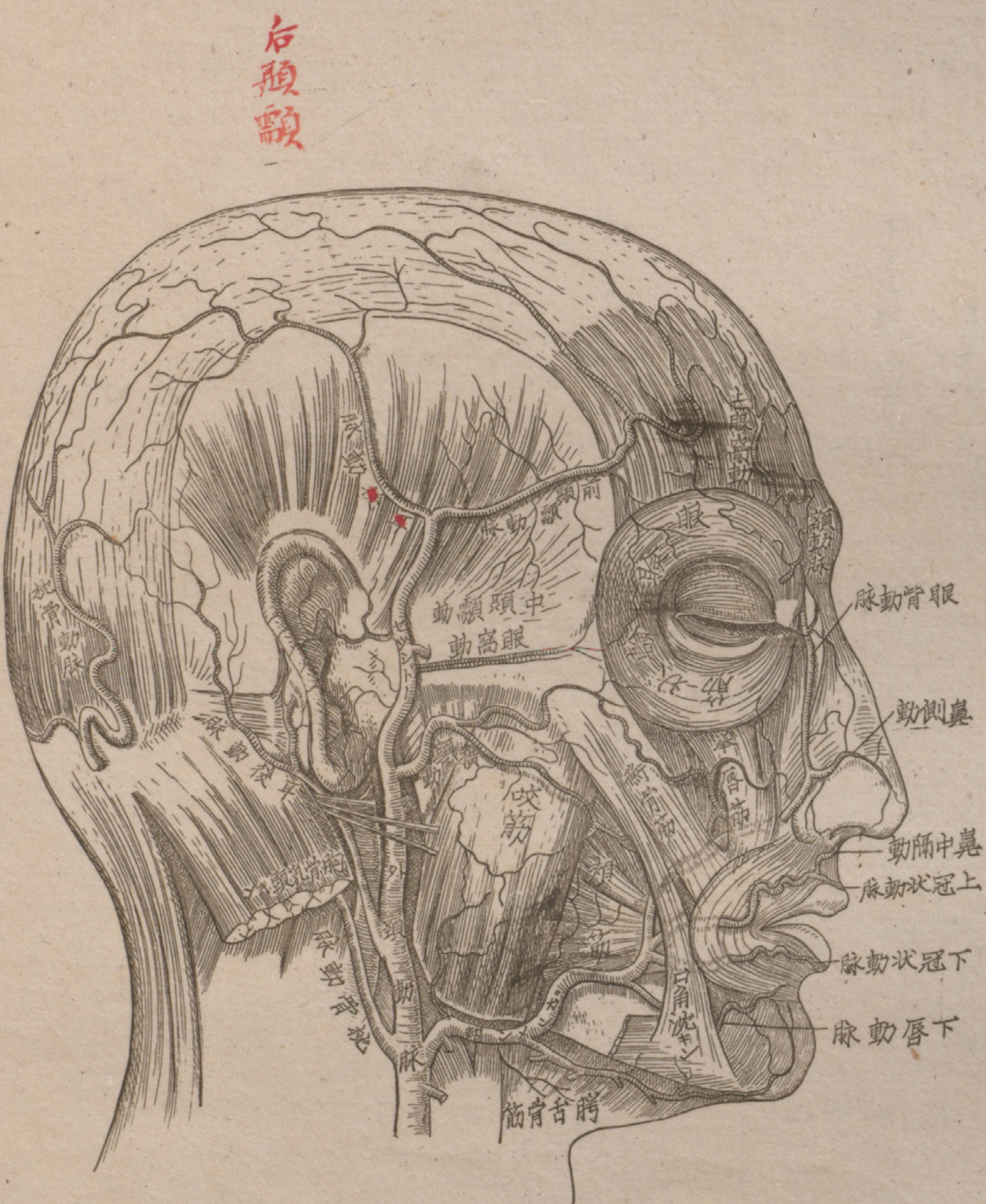

喉頭
甲狀腺
肺胃神經
後行神經
右鎖骨下動脈
右普通頸動脈
氣管
左普通頸動脈
食道
左肺胃神經
左横隔神經
右無名靜脈
左無名靜脈
上大靜脈
横行部
上行部
右心耳
肺動脈
左肺動脈
動脈管
右室
左室
右冠動脈
左冠動脈
下大靜脈
胸腔大動脈
右普通頸動脈
右鎖骨下動脈
左普通頸動脈
横行部
上行部
下行部
右冠動脈
左冠動脈

右頸側動脉之圖

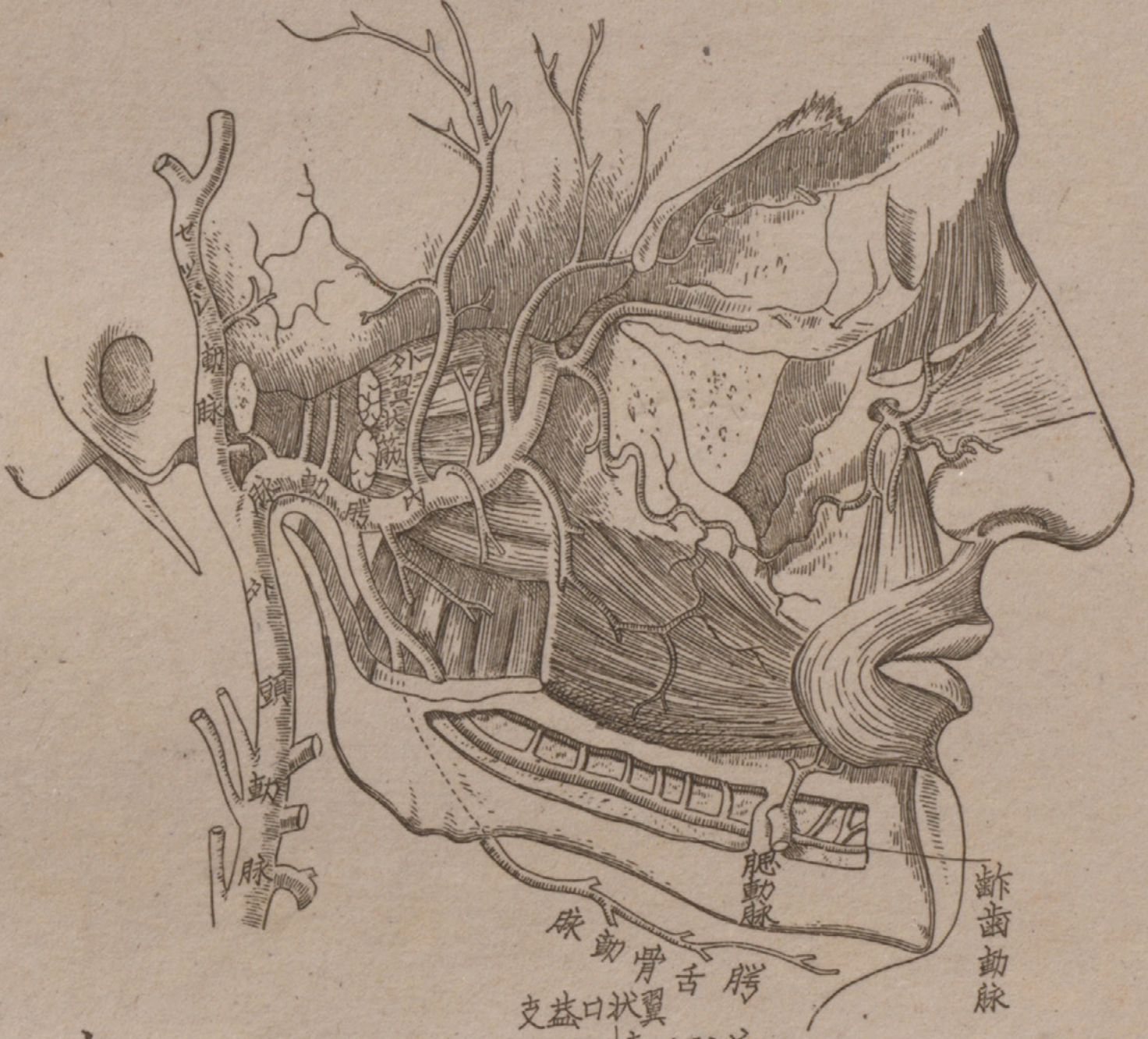
外頸動脉分支之式



內腭及頭蓋動脉之圖



内腭動脉及支別之圖



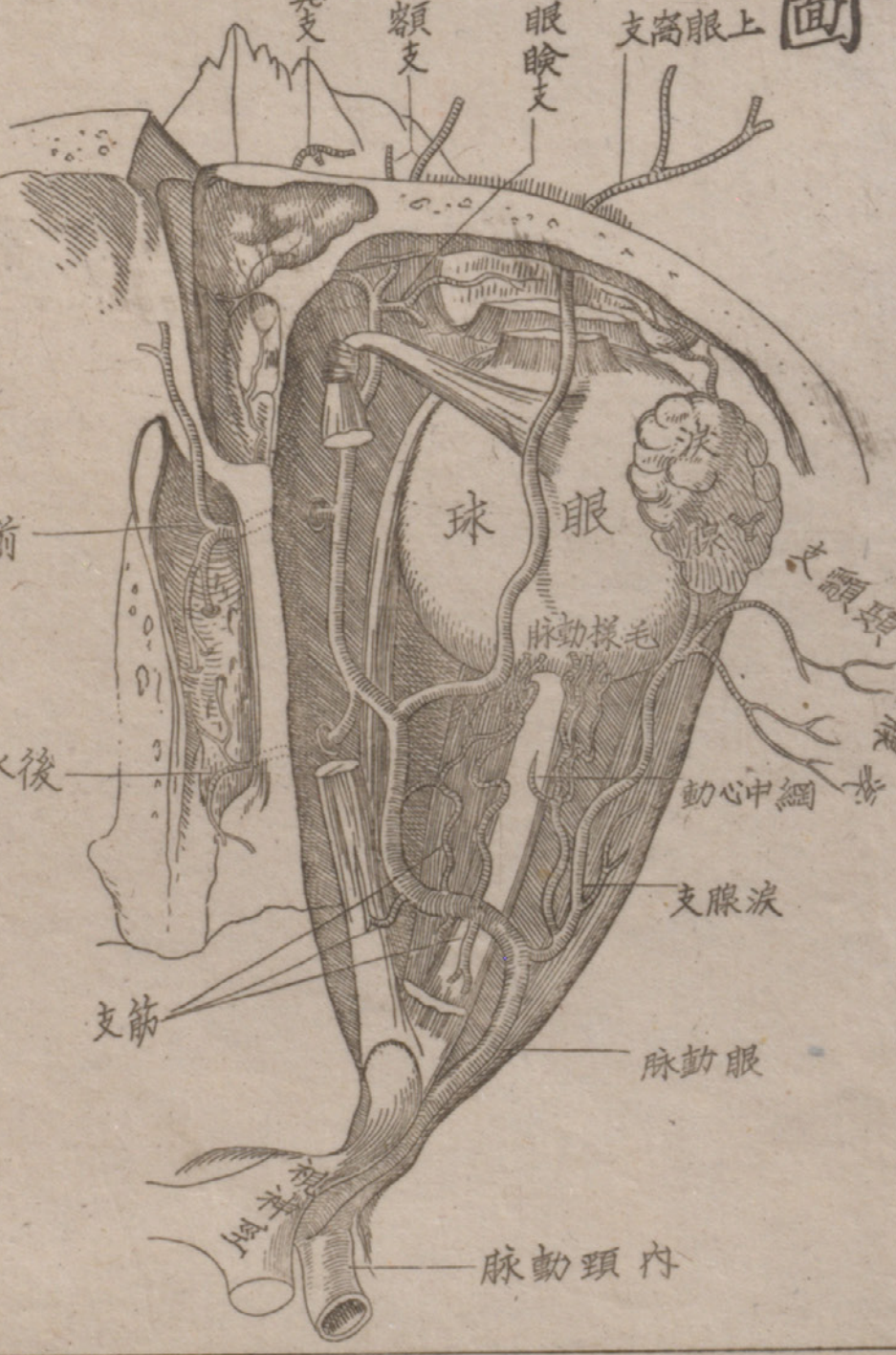
支別之式



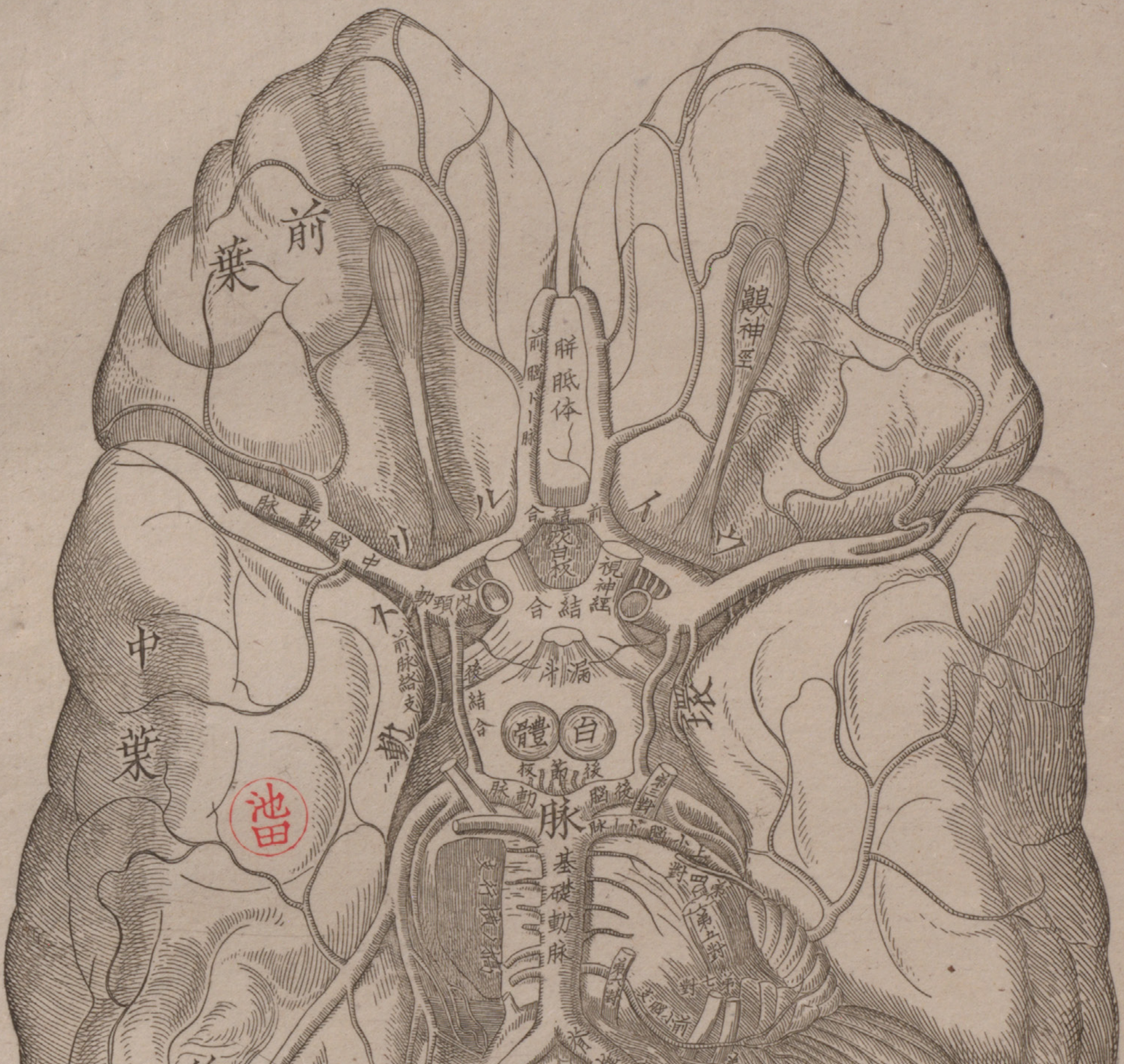
內頸及脊椎動脈之圖



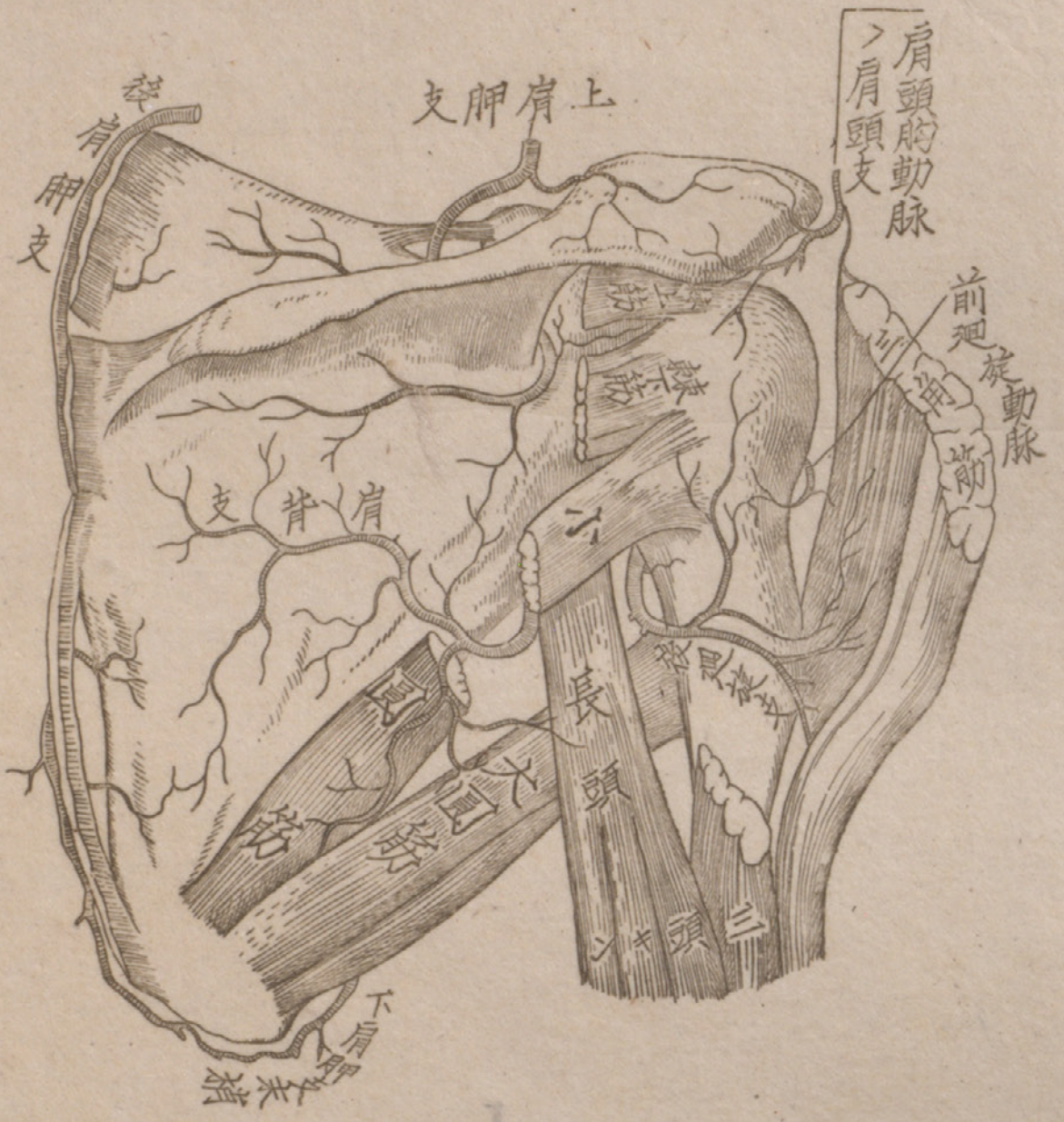
眼動脈及支別之圖



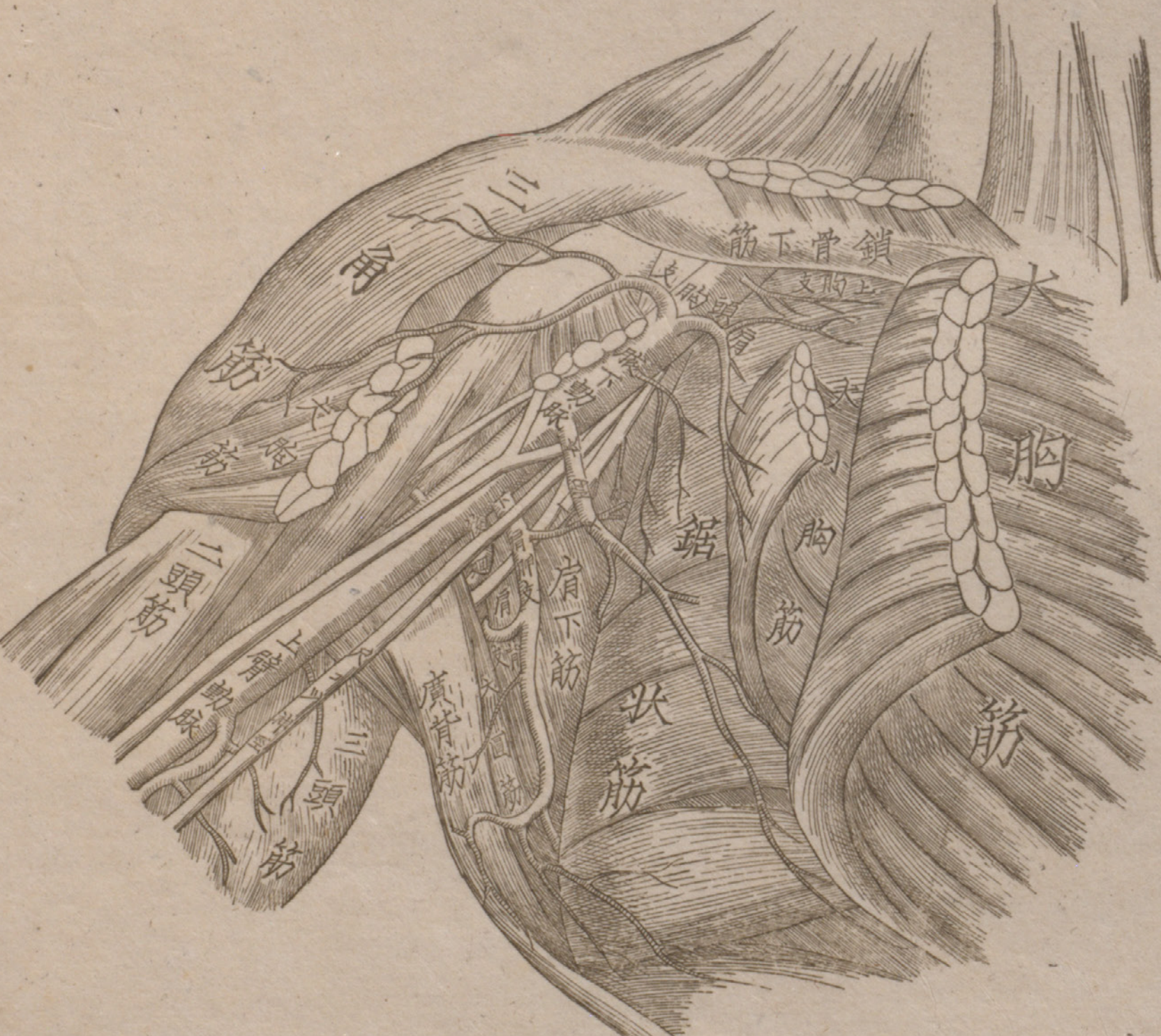
腦底動脉之圖



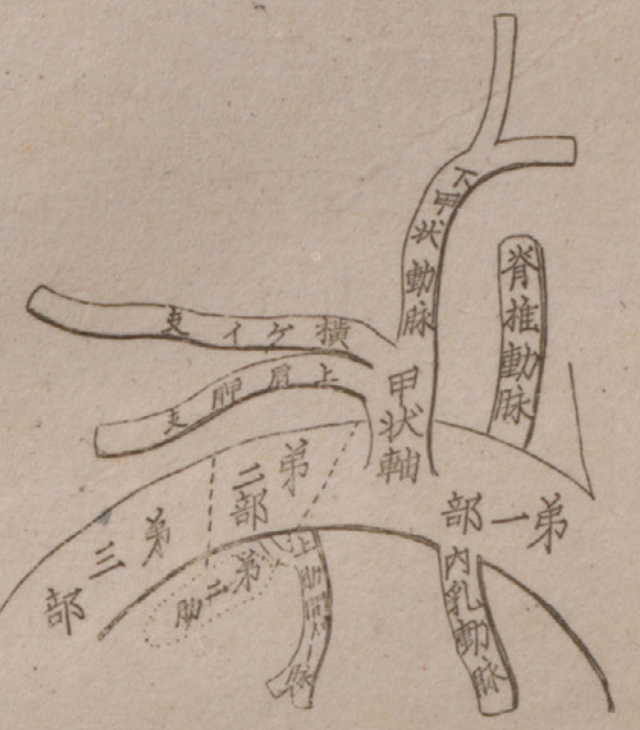
肩胛及廻旋動脉之圖



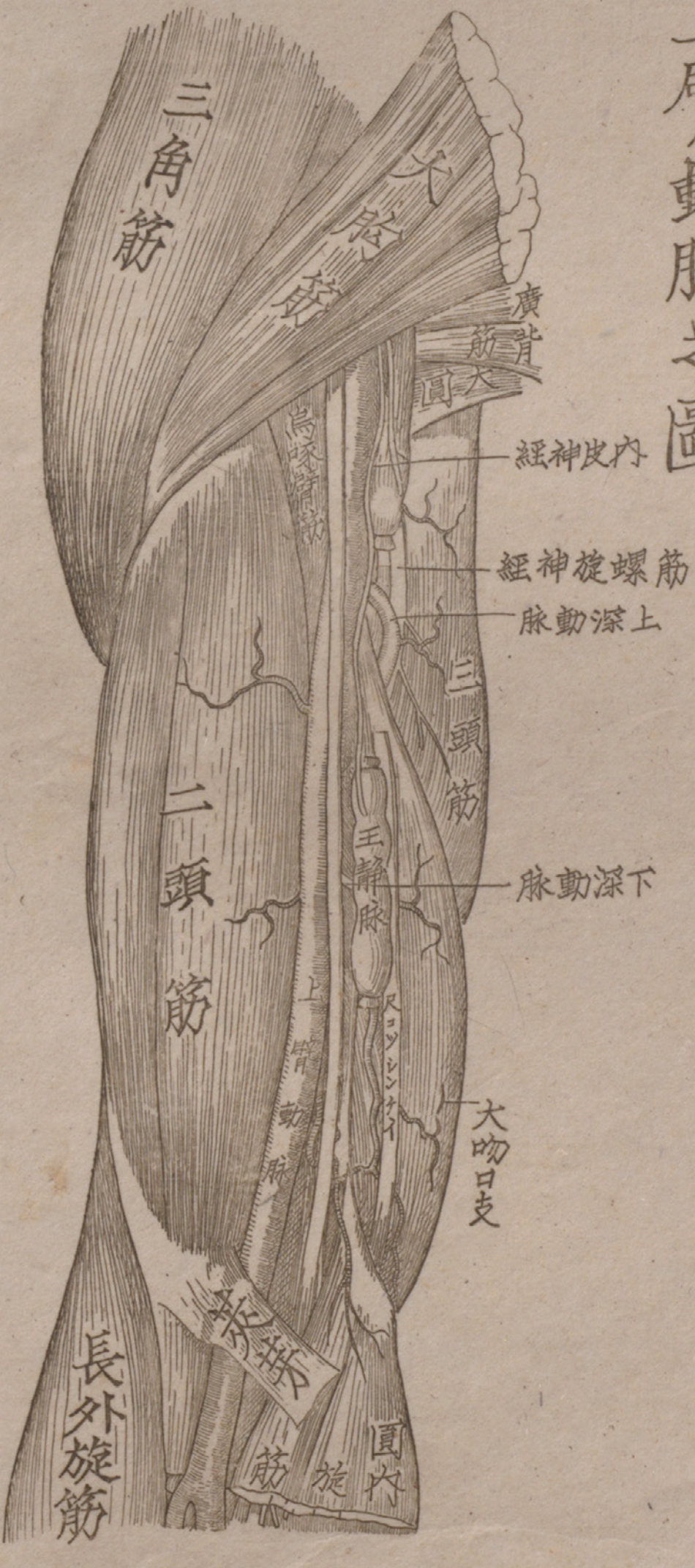
腋下動及支別之圖



右鎖骨下動脈分岐之式



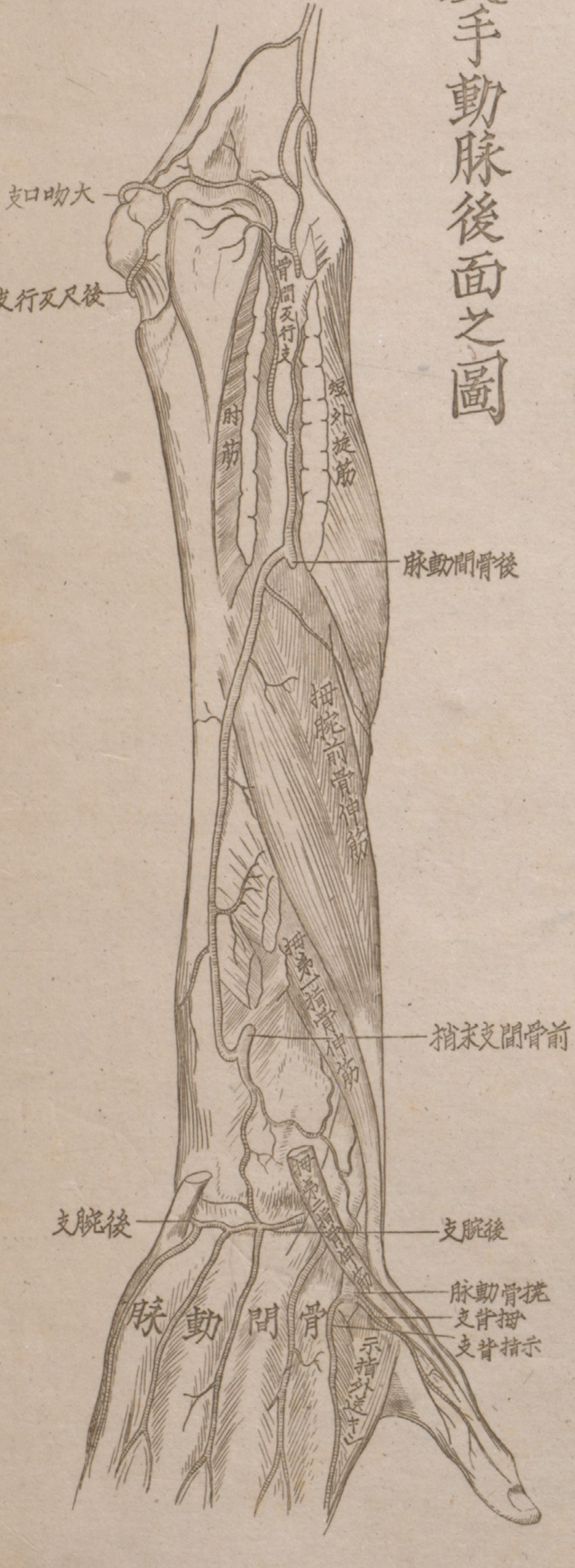
上臂動脈之圖



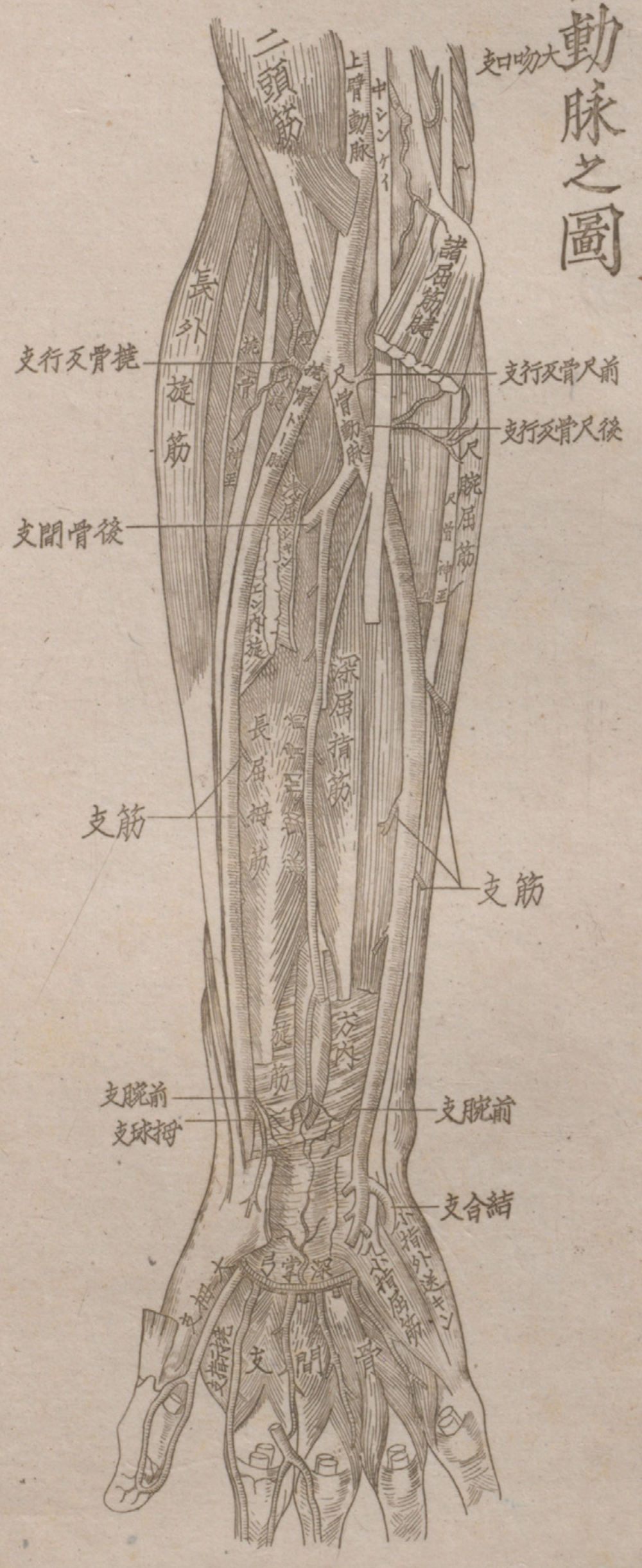
尺骨及撓骨動脈之圖



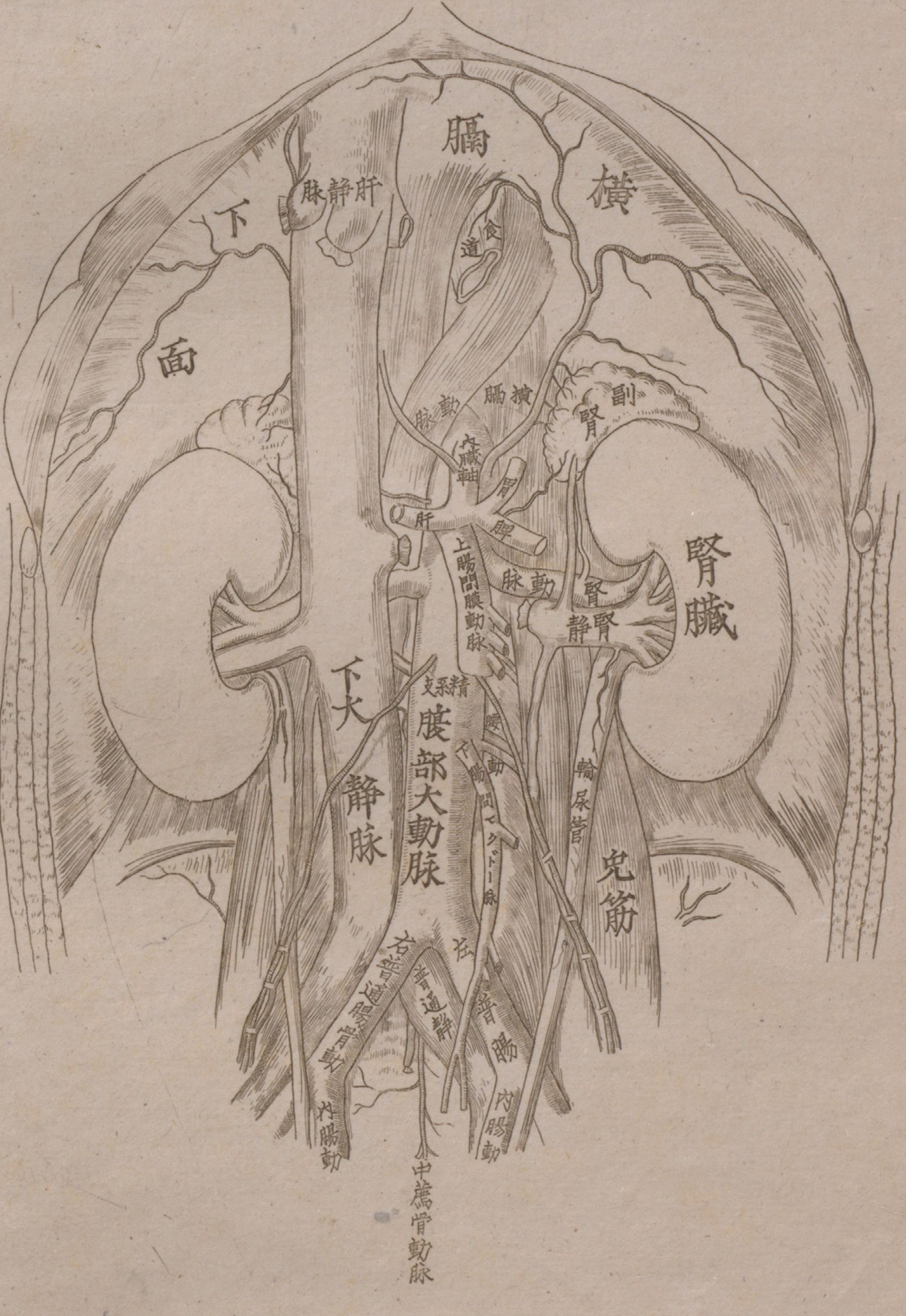
下臂及手動脈後面之圖



尺骨及橈骨動脈之圖



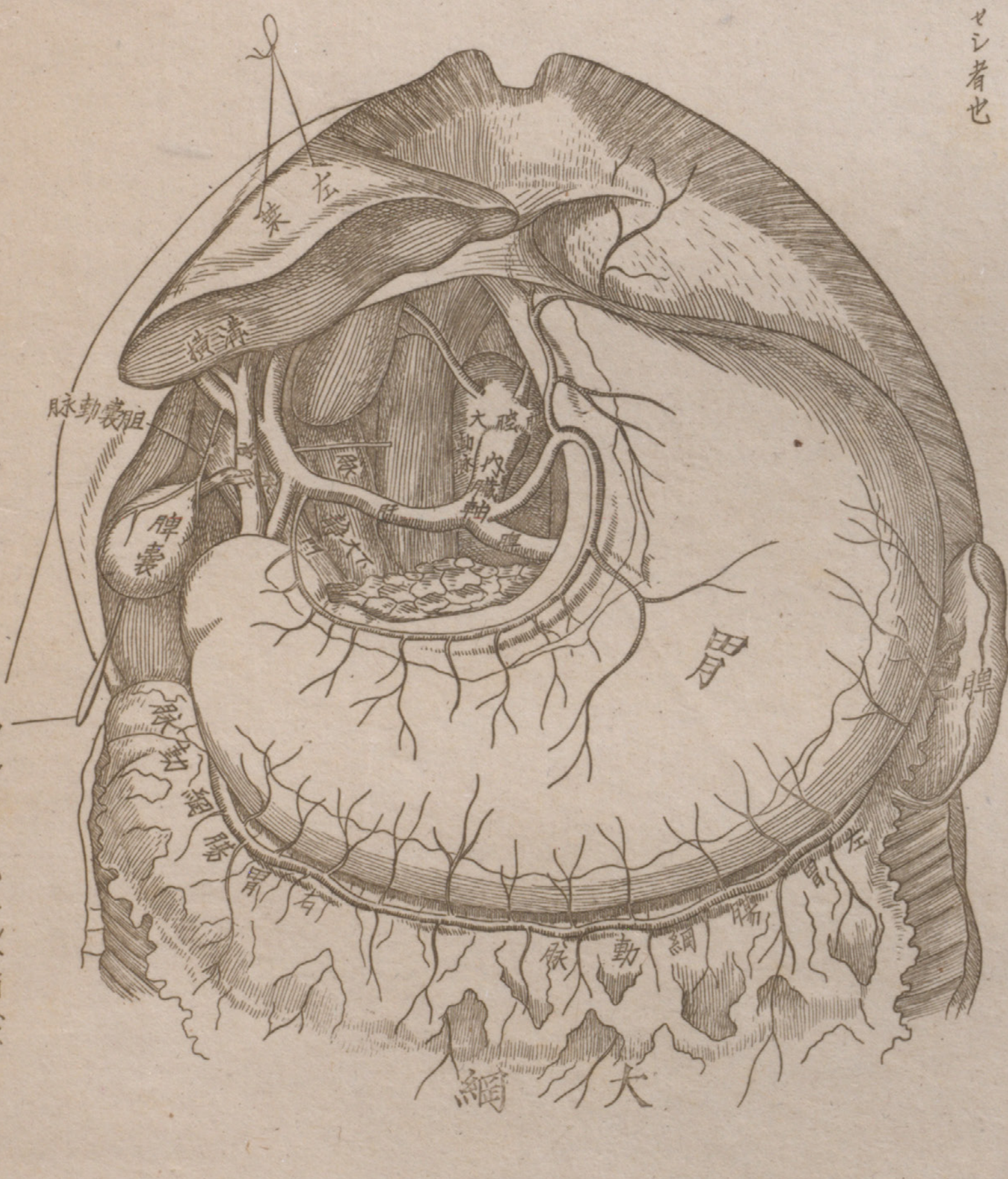
腰部大動脈及支別之圖



膈
横
下
面
肝静脈
食道
横膈動脈
副腎
腎臓
腎動脈
腎静脈
胃
脾
肝
上腸間膜動脈
下大静脈
精系支
腰部大動脈
輸尿管
中薦骨動脈

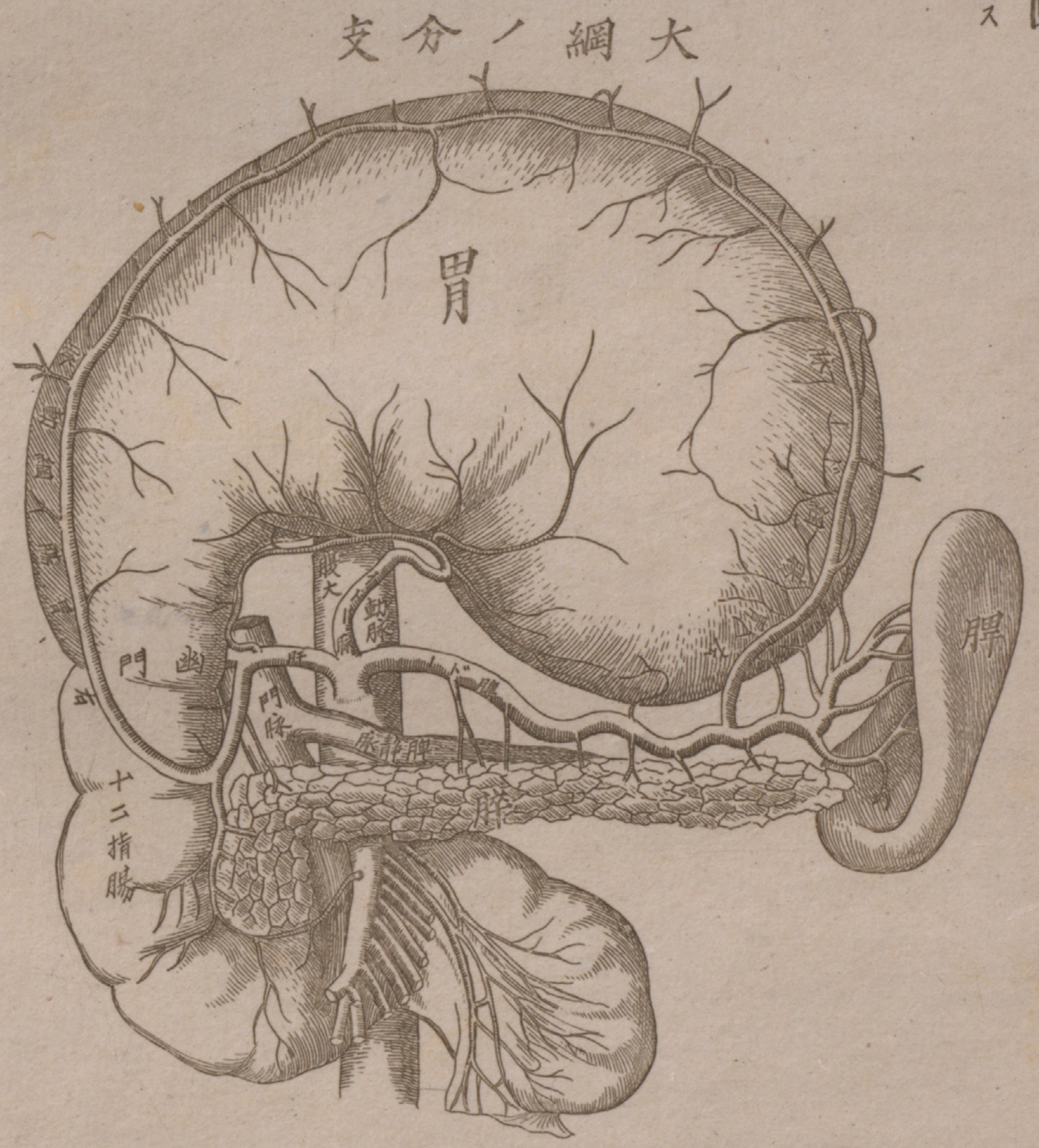
内臓軸及支別之圖

肝臓ヲ挙上シ小網ヲ截除セシ者也

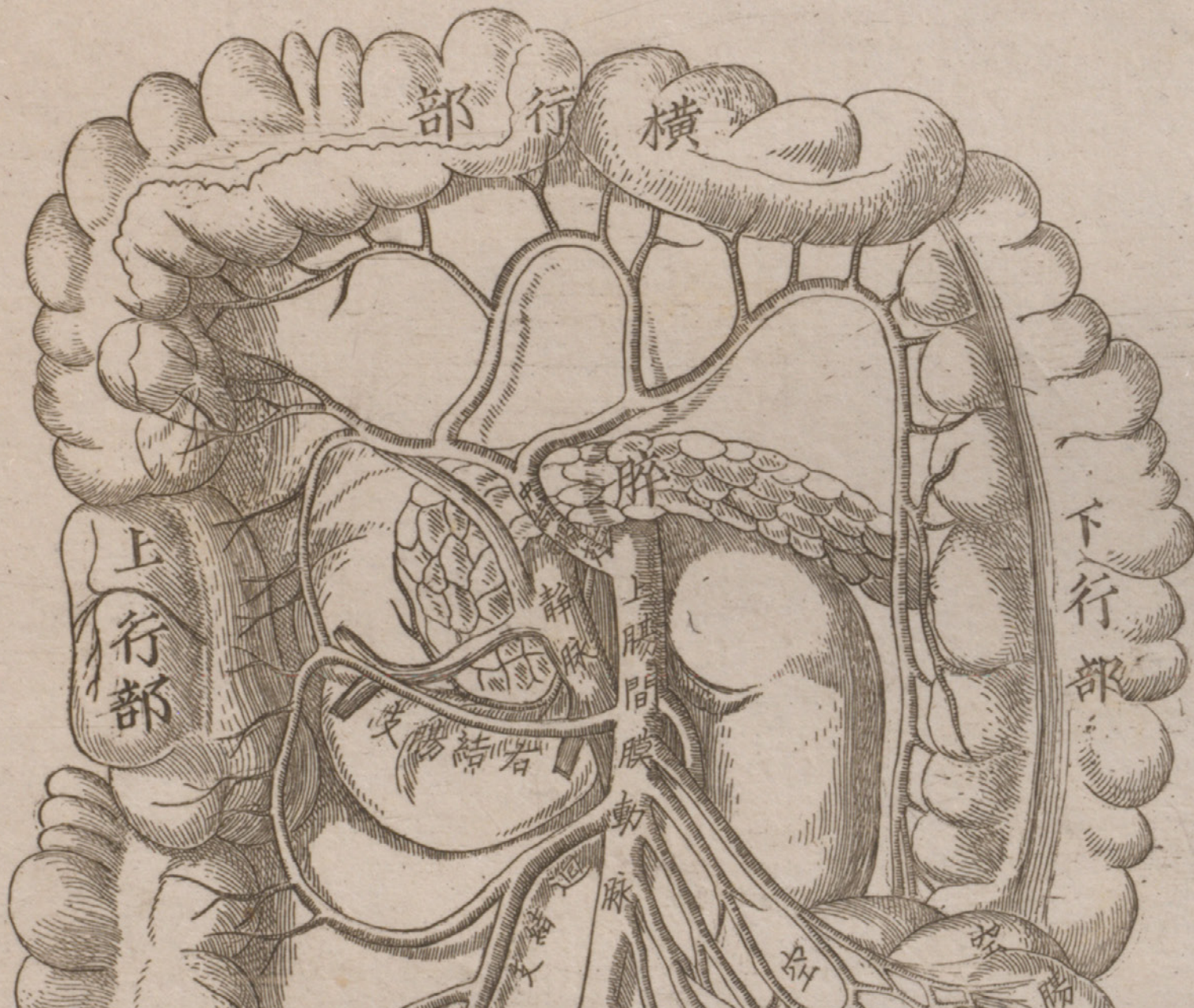


内臓軸及支別之圖

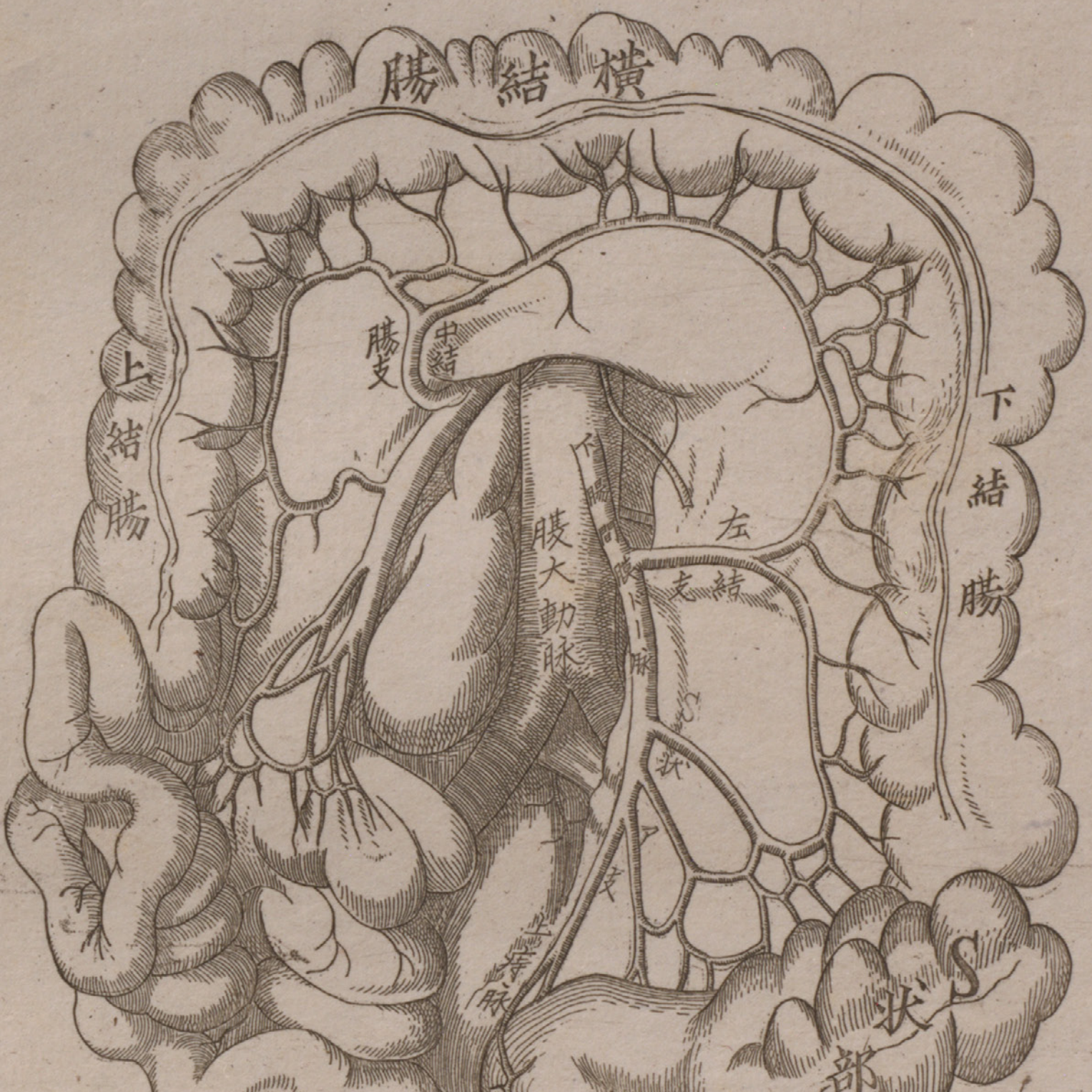
胃ヲ挙上シ横結腸綱ヲ截除ス



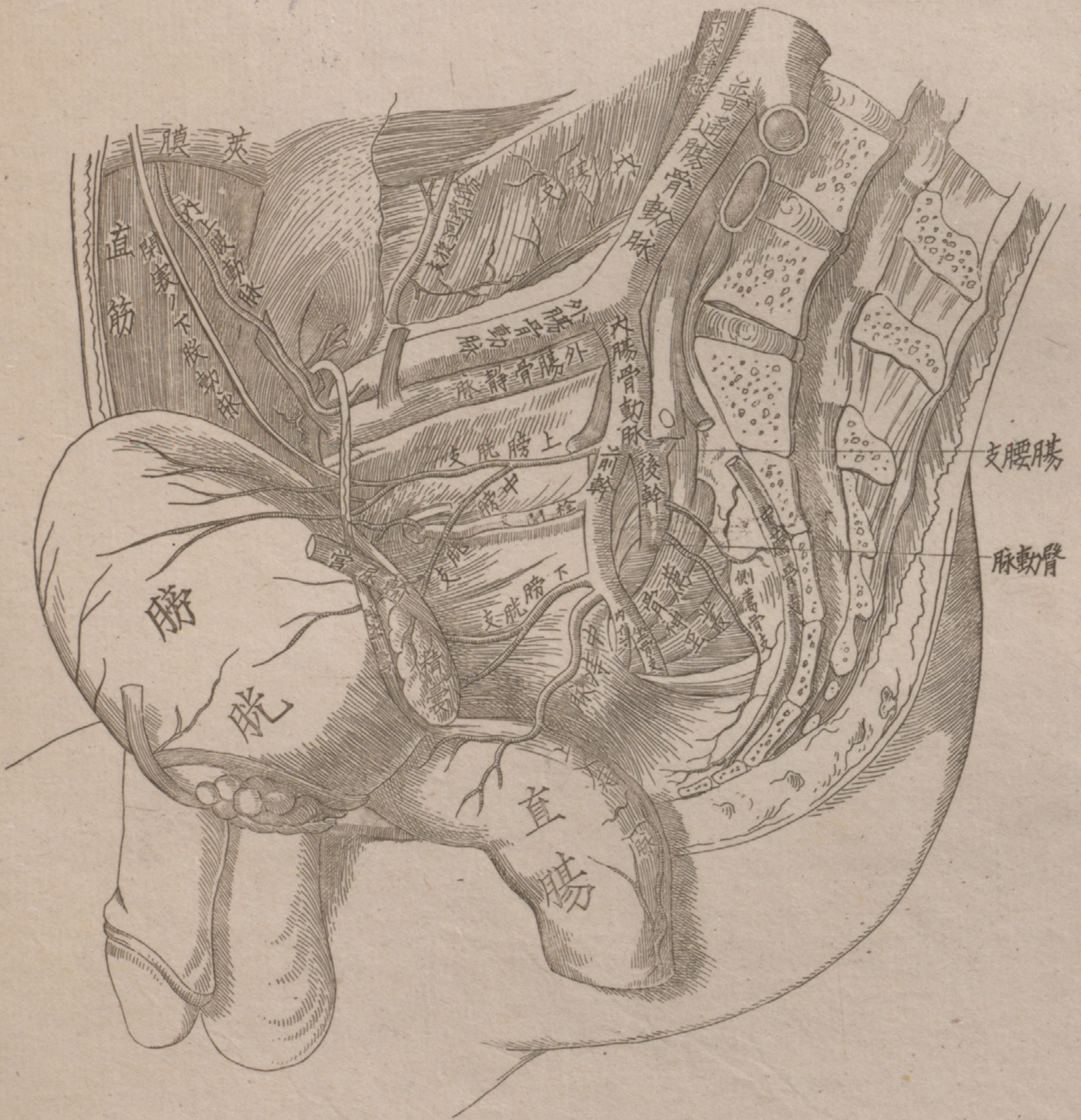
上腸間膜動脈及分支之圖



下腸間膜動脈及分支之圖



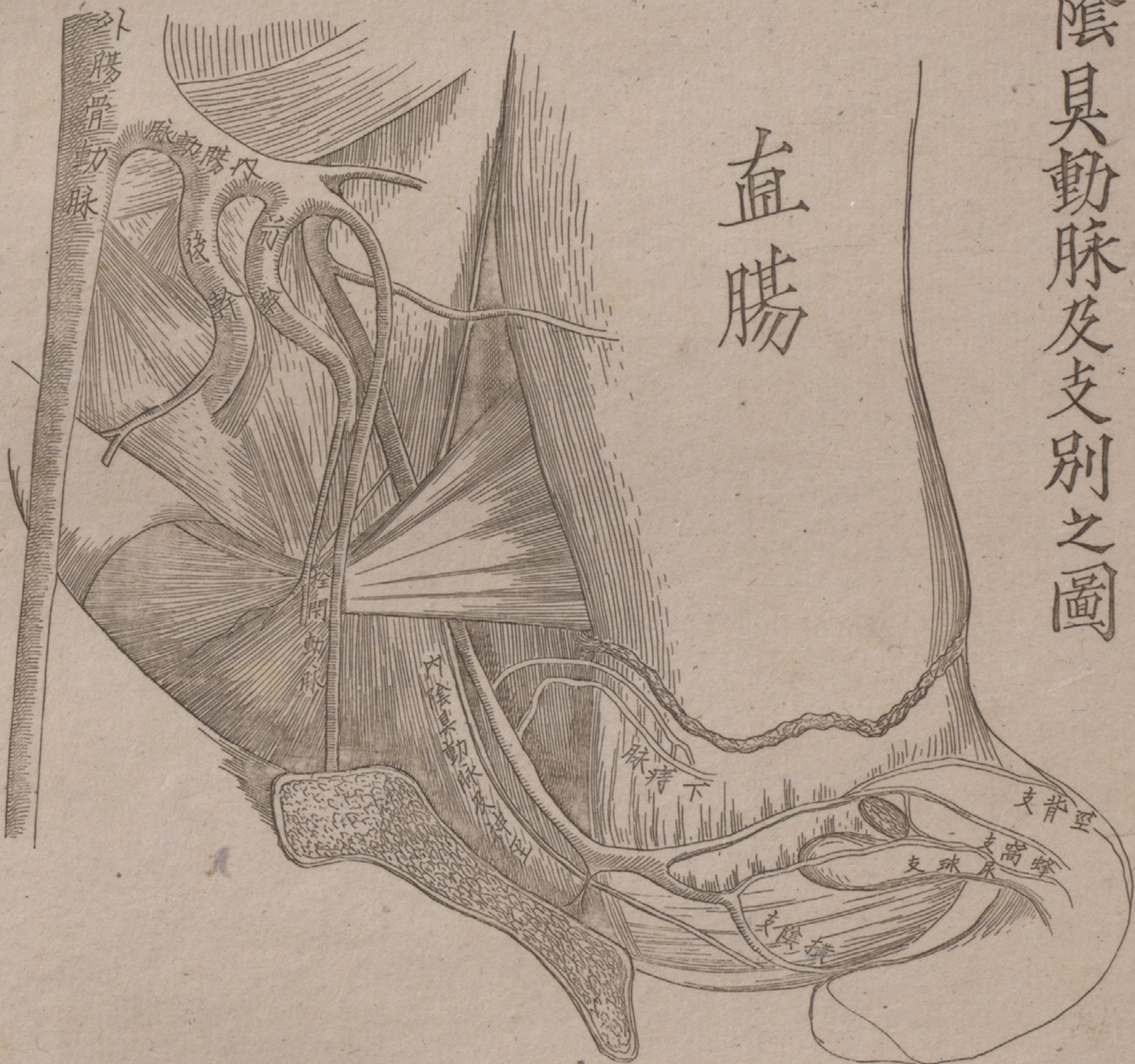
骨盤內動脈之圖



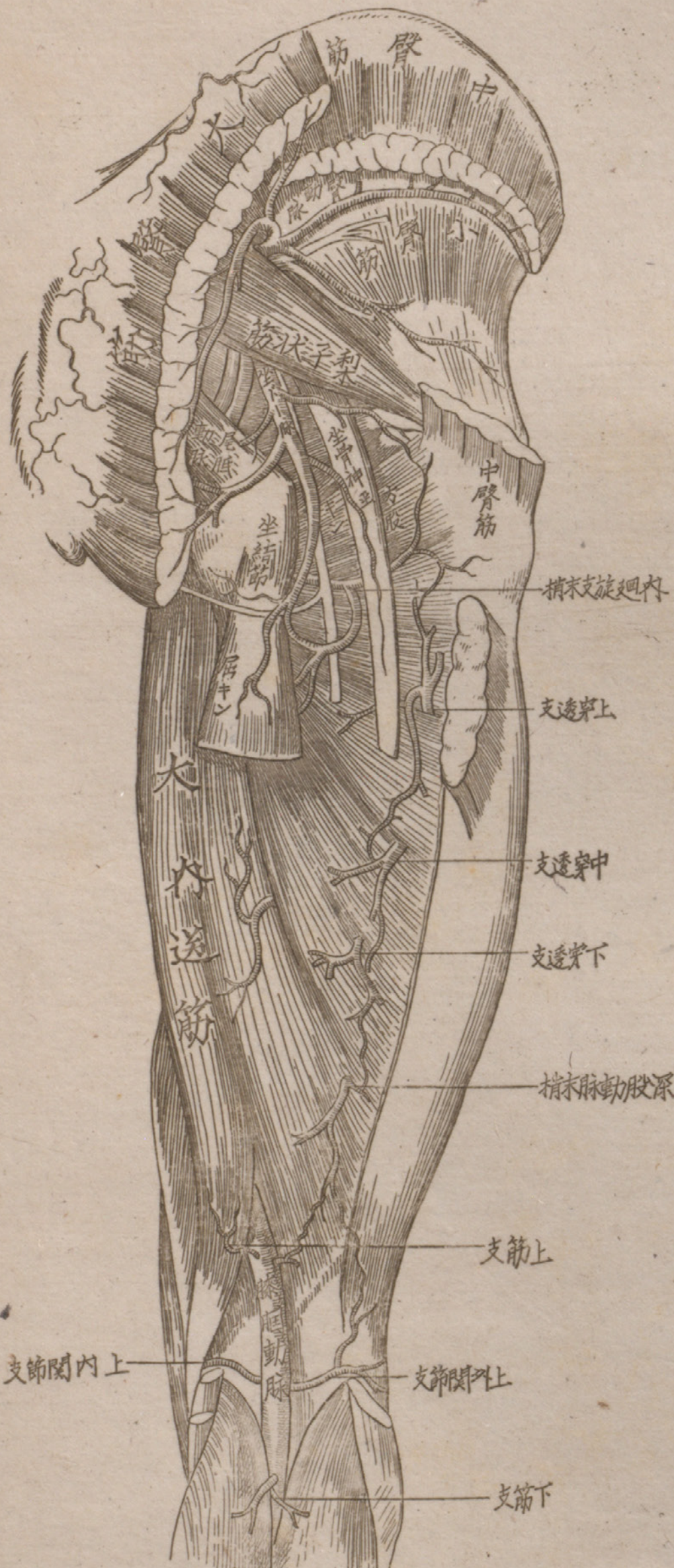
栓閉動脉之起根及經過變位之圖



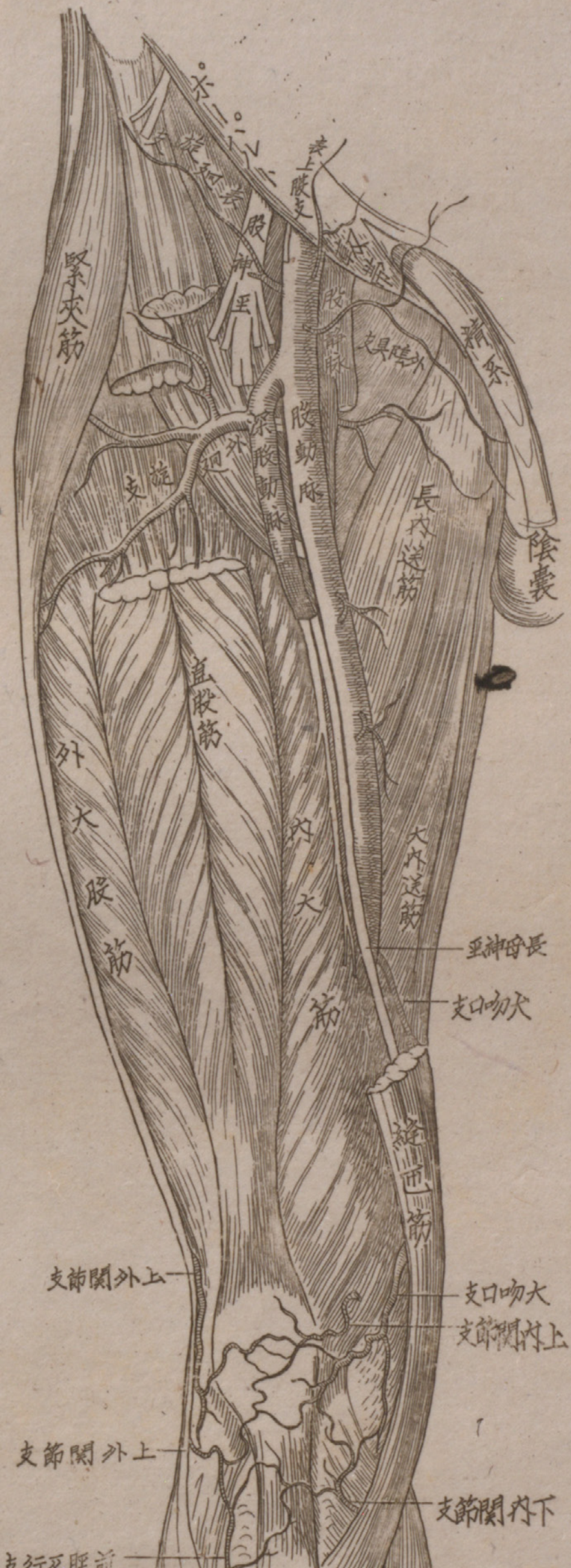
内陰貝動脉及支別之圖



臀部及股背動脈之圖



股動脈之圖


緊夾筋
股動脈
深股動脈
長內送筋
陰囊
直股筋
外大股筋
內大股筋
大內送筋
長母神巠
大吻口支
縫匠筋
上外關節支
大吻口支
上內關節支
上外關節支
下內關節支
前脛反行支

前小腿骨及足背動脈之圖



深在足蹠動脈之圖



浅在足蹠動脉之圖



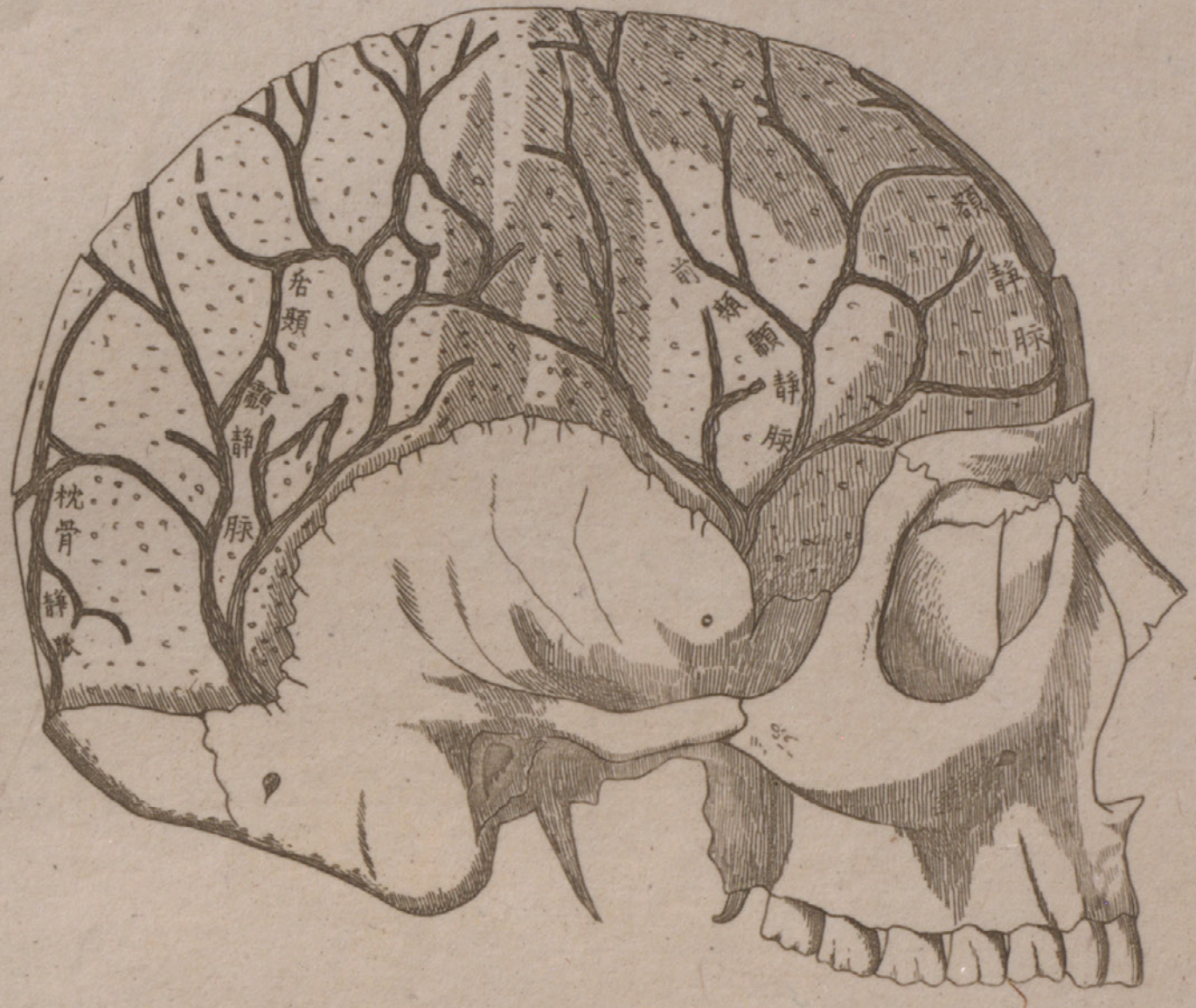
膝膕後腿骨及腓骨動脉之圖



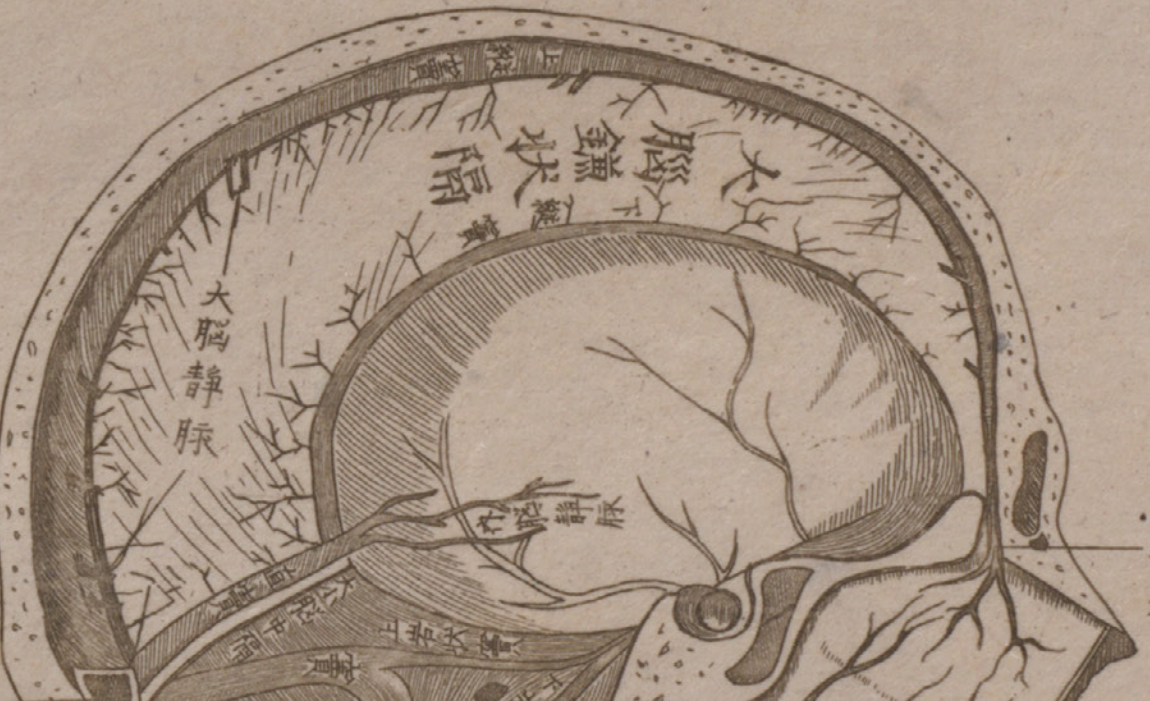
頭頸靜脈之圖



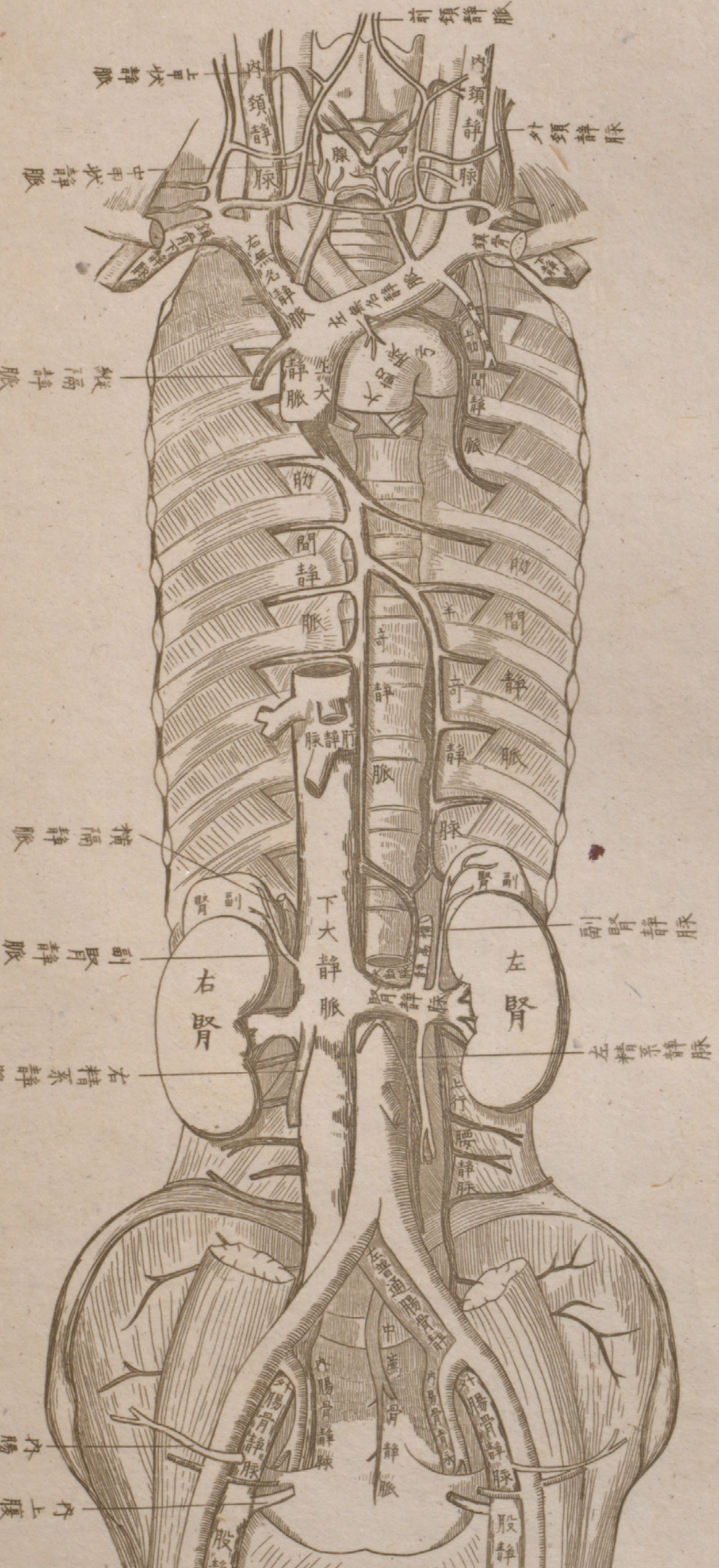
版障靜脈之圖



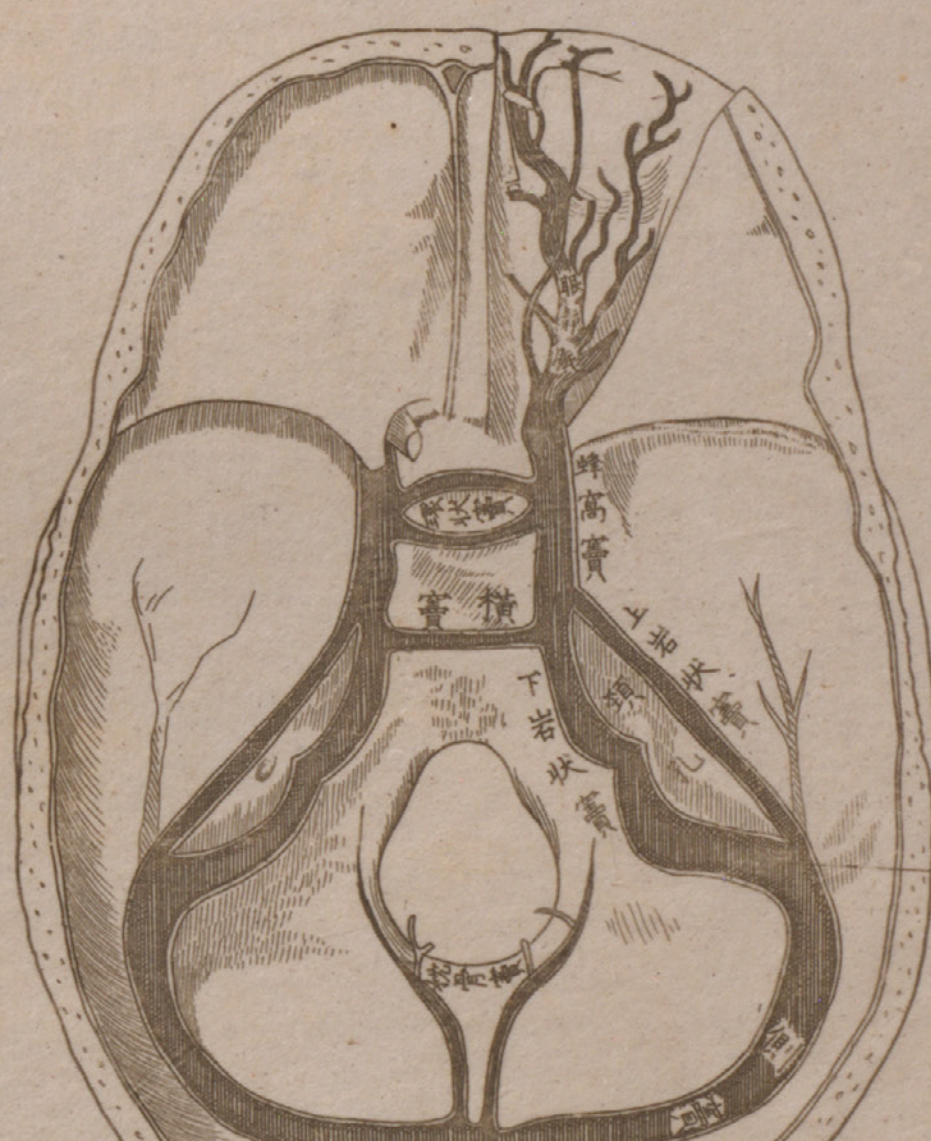
縱斷頭顱顯厚腦膜竇之圖



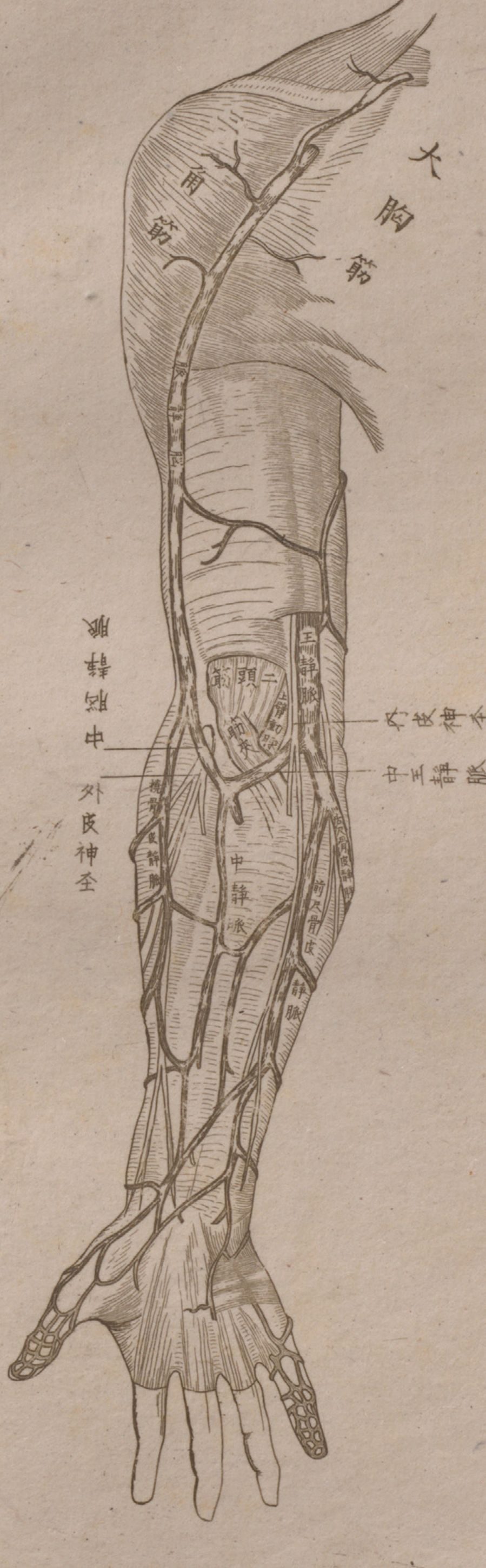
大靜脈奇靜脈及其枝别之圖



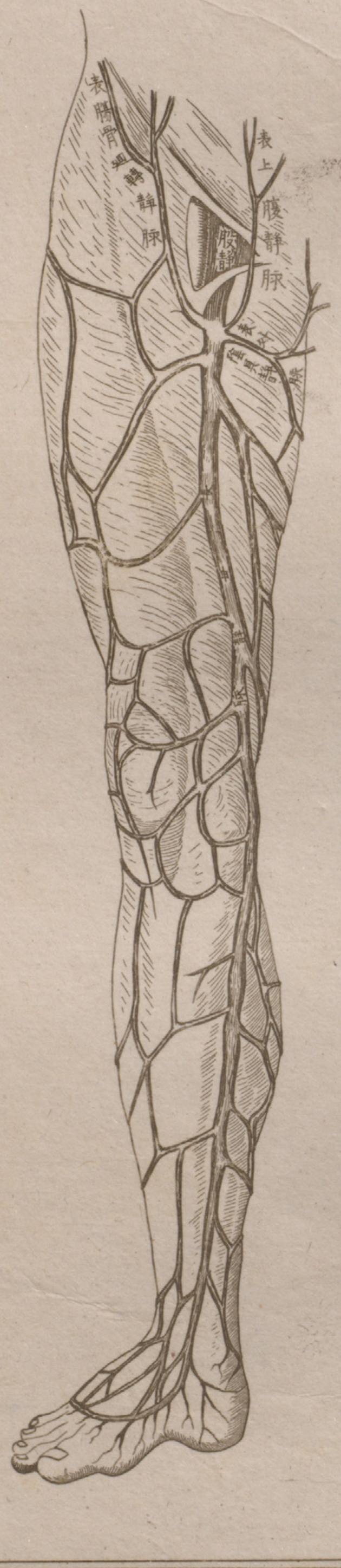
頭底諸竇之圖



上肢淺在靜脈之圖



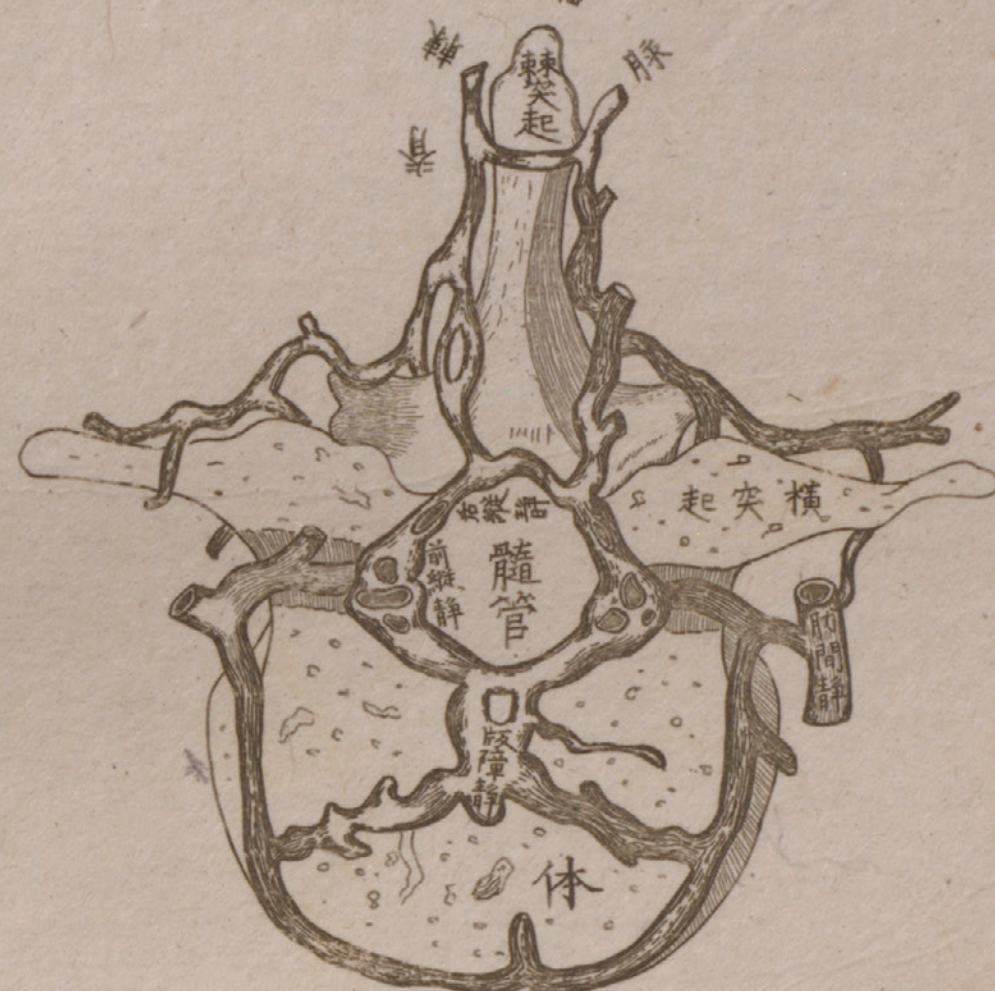
長母靜脈及其枝別之圖



短母靜脈之圖



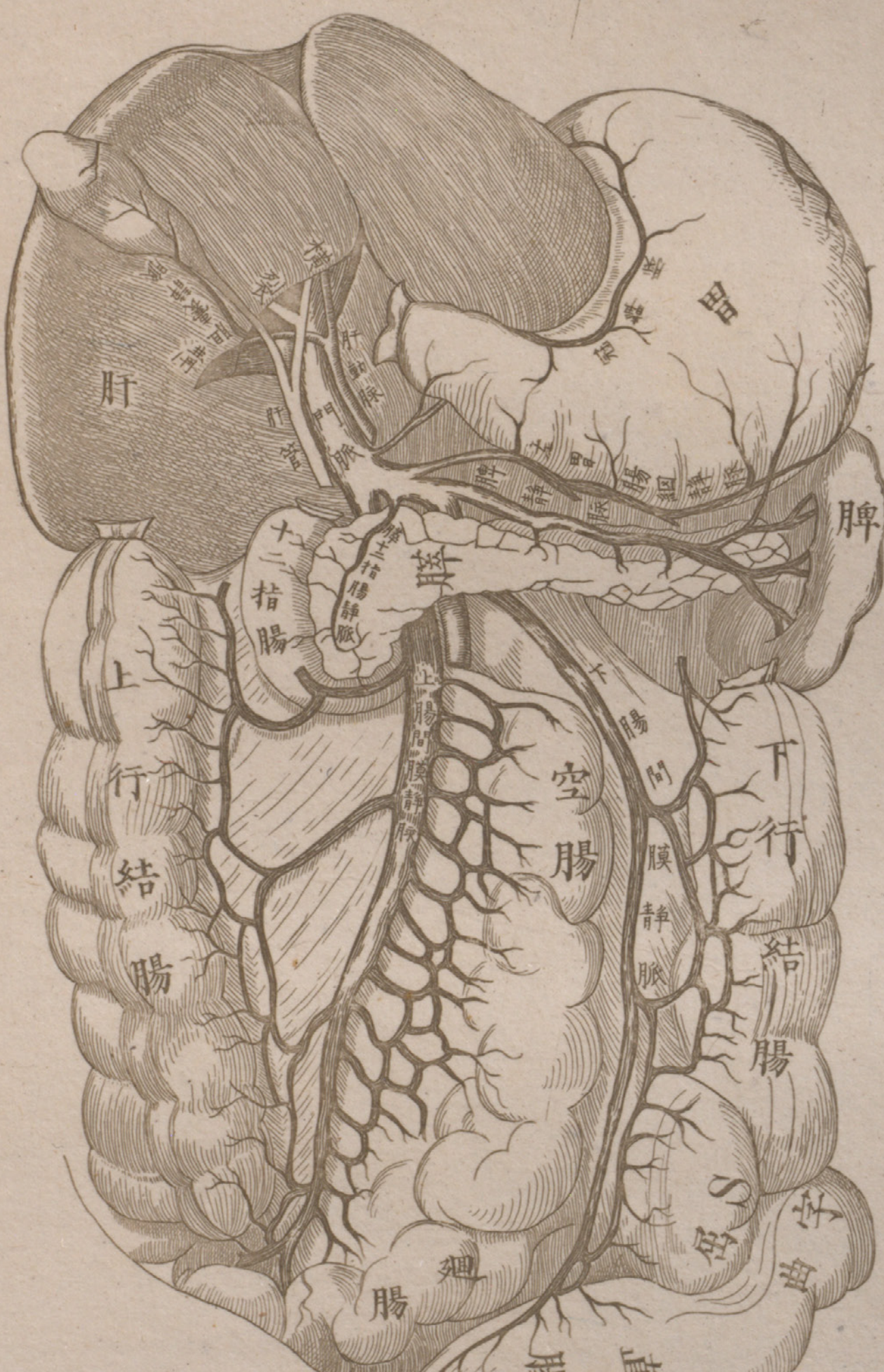
橫斷脊椎顯其靜脈之圖



縱斷脊椎顯其靜脈之圖



門脈及其枝別之圖


肝
胃
脾
膵
十二指腸
膵十二指腸静脈
横裂
肝動脈
門脈
肝管
上腸間膜静脈
下腸間膜静脈
空腸
廻腸
上行結腸
下行結腸
S字曲
直腸

胸管及右水脈管之圖



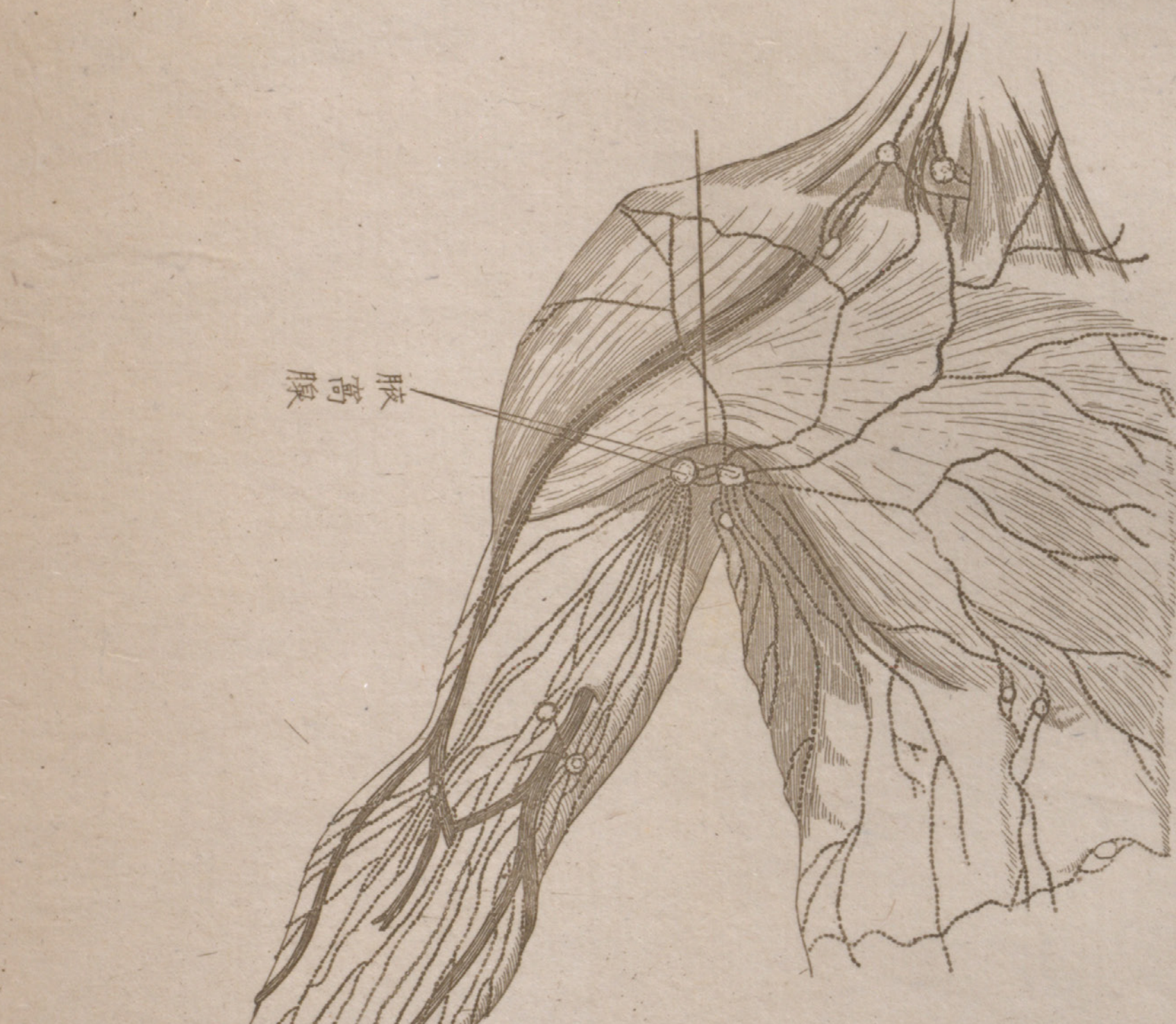
頭頸顏面之淺在水脈及諸腺之圖



頸胸之深在水脈及諸腺之圖



上肢之淺在水脈及諸腺之圖



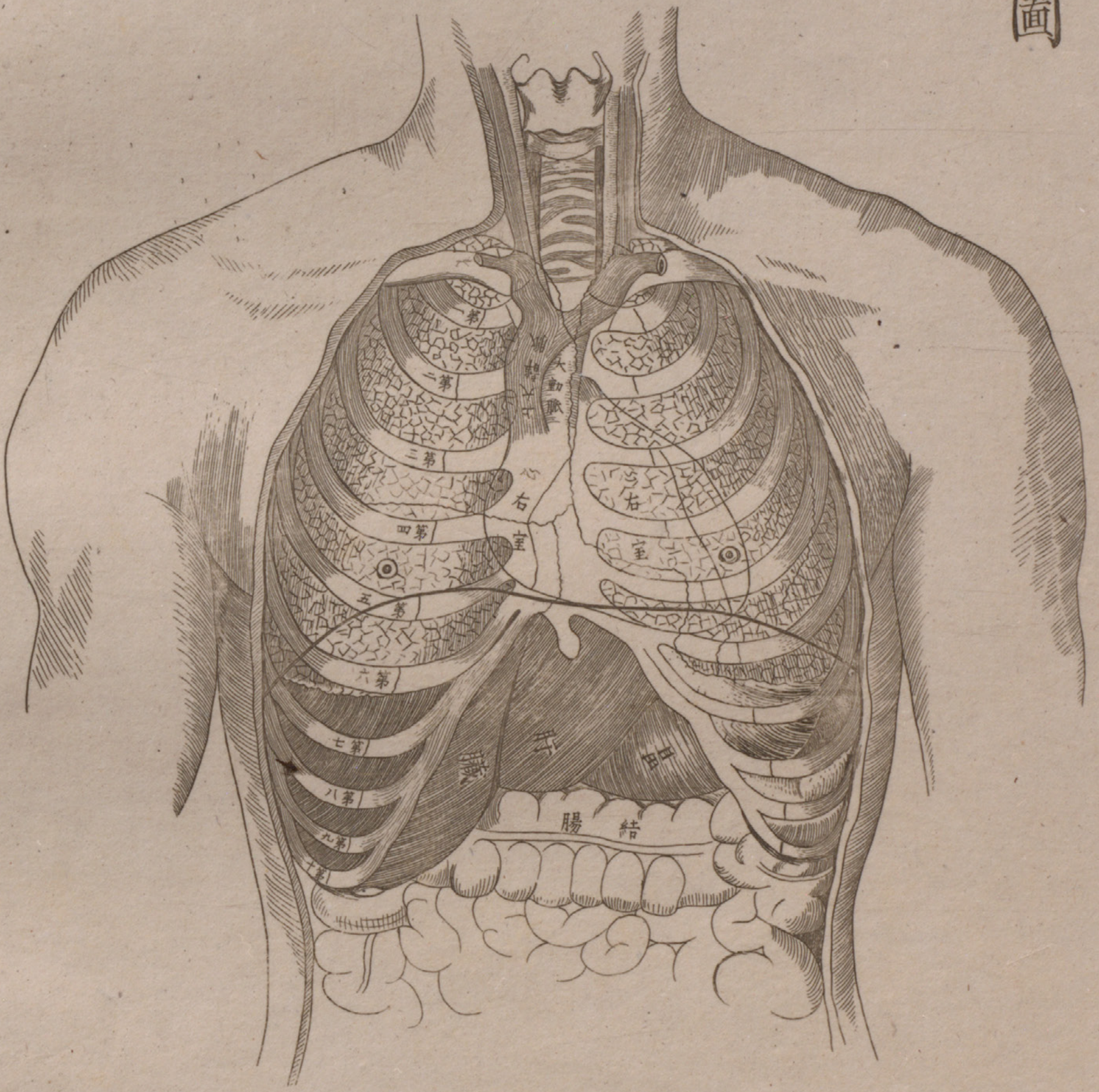
下肢之淺在水脈及諸腺之圖



腹部骨盤之深在水脈及諸腺之圖



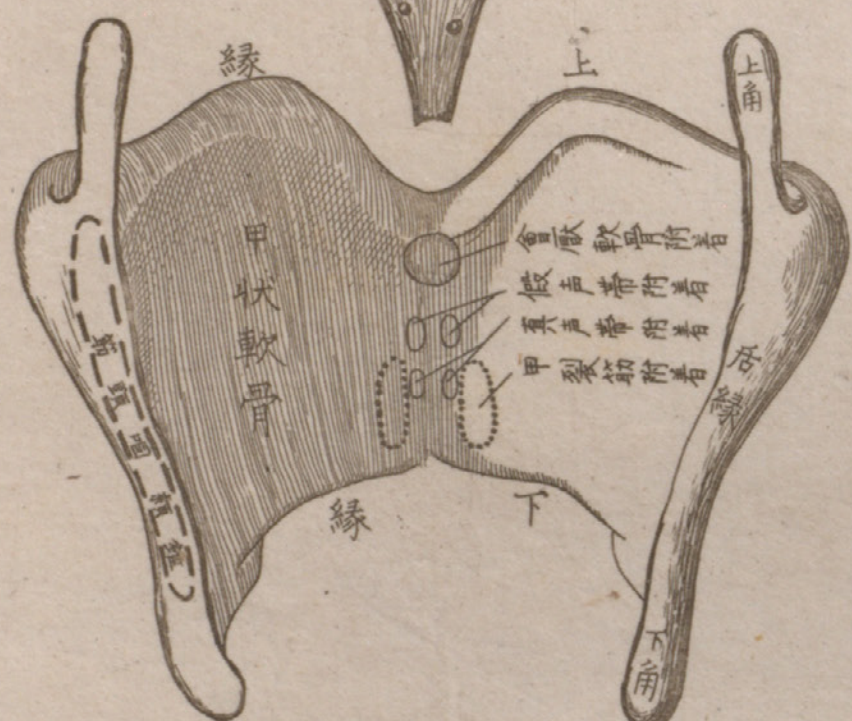
胸廓前面之圖



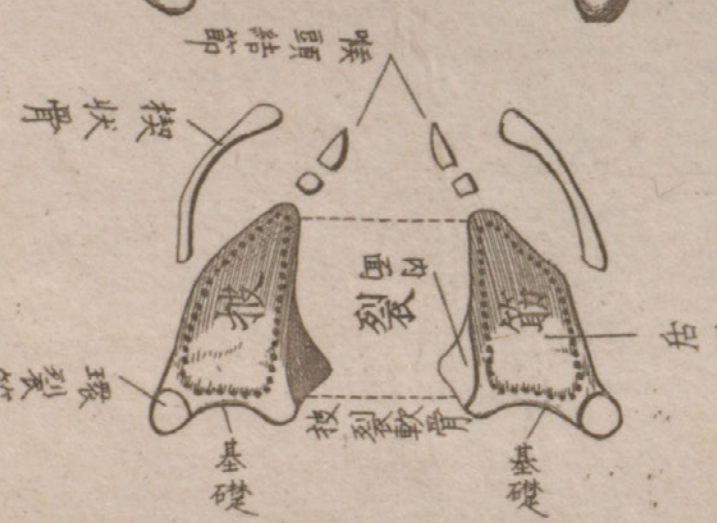
喉頭軟骨後面之圖



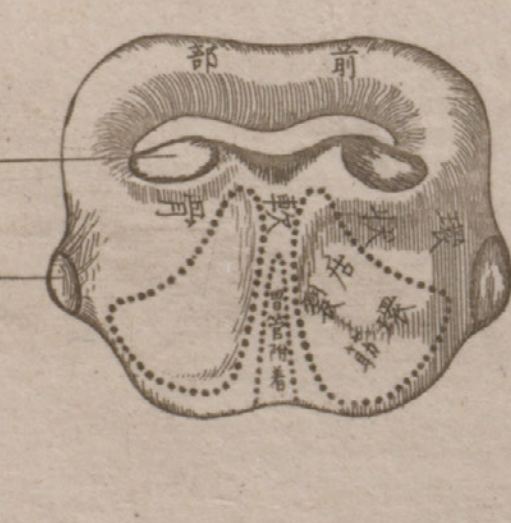
會厭軟骨



甲状軟骨

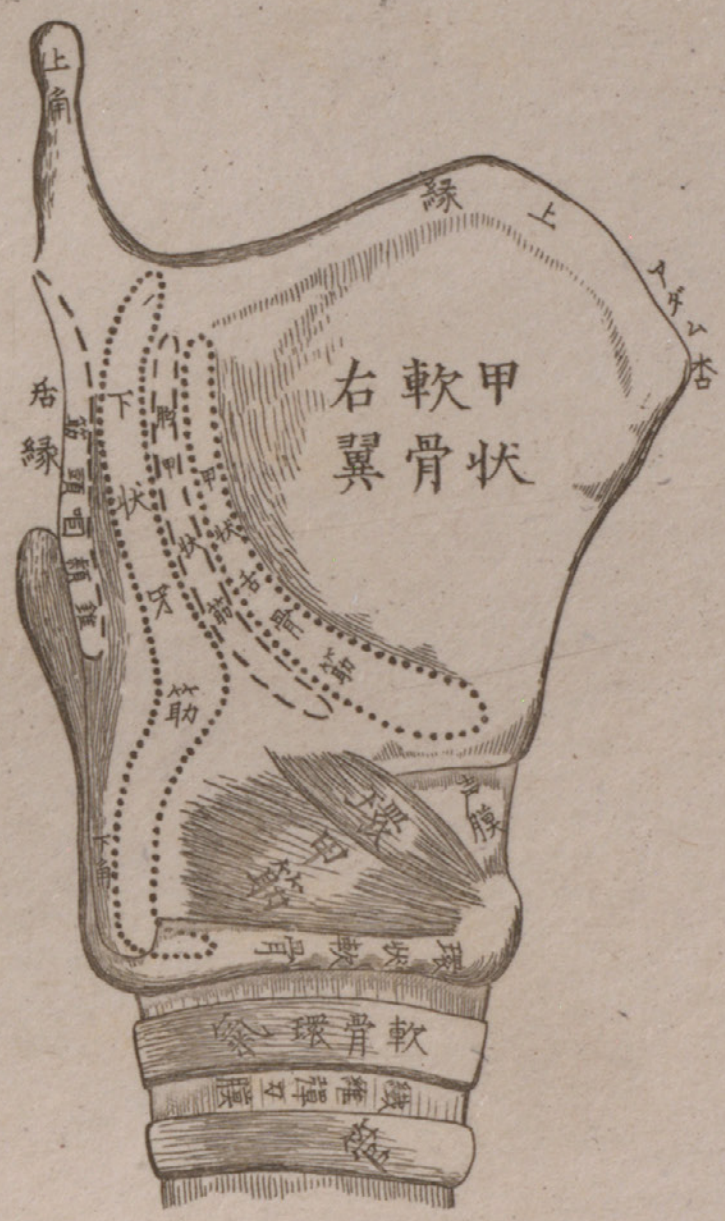


披裂軟骨

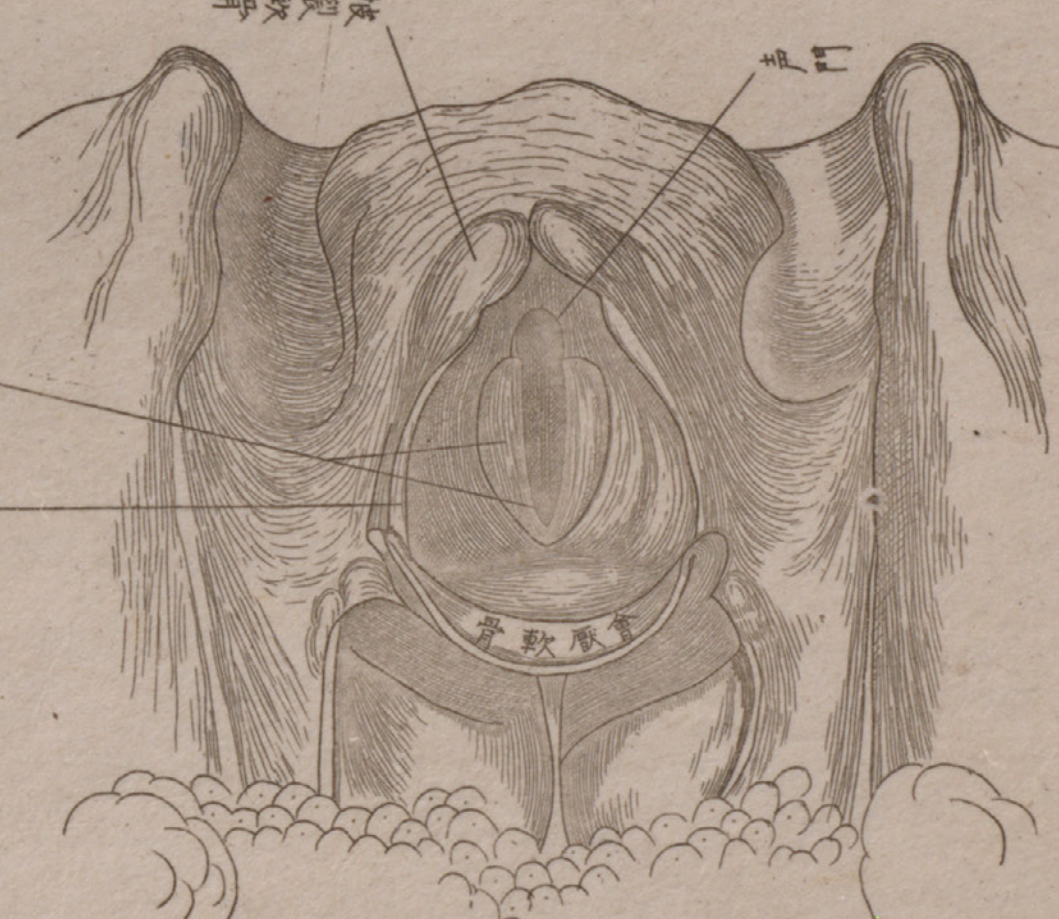


環状軟骨

甲狀軟骨及環狀軟骨側面之圖



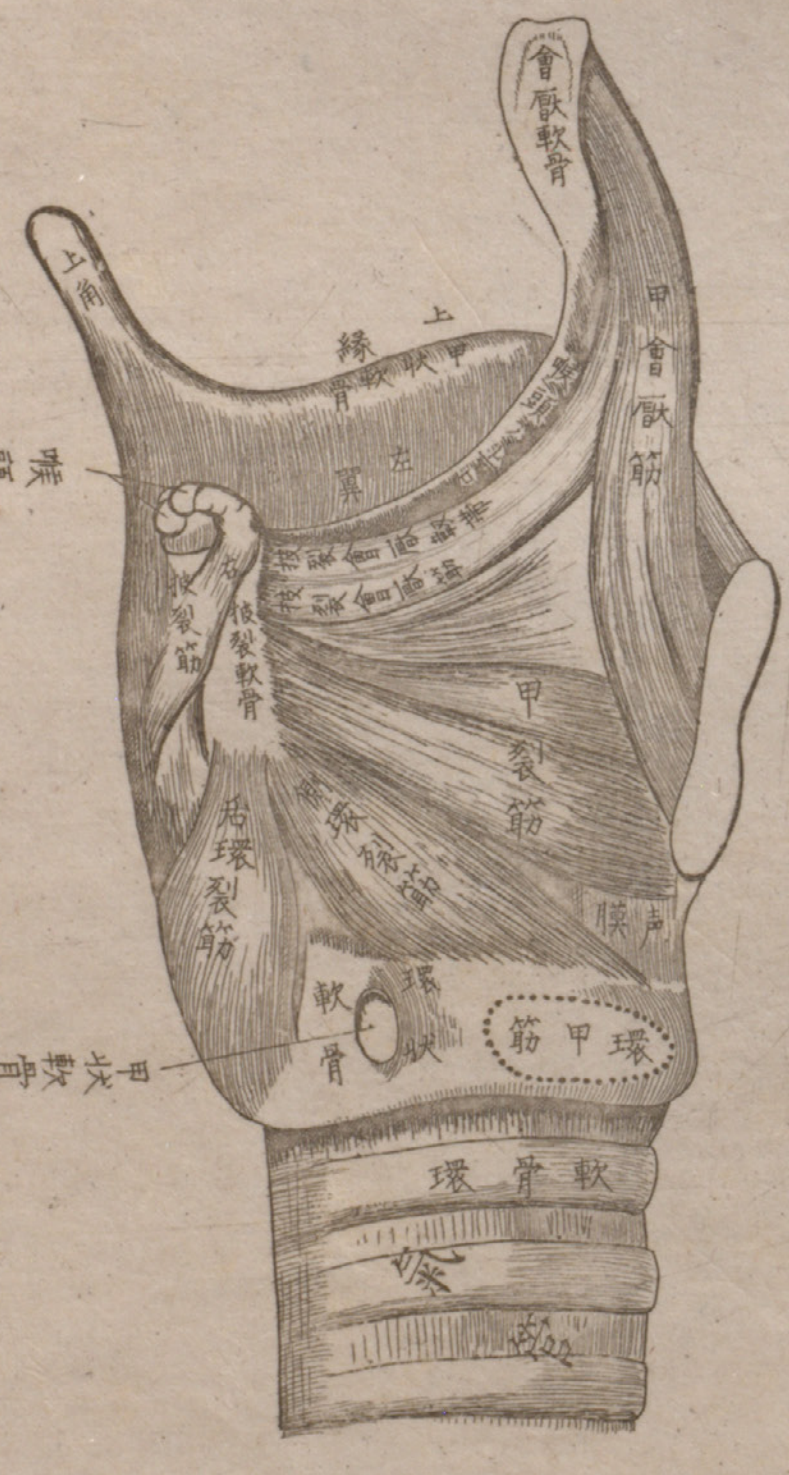
自上見喉頭及其近部之圖



縦断喉頭及氣管之上部之圖



除甲状軟骨之右翼顕喉頭諸筋之側面之圖



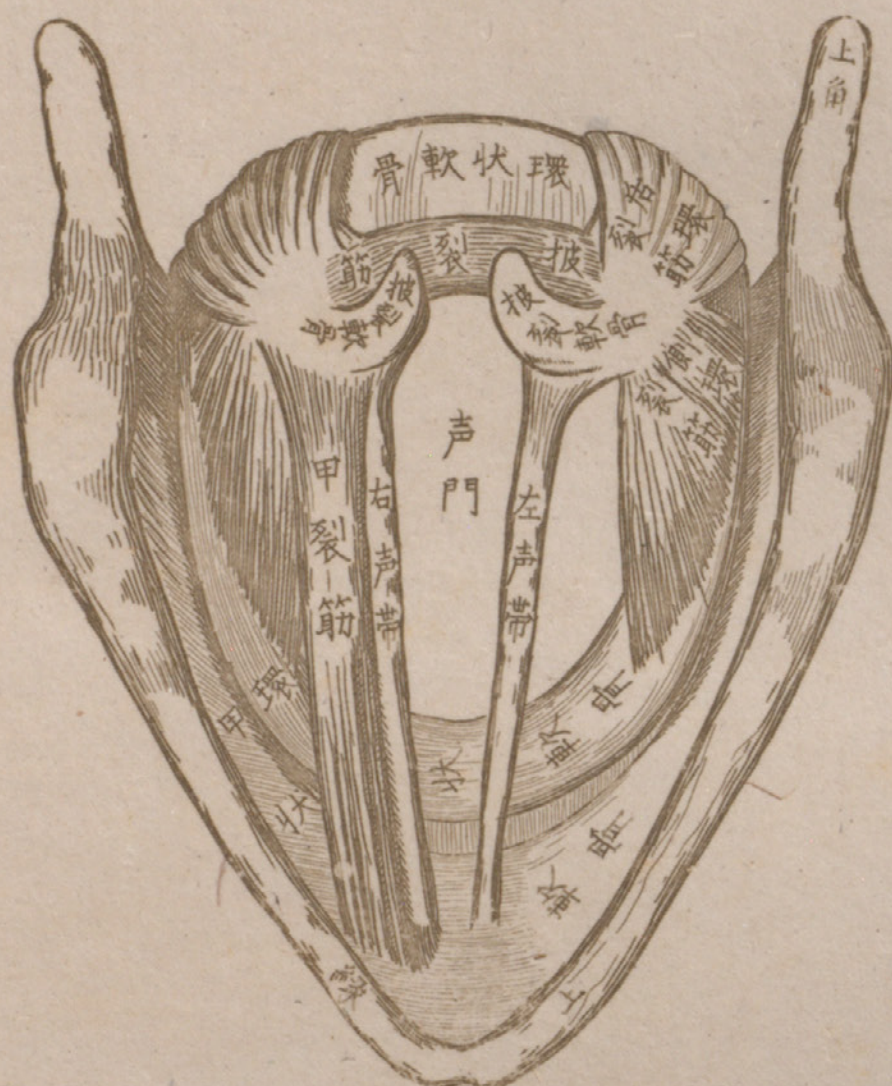
喉頭諸軟骨氣管及氣管枝前面之圖



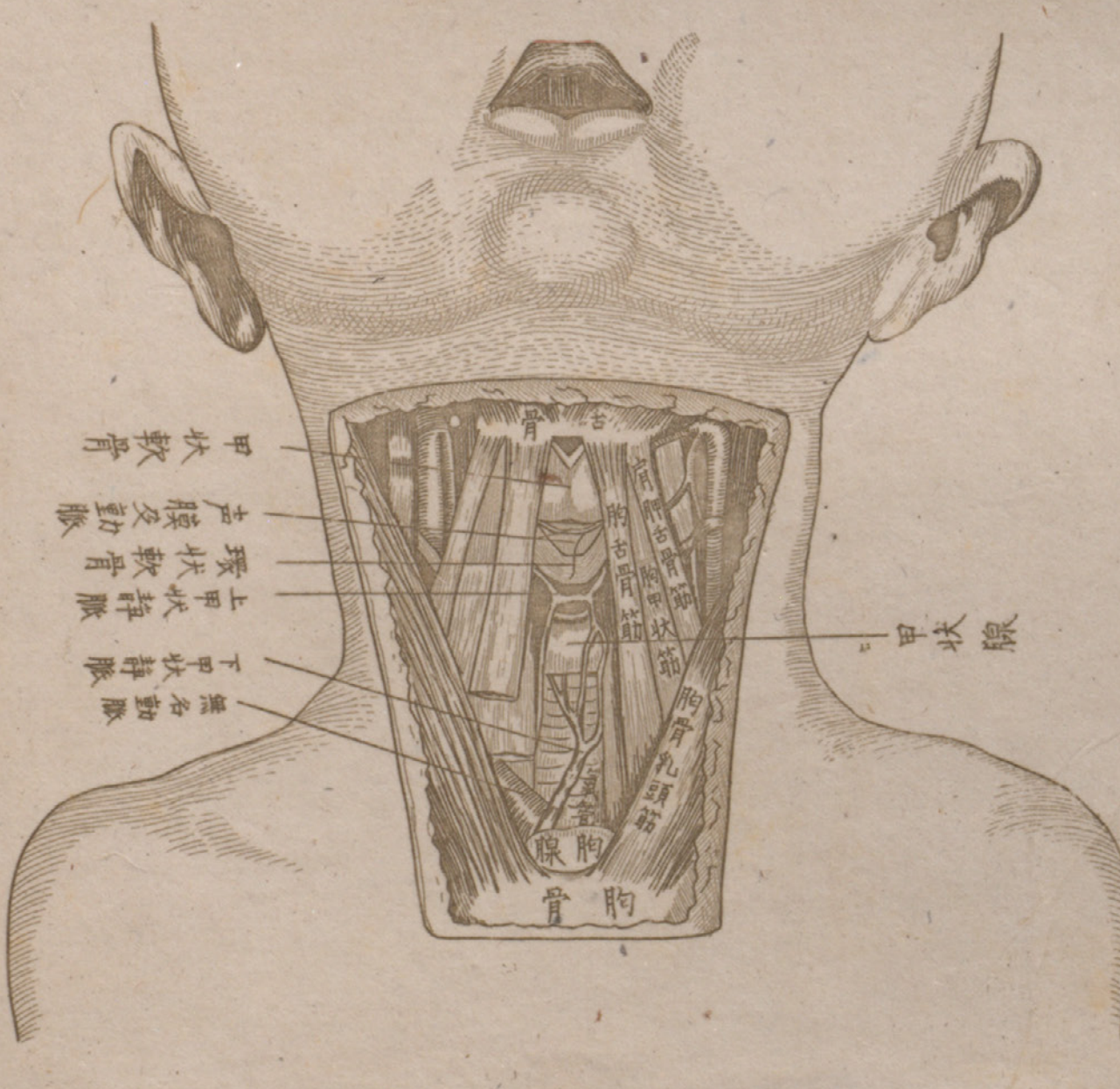
横斷氣管分岐之直上示其内景之圖



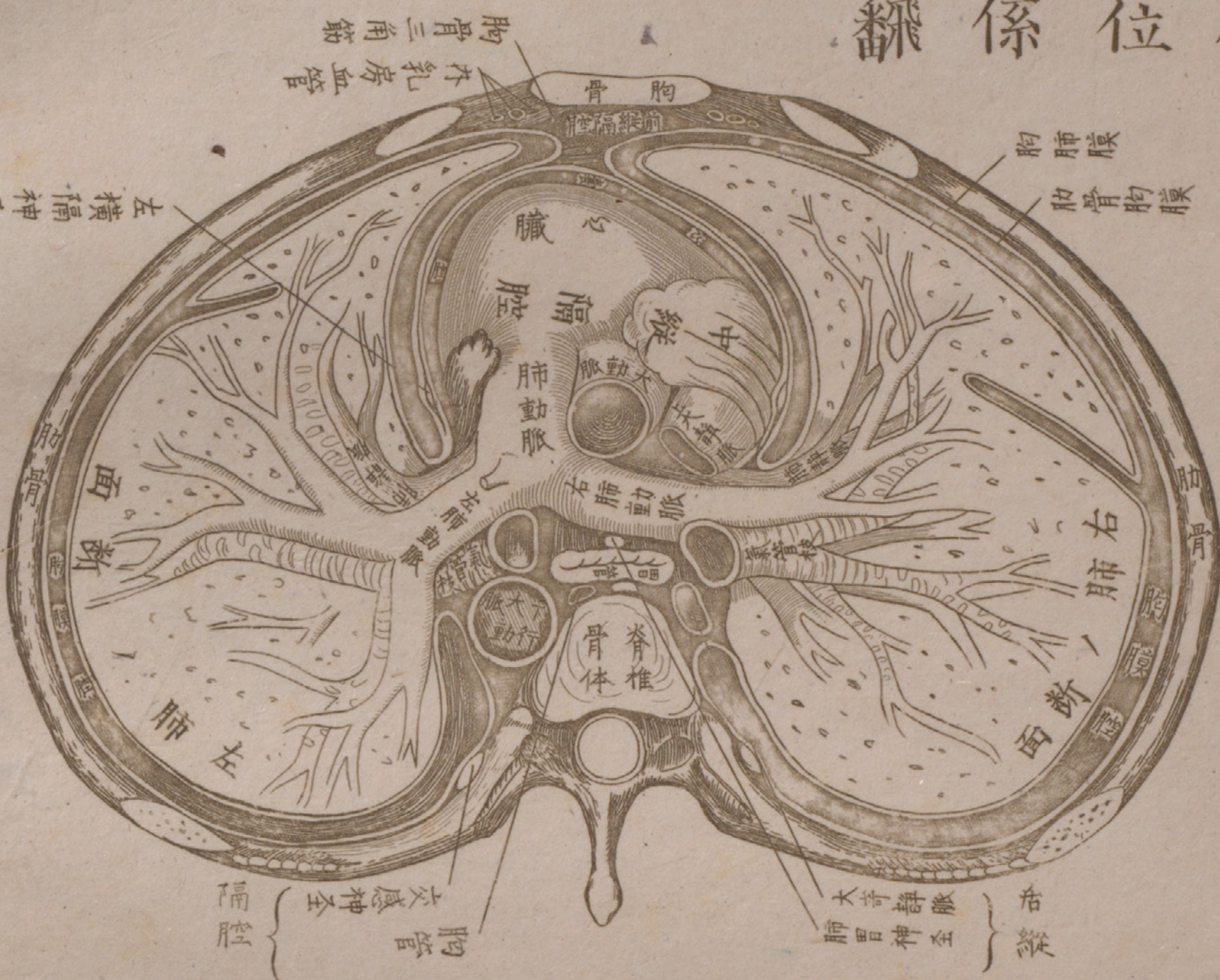
自上見喉頭內部之圖



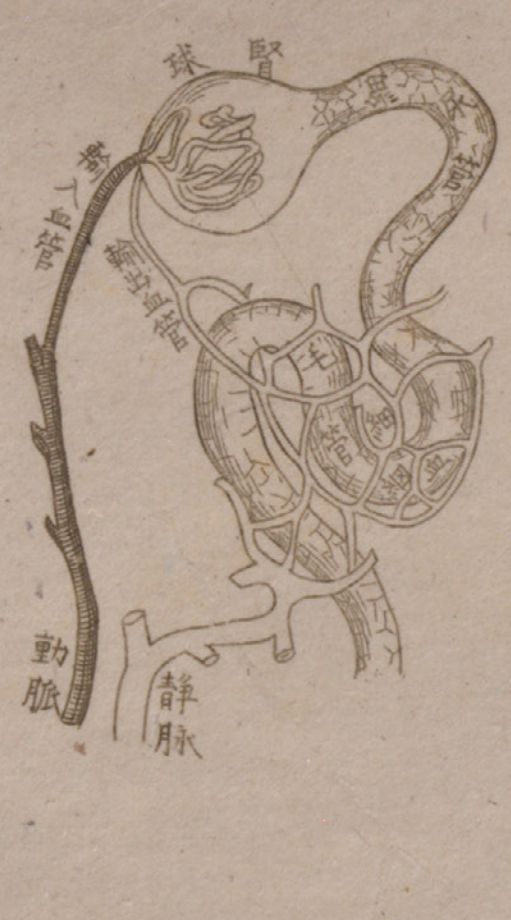
於小兒示喉頭氣管部之外科解剖之圖



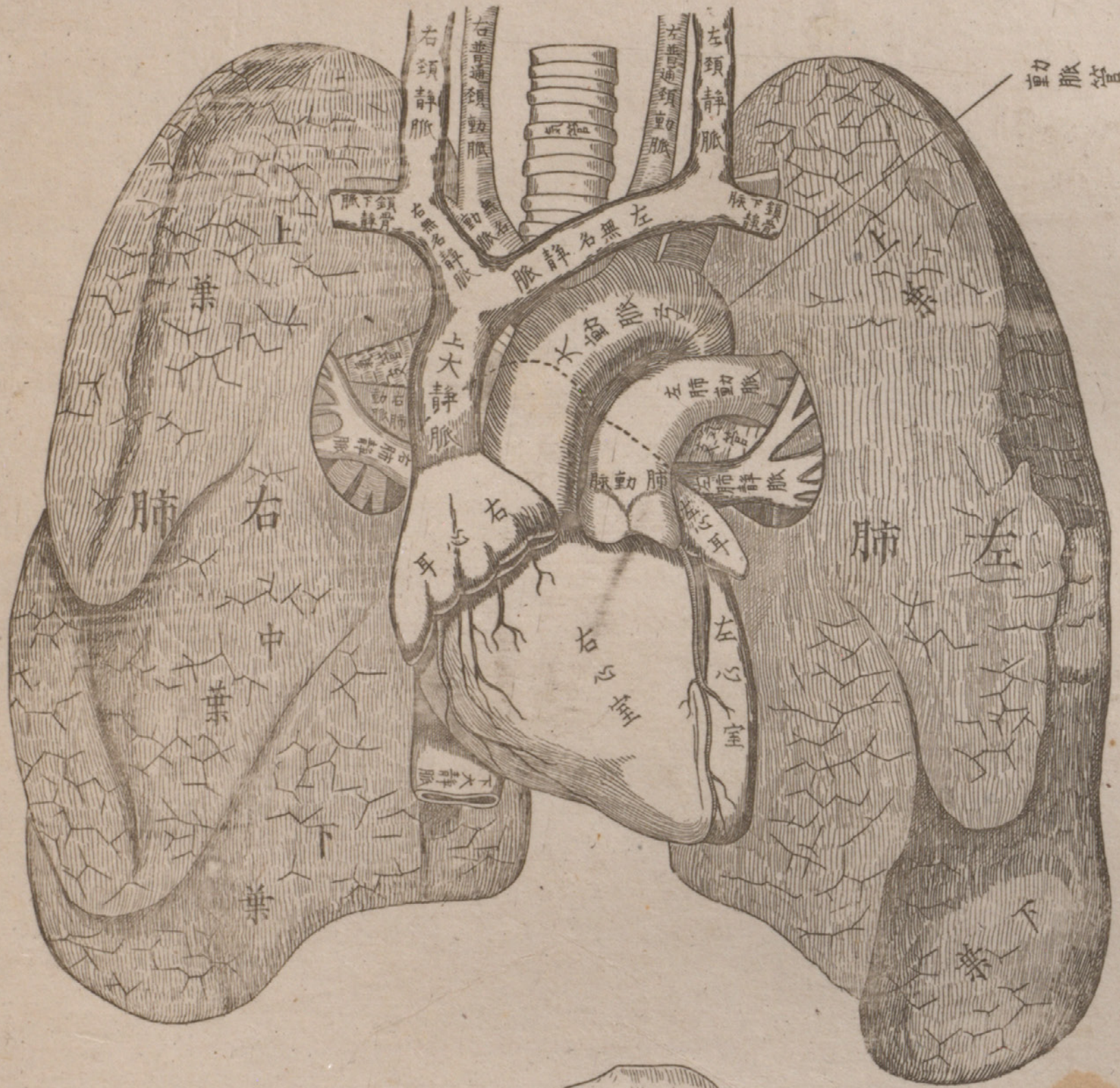
横断胸廓示内臓位置之関係及胸膜飜轉之圖



腎臓微細構造之圖



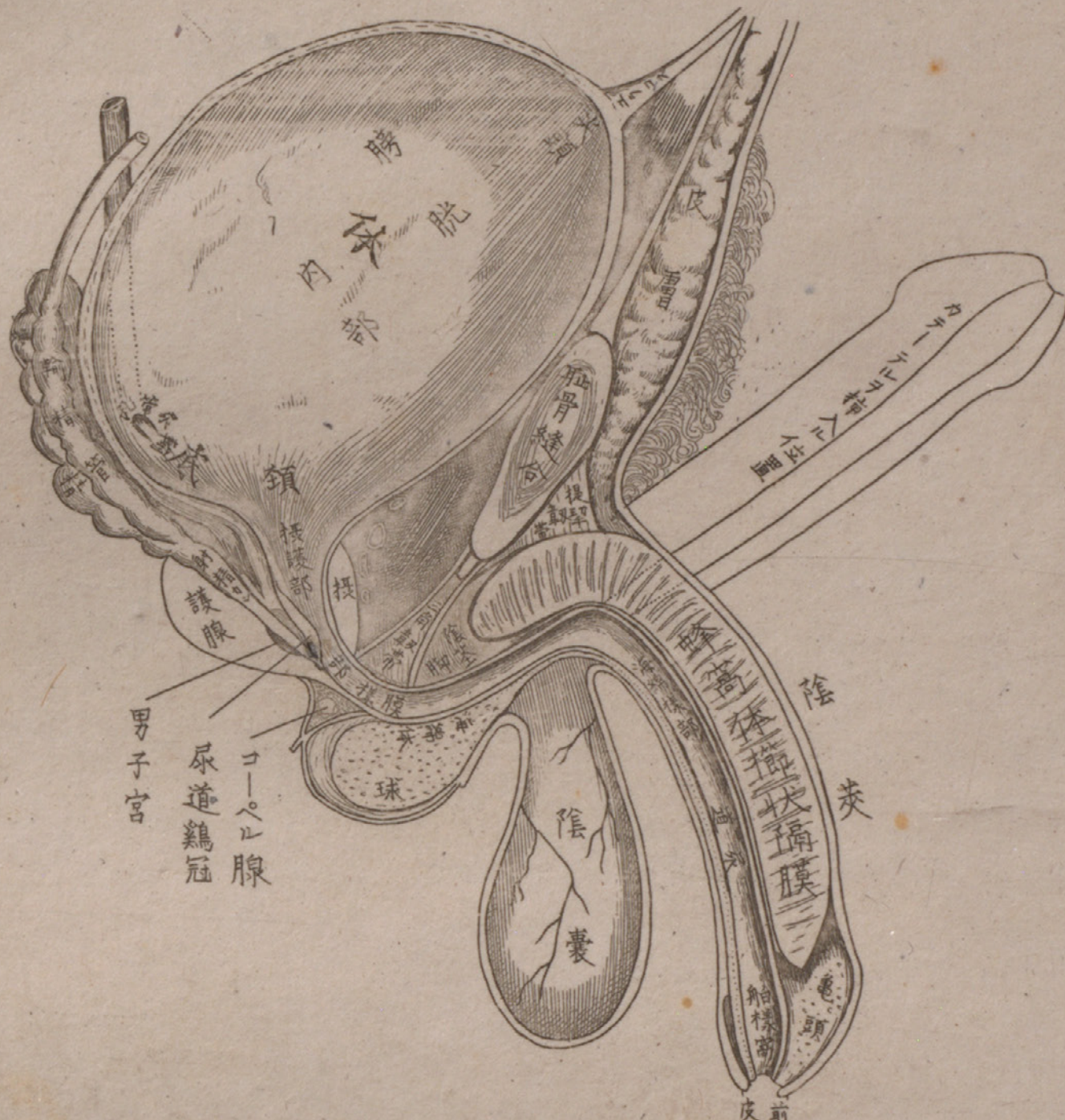
心肺前面之圖



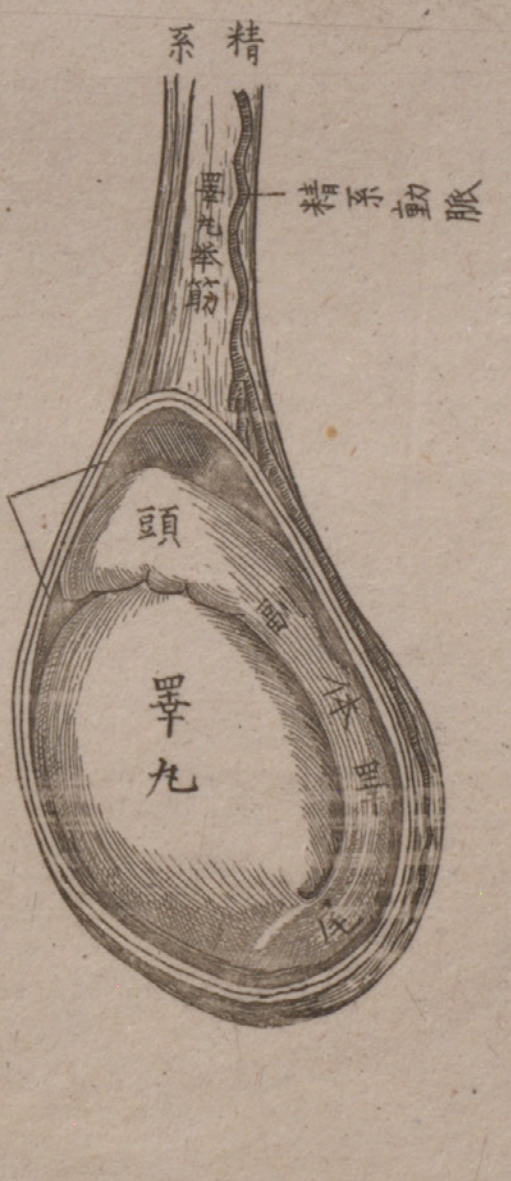
腎臟縱斷之圖



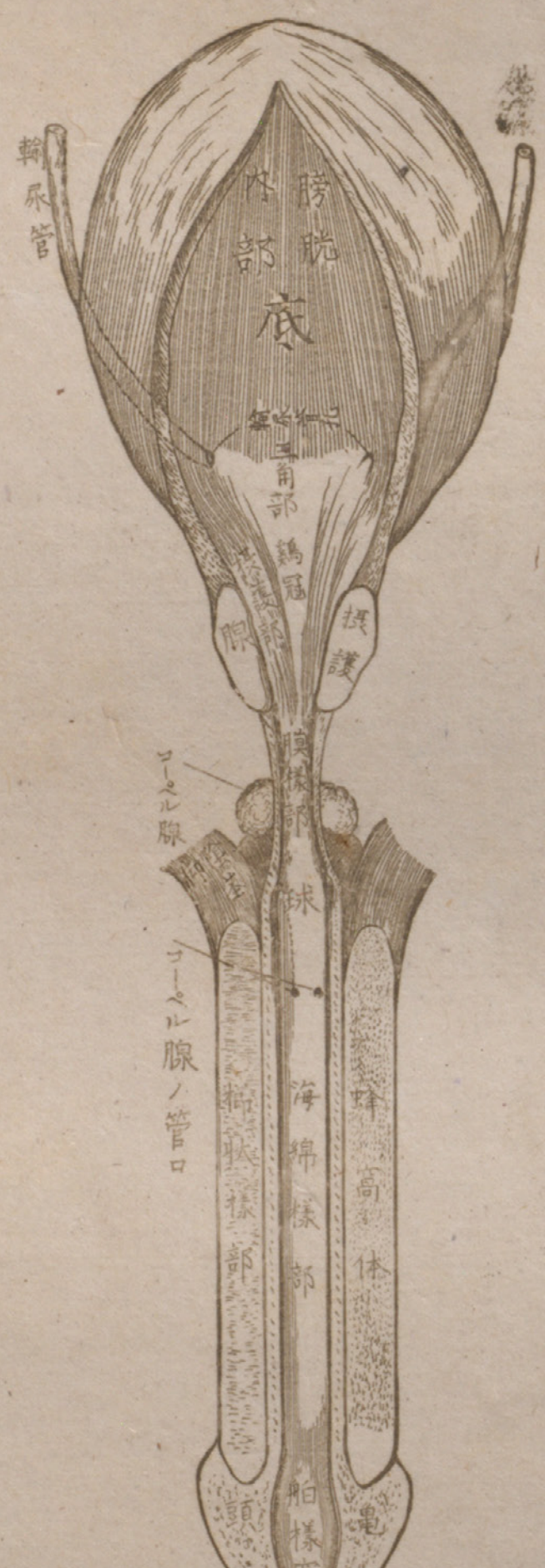
膀胱陰茎尿道縦断之圖



開固有莢膜示睪丸之位置之圖



截開膀胱及尿道見自上方之圖



縱断睪丸示腺管之配列之圖



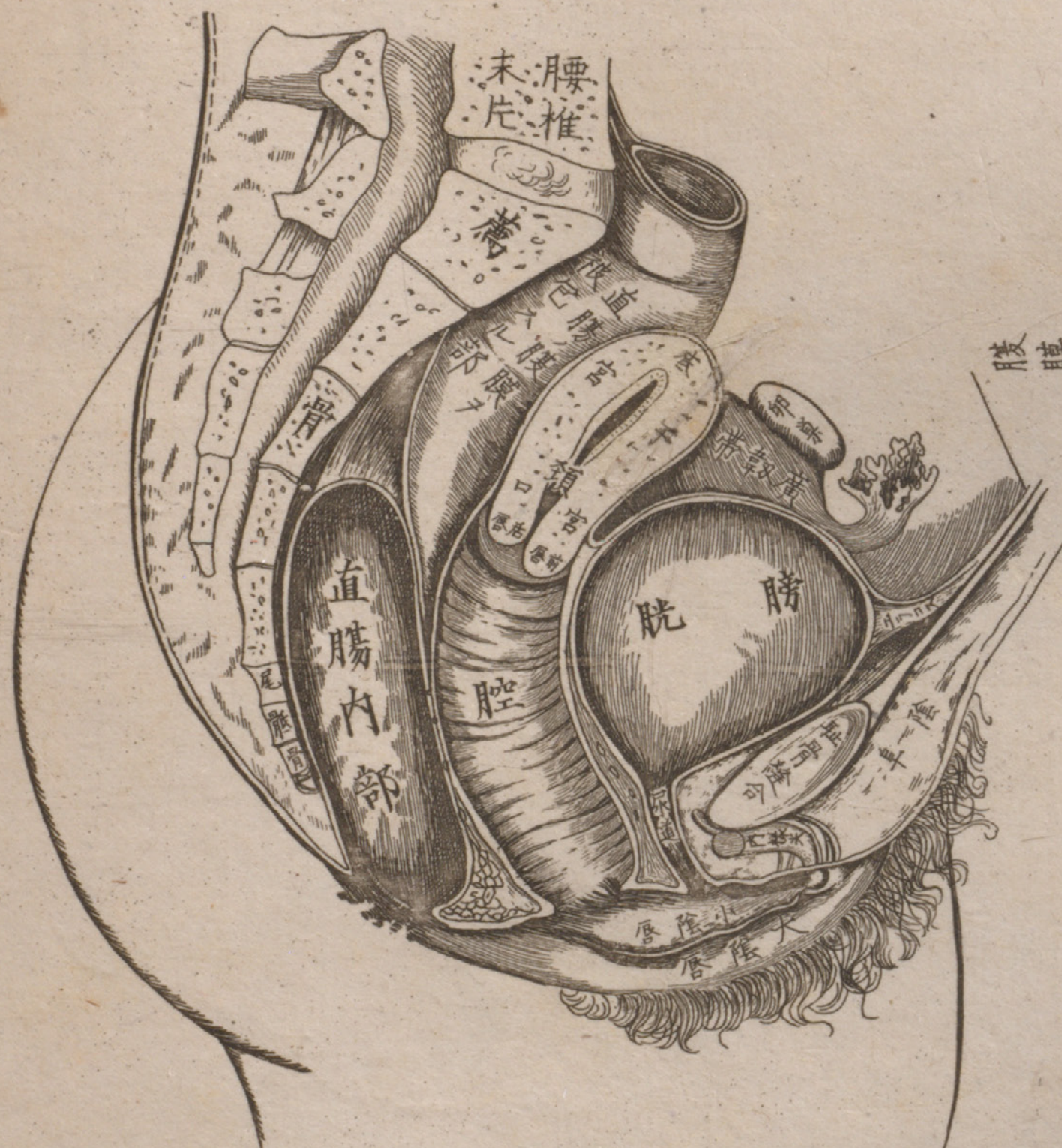
顕膀胱底輸精管及精嚢之関係之圖



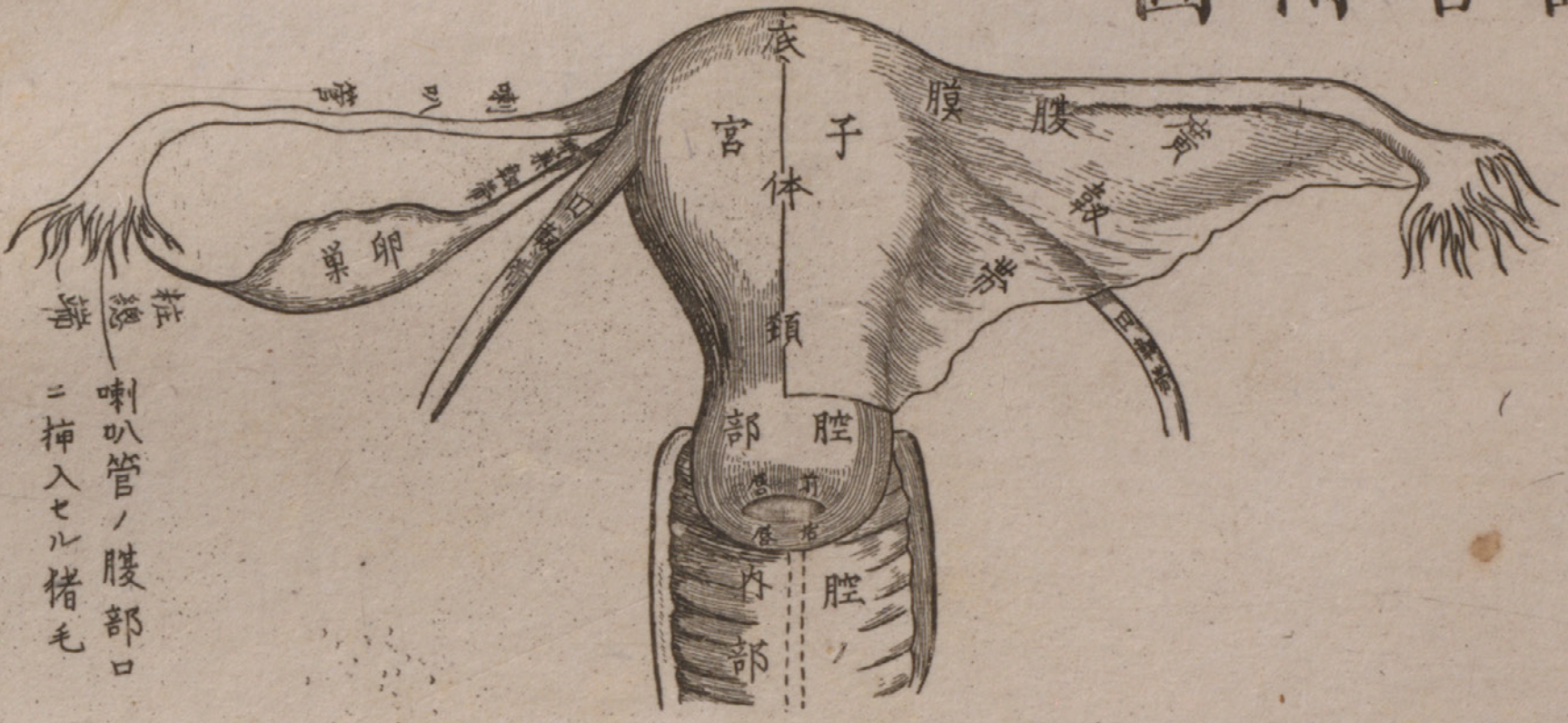
婦人之外陰部之圖



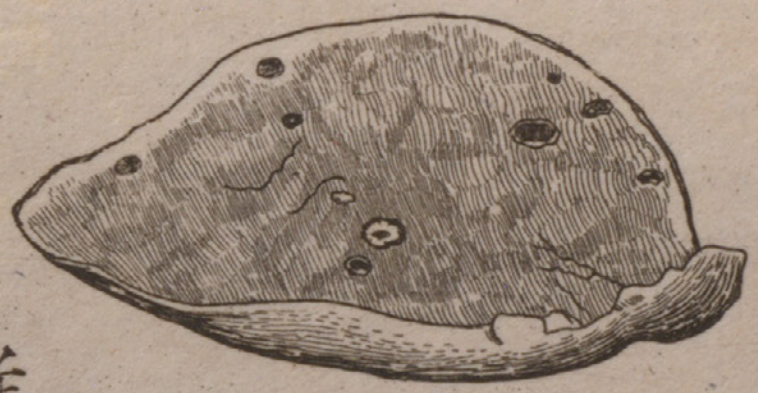
縱斷婦人之骨盤示其臟腑之位置之圖



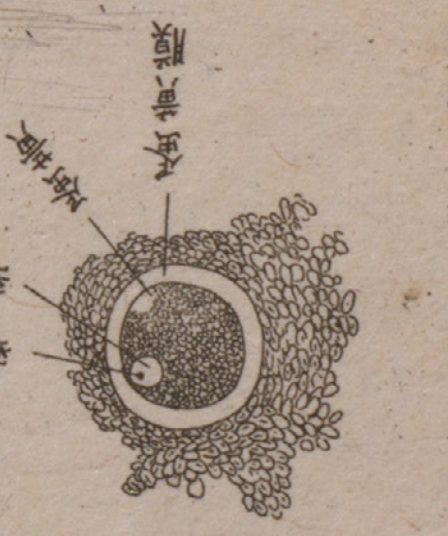
自前面見子宮及其附属之圖



縦断未嫁婦之卵巣示其間隔及卵嚢之圖



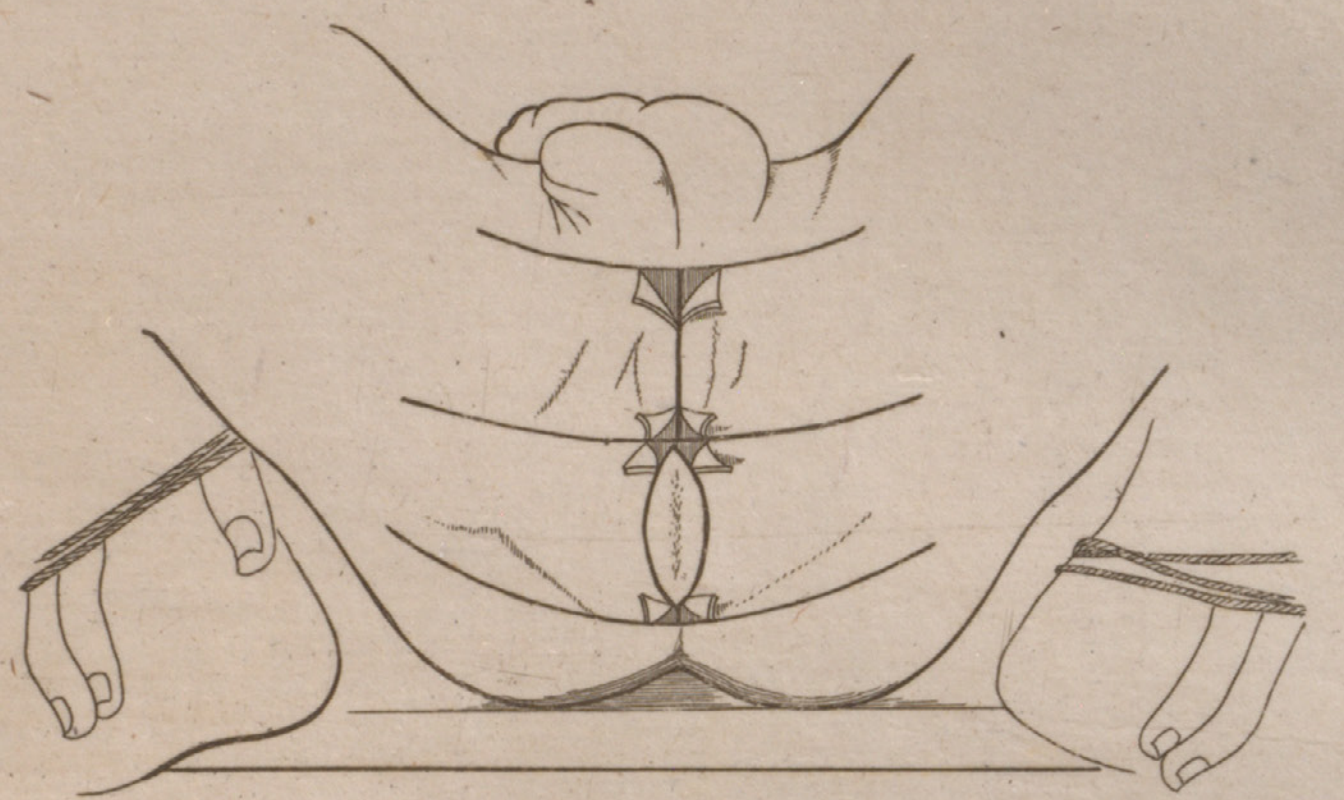
牝豕之胚卵之圖



縦断卵嚢之圖

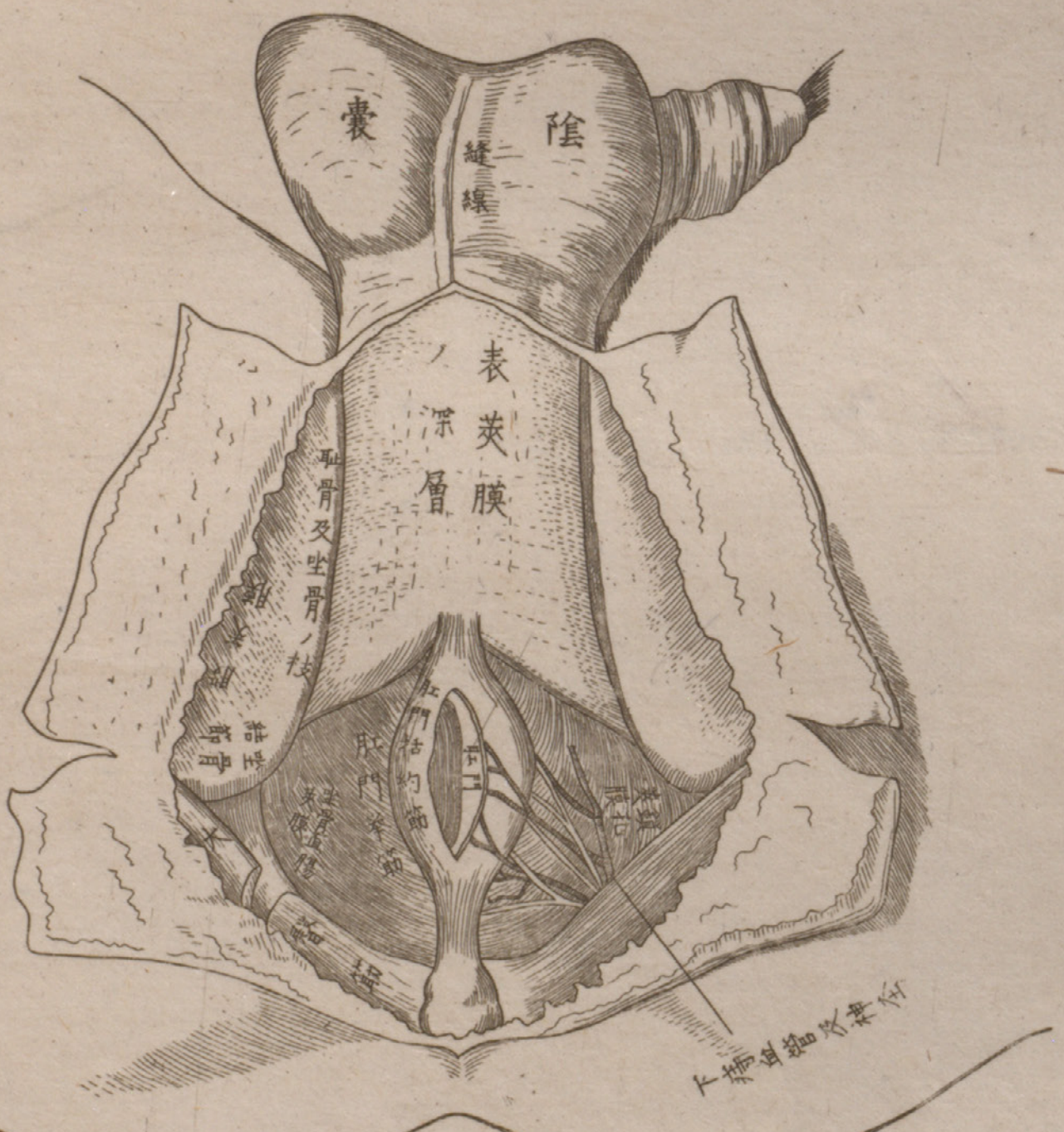


會陰及坐骨直腸部解剖式之圖

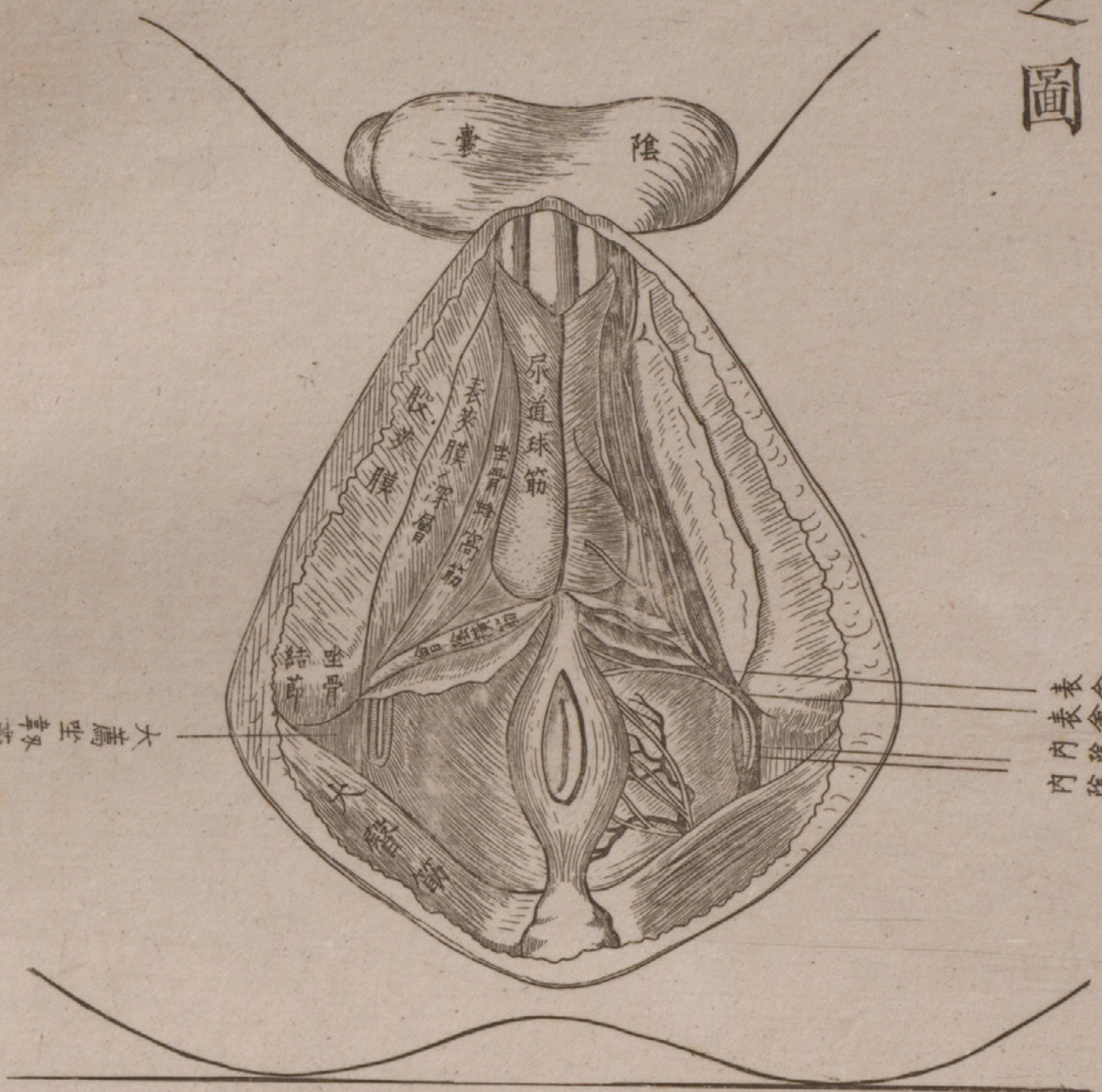


會陰之圖

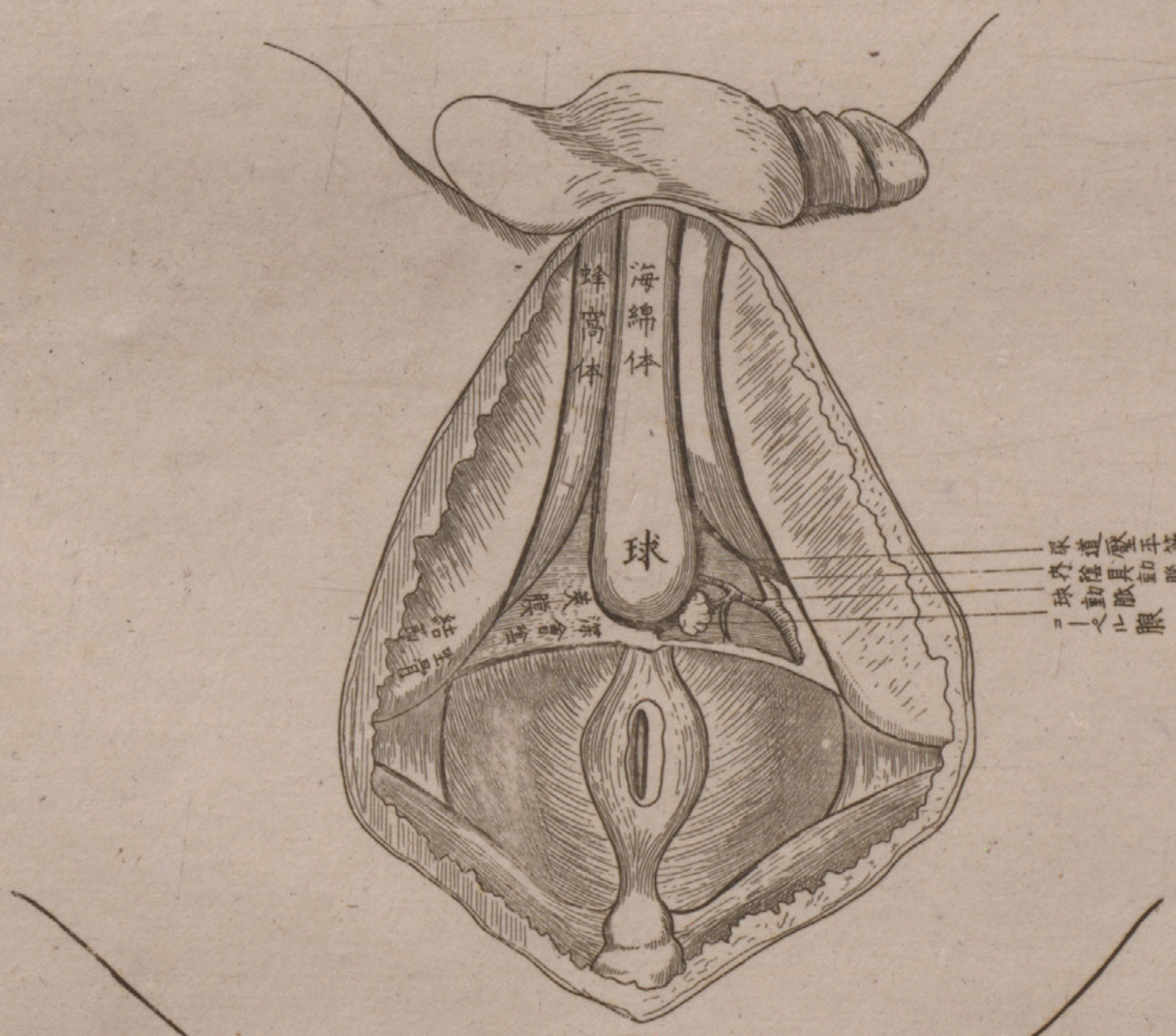
皮膚及表莢膜ノ表層ヲ除キテ示ス



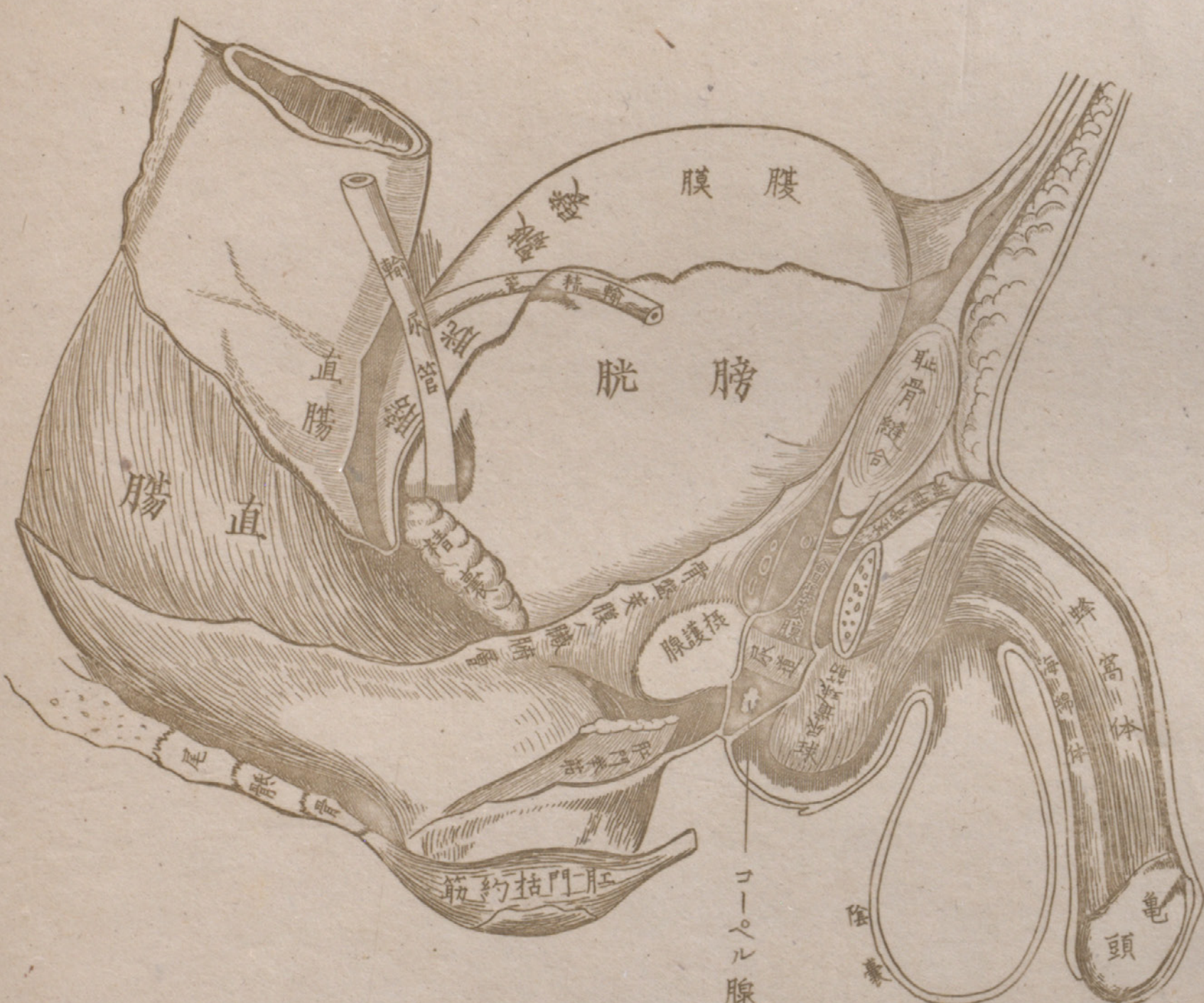
會陰之淺在諸筋及血管之圖



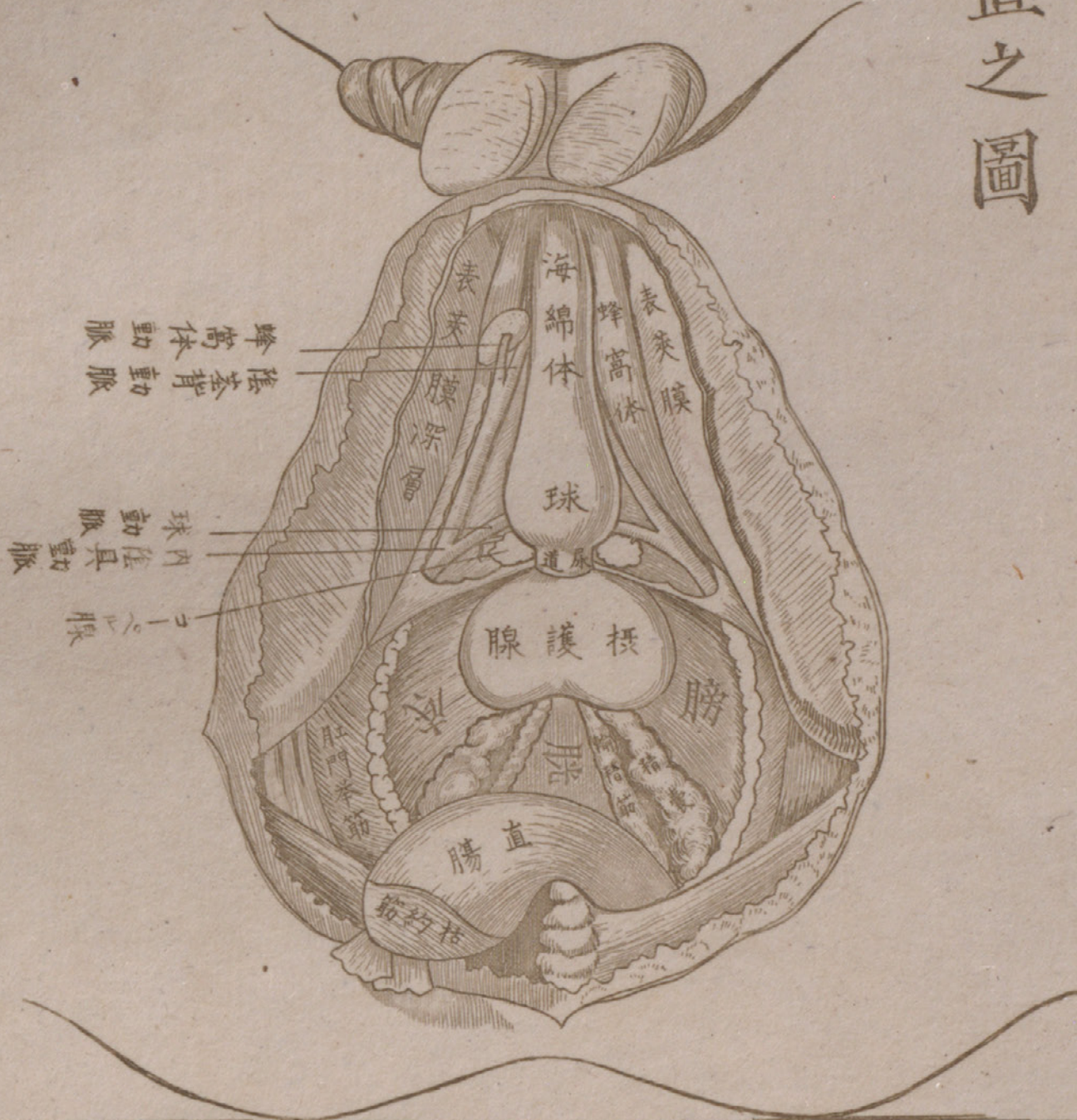
深會陰莢膜之圖



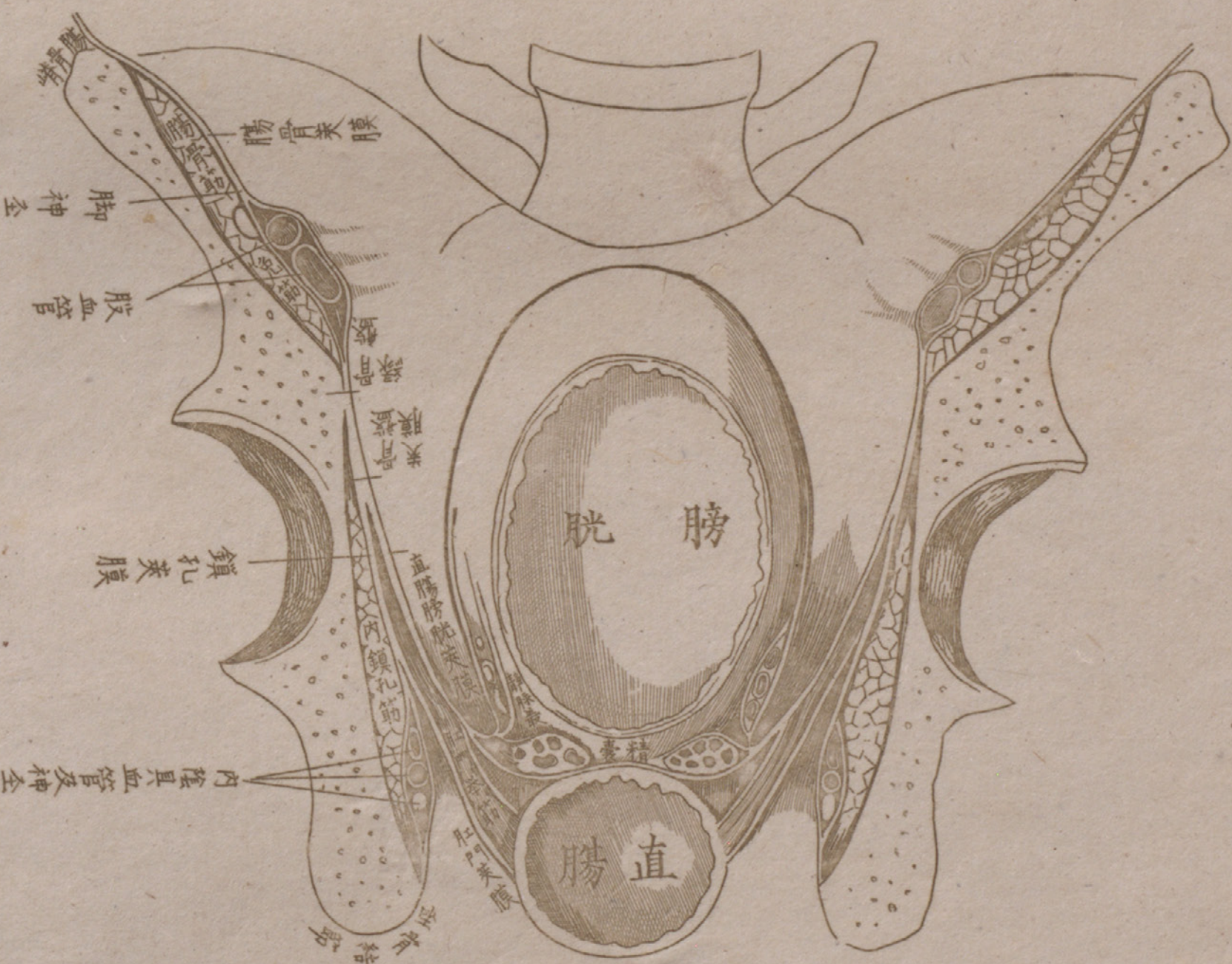
於男子之骨盤臟腑之側面示其莢膜及會陰莢膜之圖



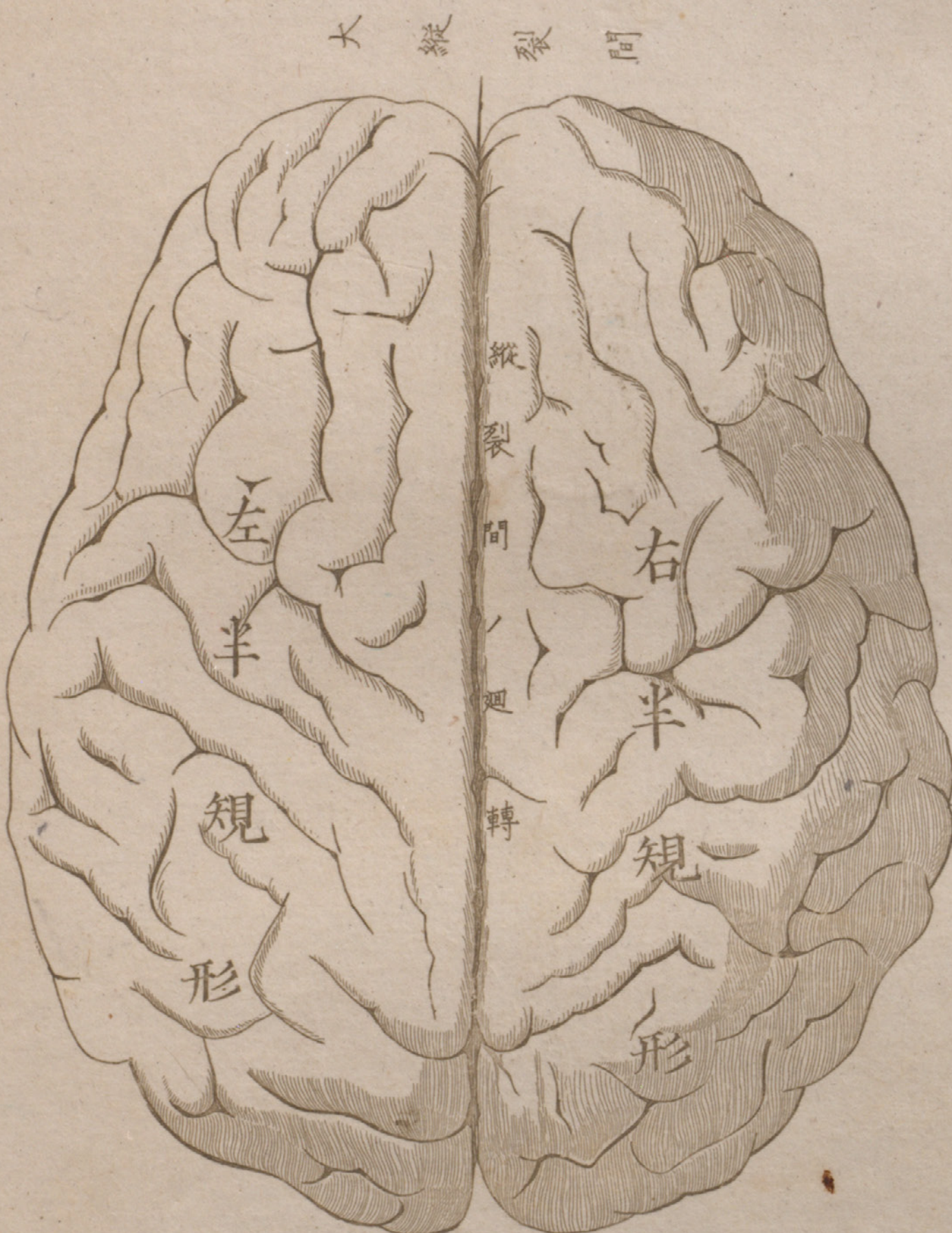
於骨盤之出口見其臟腑之位置之圖



橫斷骨盤示其莢膜之圖



除軟膜示大脳上面之圖

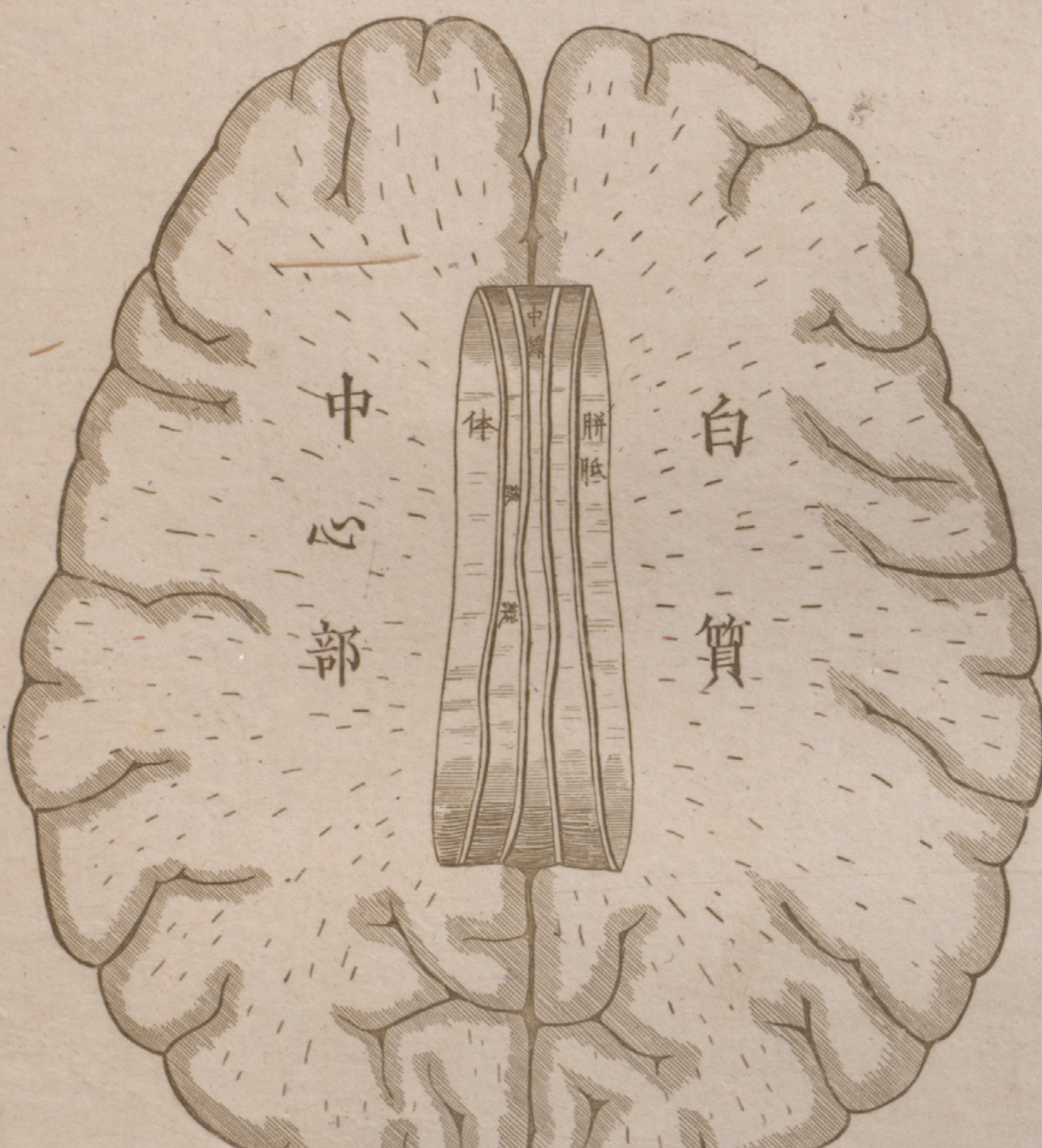


大腦下面之圖

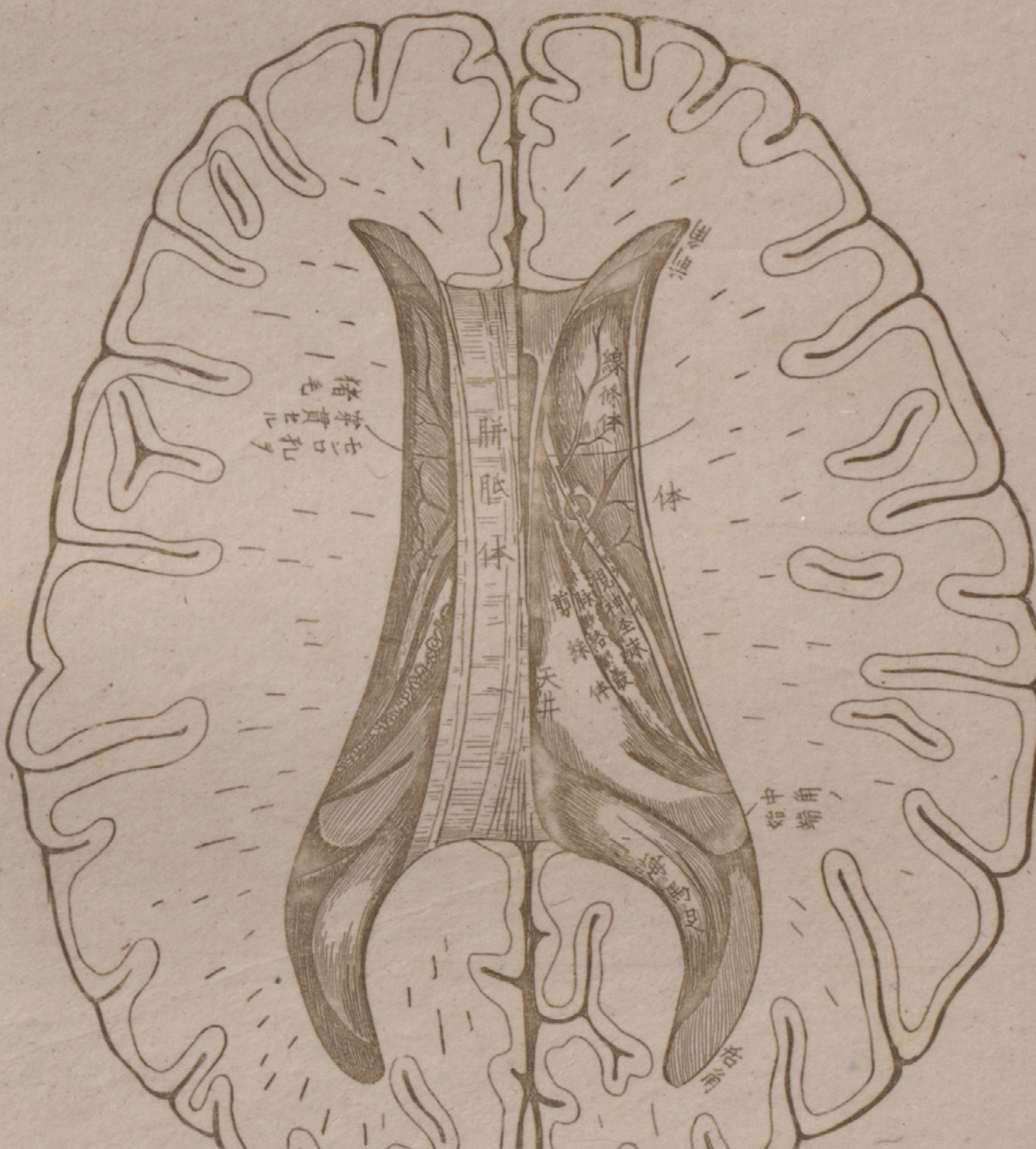


大脳断面之圖

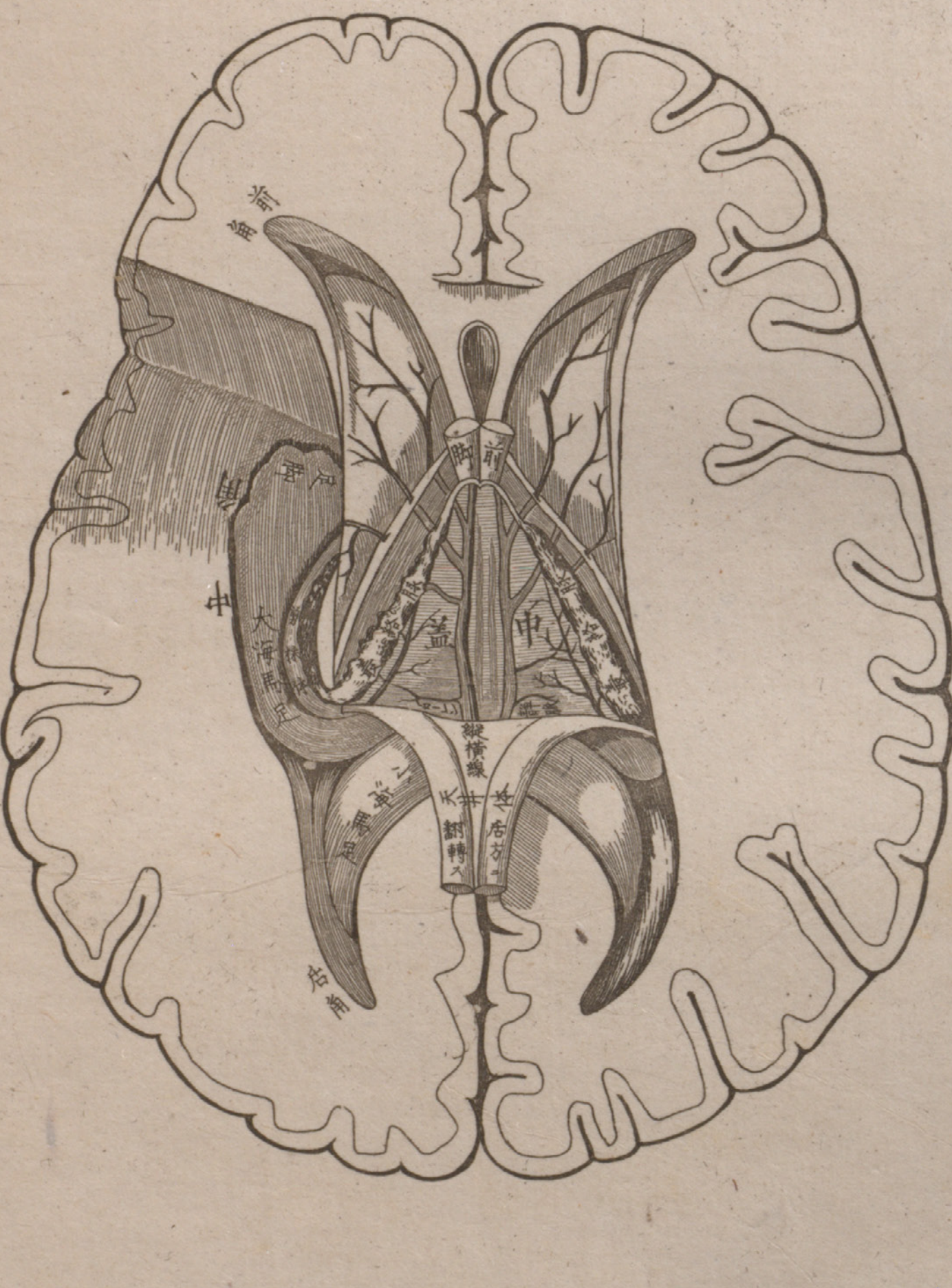
胼胝体ノ位線ニ沿ヒ横断ス



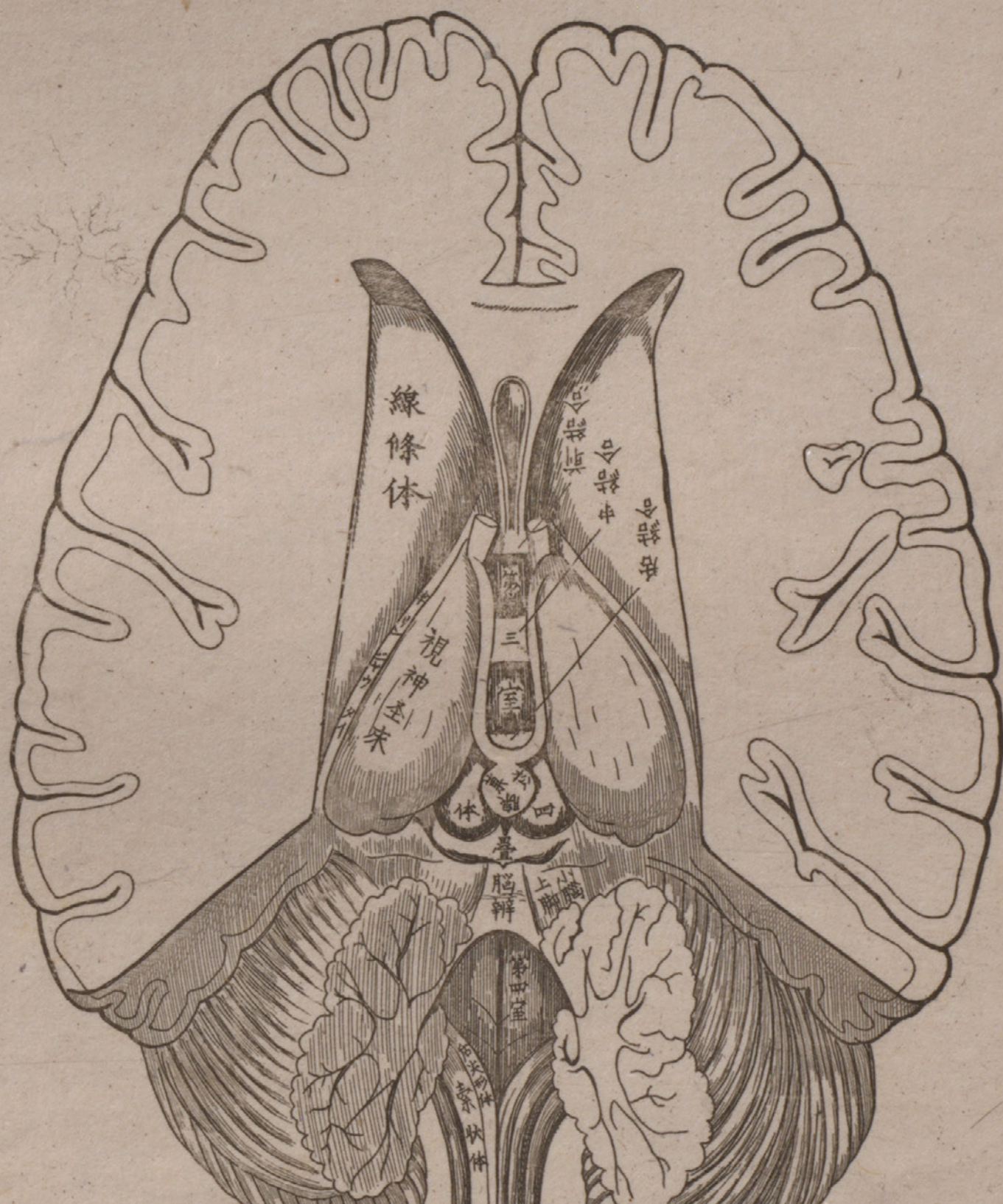
大脳側室之圖



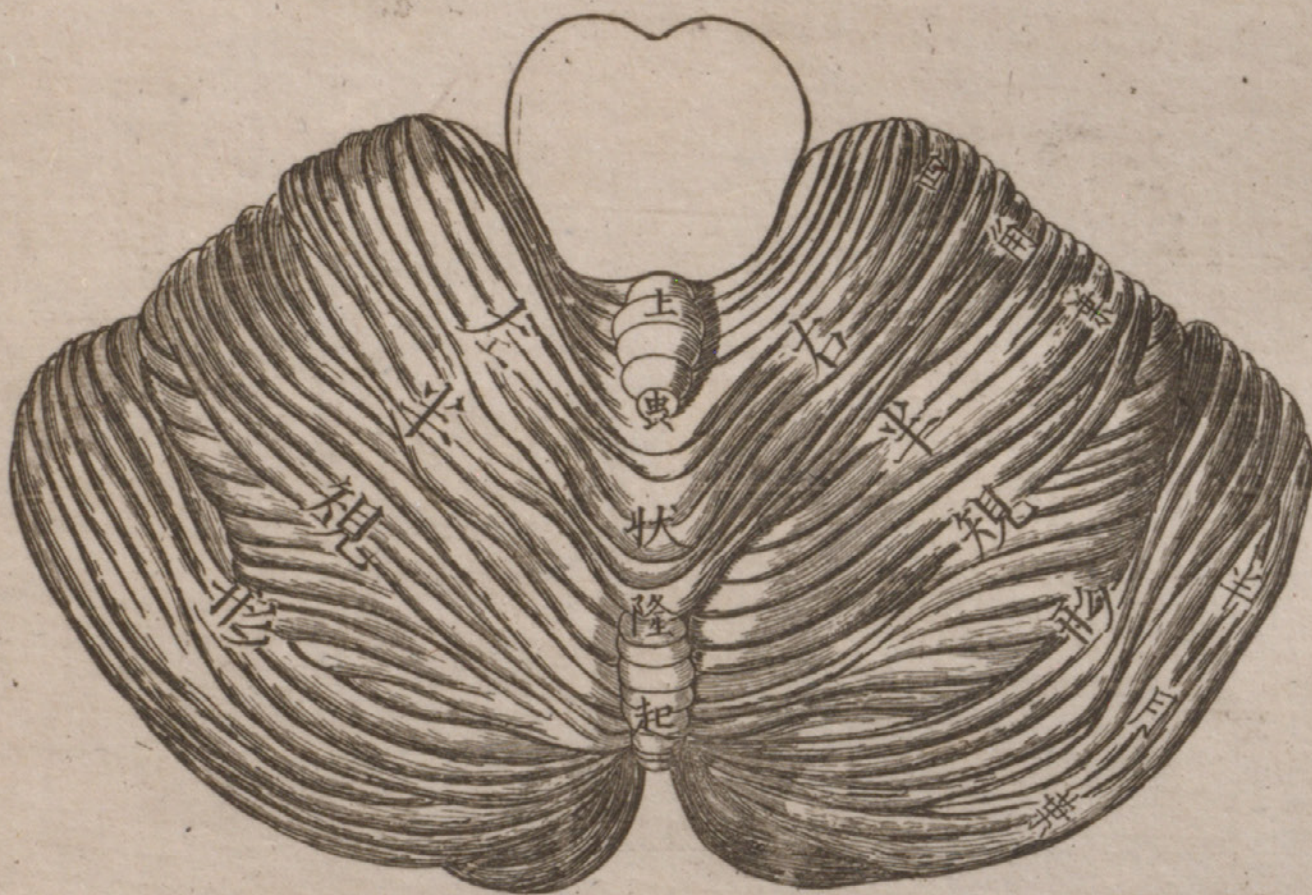
天井中蓋及側室中角之圖



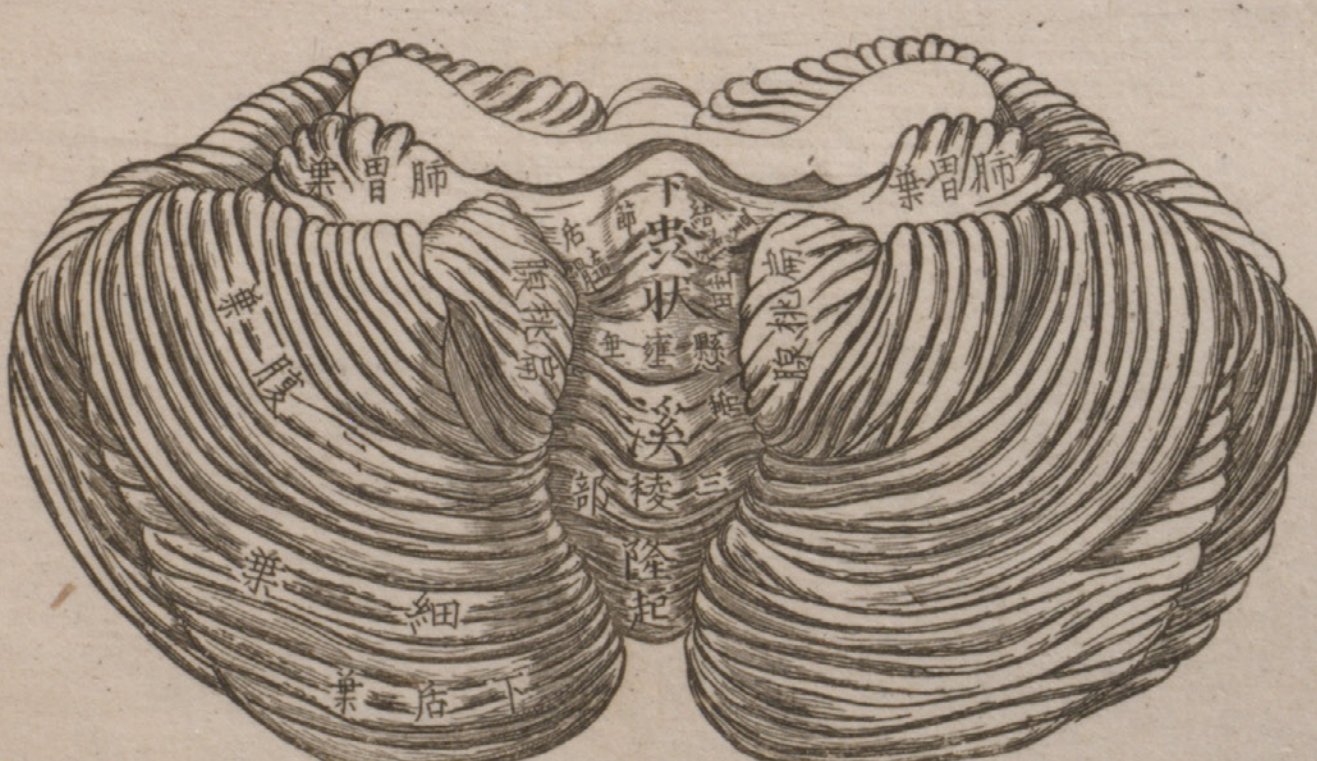
第三及第四室之圖



小腦上面之圖



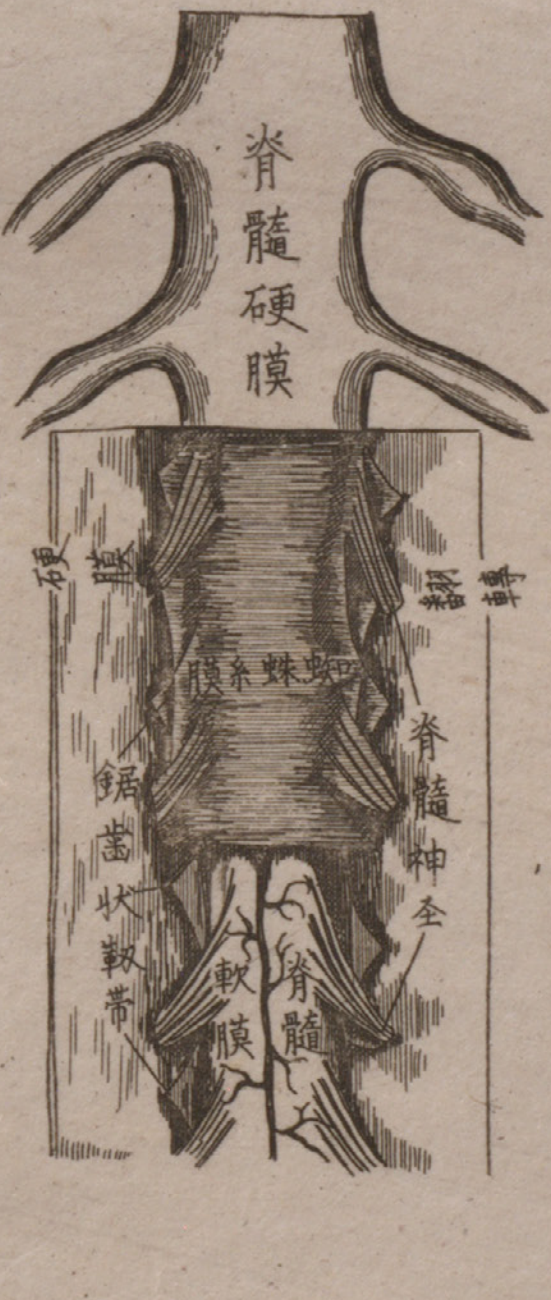
小腦下面之圖



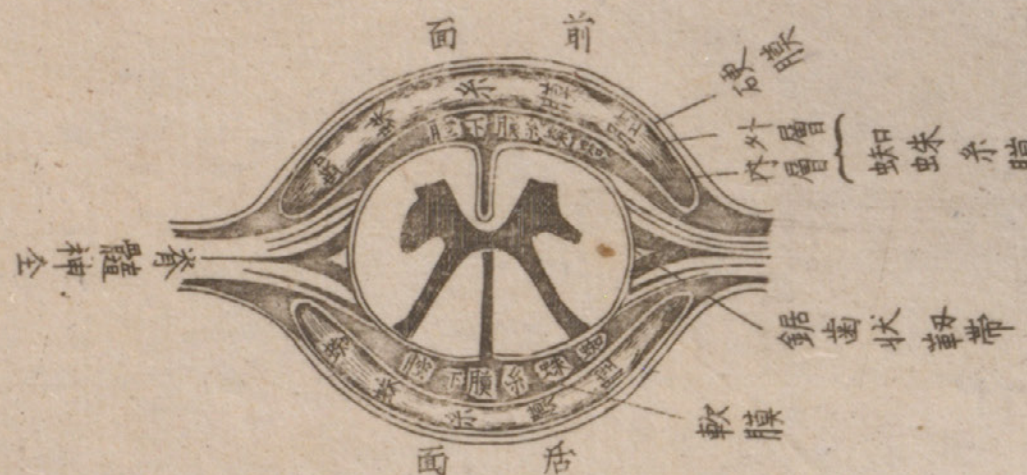
小腦縦断之圖



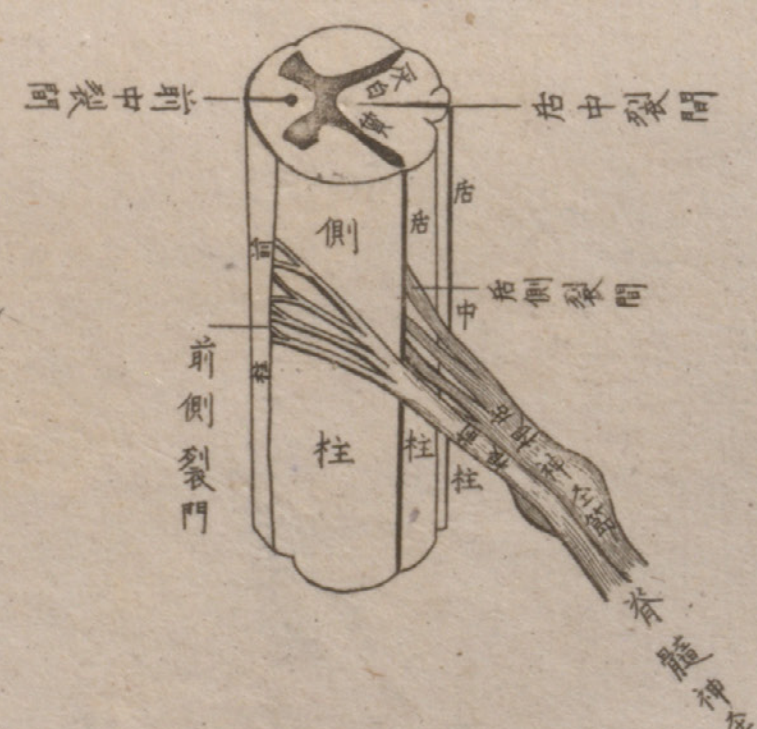
脊髓及其被膜之圖



横断脊髓及其被膜之圖



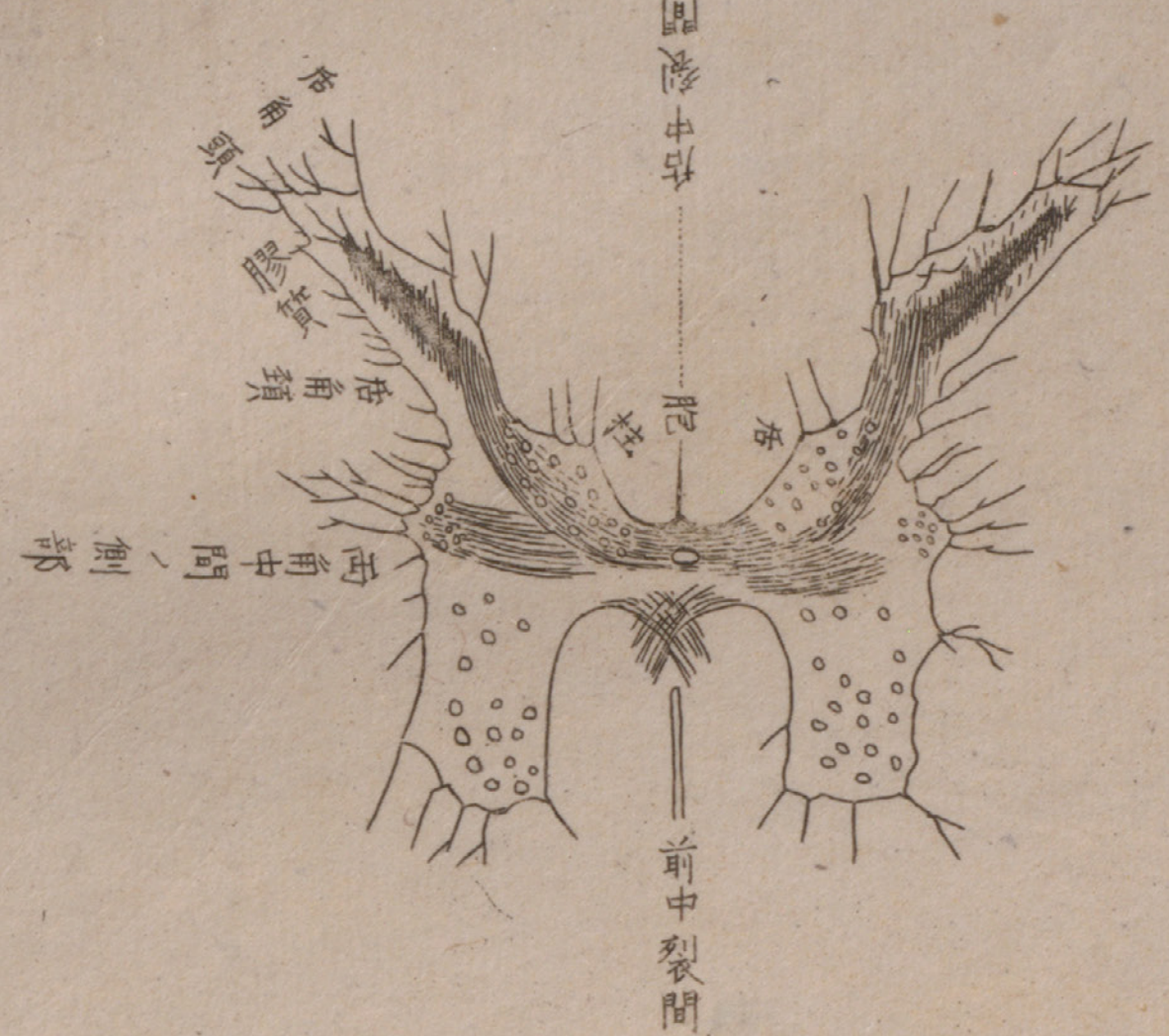
自脊髓之側面見其裂間及髓柱之配列之圖



横断脊髓體之圖

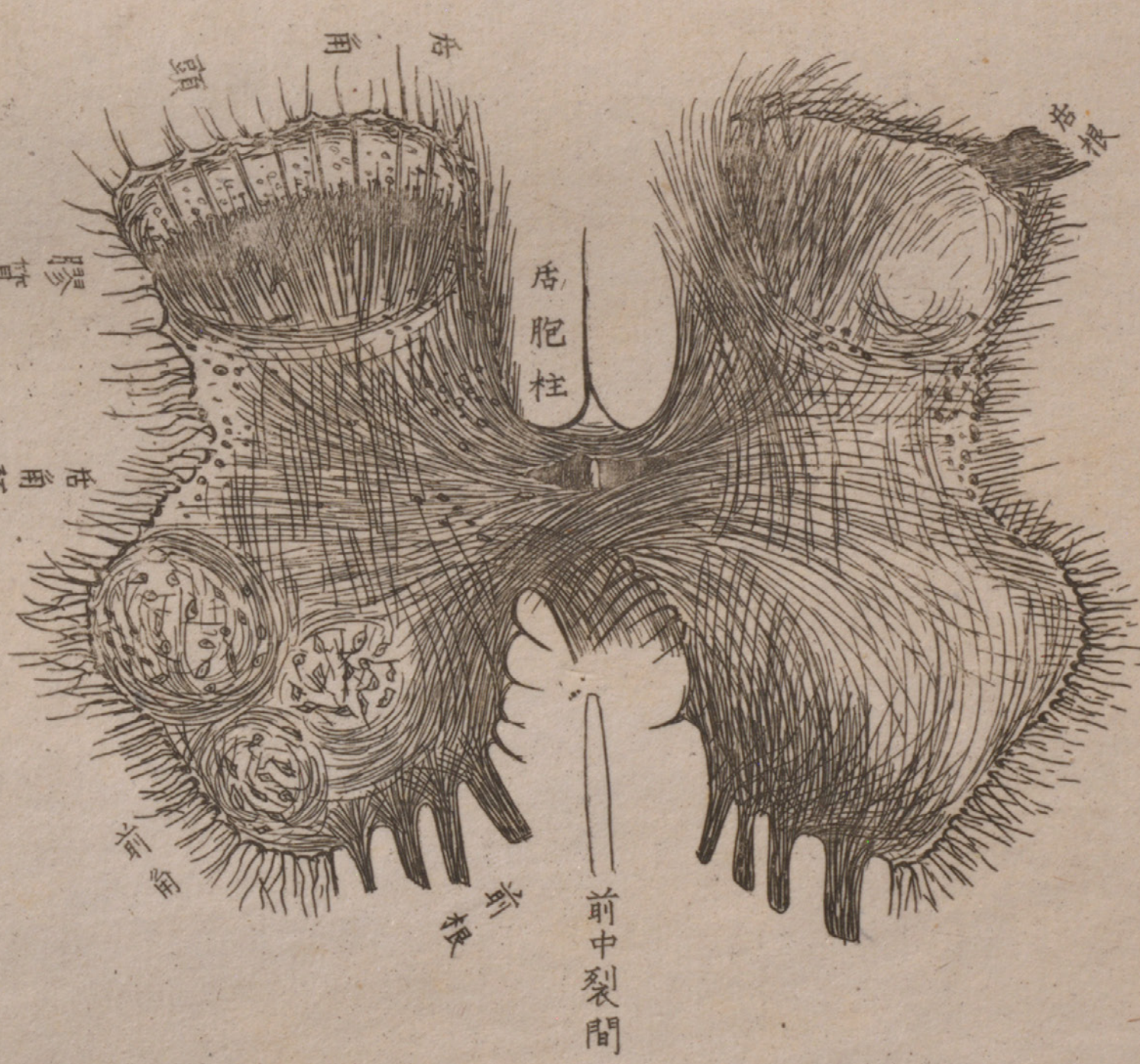


於背部之中央横断共髄之灰白質之圖 真象十三倍ノ大ヲ示ス



於腰部膨大之中央横断共髄之灰白質之圖

左ニ於テハ「セル」ノ群簇ヲ見シ右ニ於テハ纖維ノ方向ヲ顕ス是レホタ真象十三倍ノ大ナリ

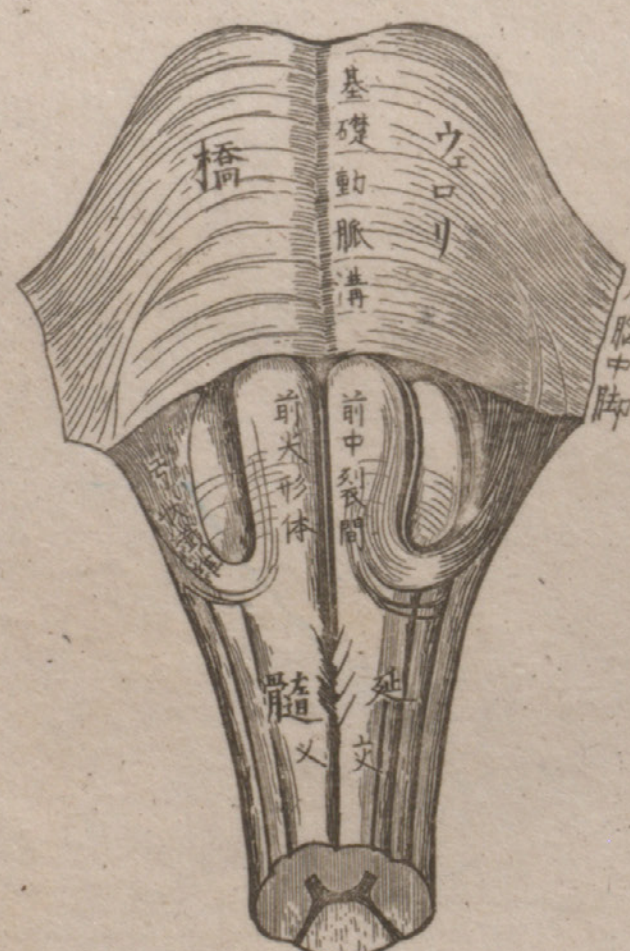


於腰部膨大之中央縦断其髄之白及灰白質之圖

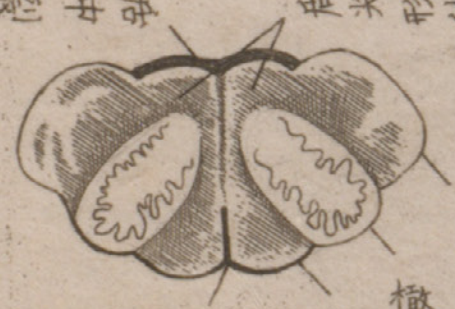
真象十四倍ノ大ヲ示ス



延髄及橋之前面之圖



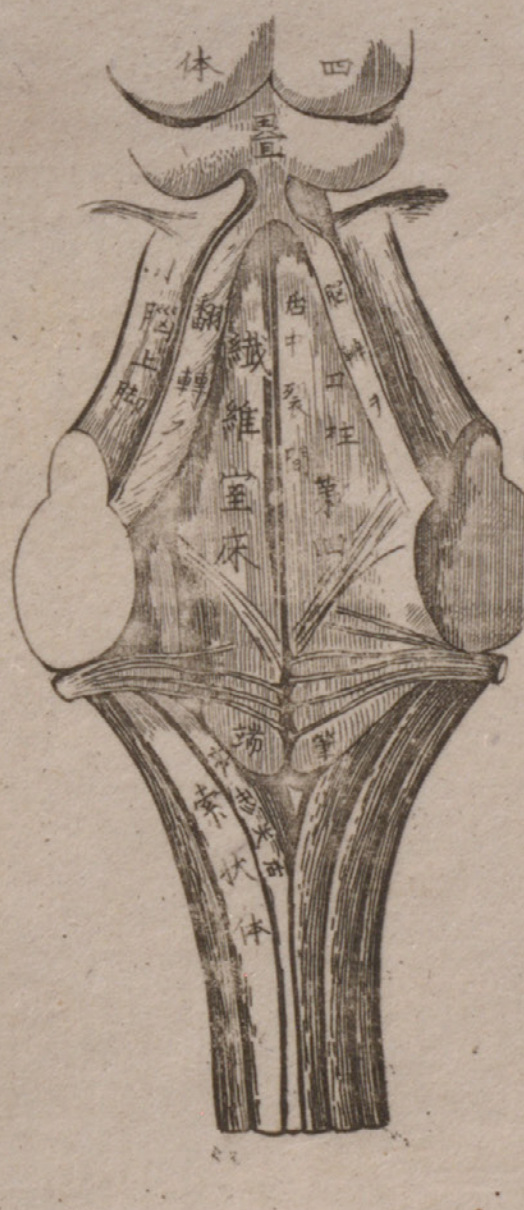
横断延髄之圖



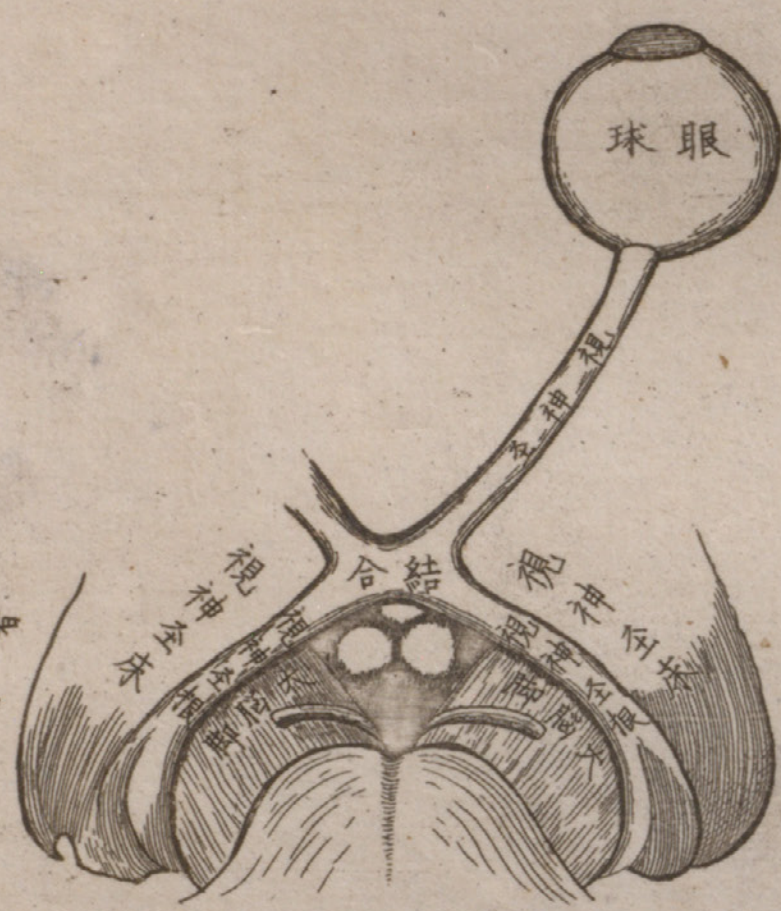
延髓之諸柱且其関係於大小脳之圖



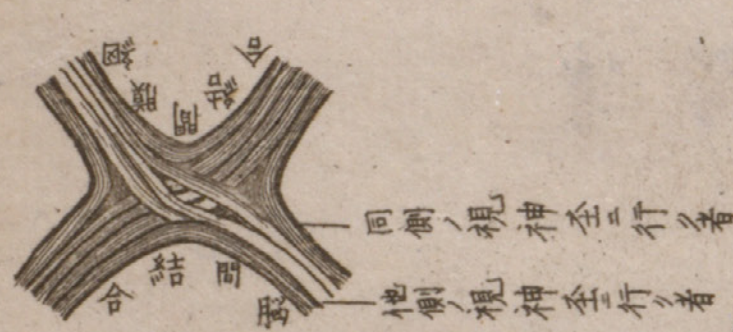
延髓后面之圖



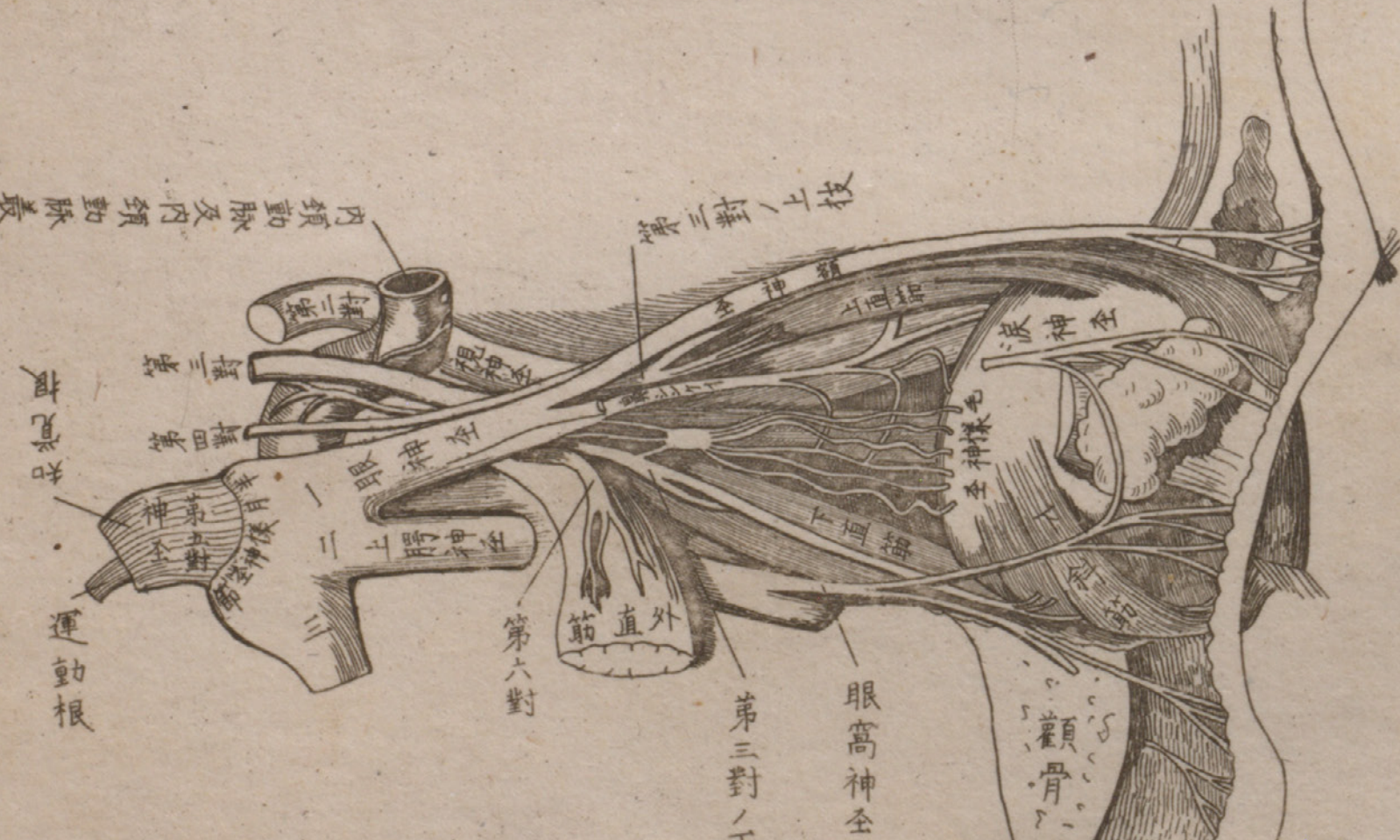
視神圣及視神圣根之圖

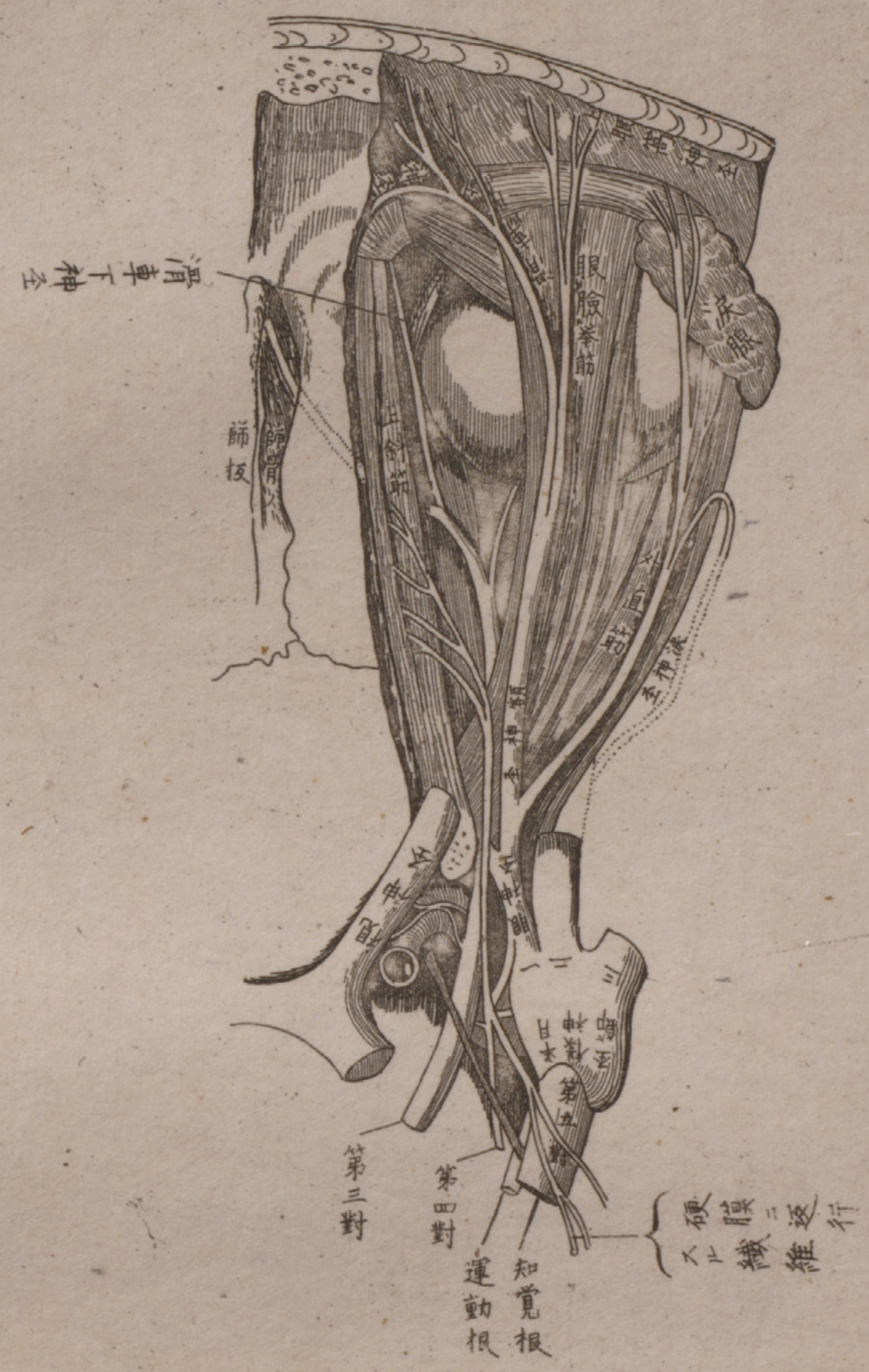


視神圣結合之纖維方向之圖

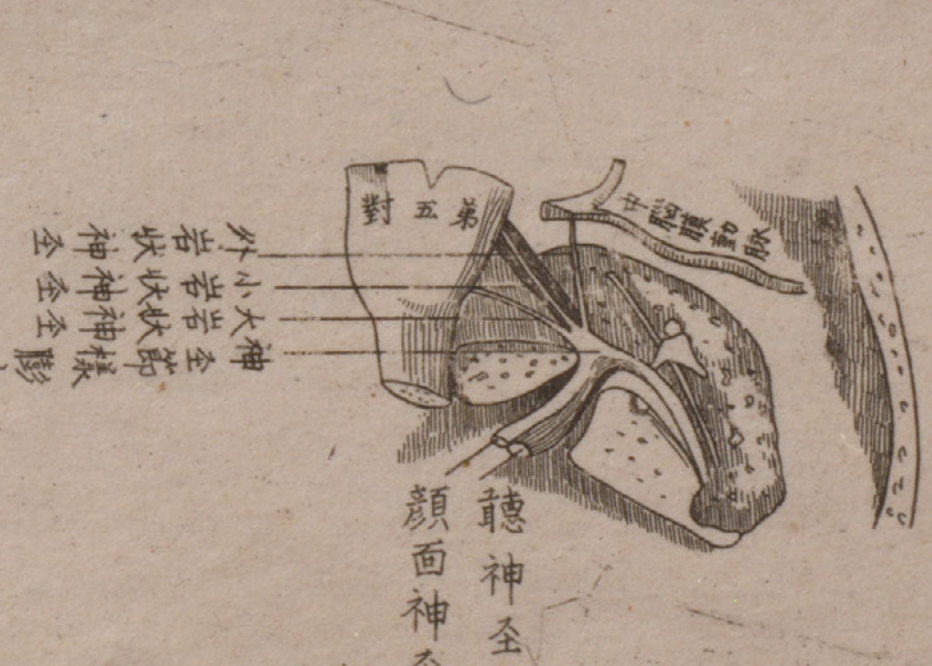


自側面見眼窩之諸神経及眼神圣節之圖





自上面見眼窩之諸神経之圖

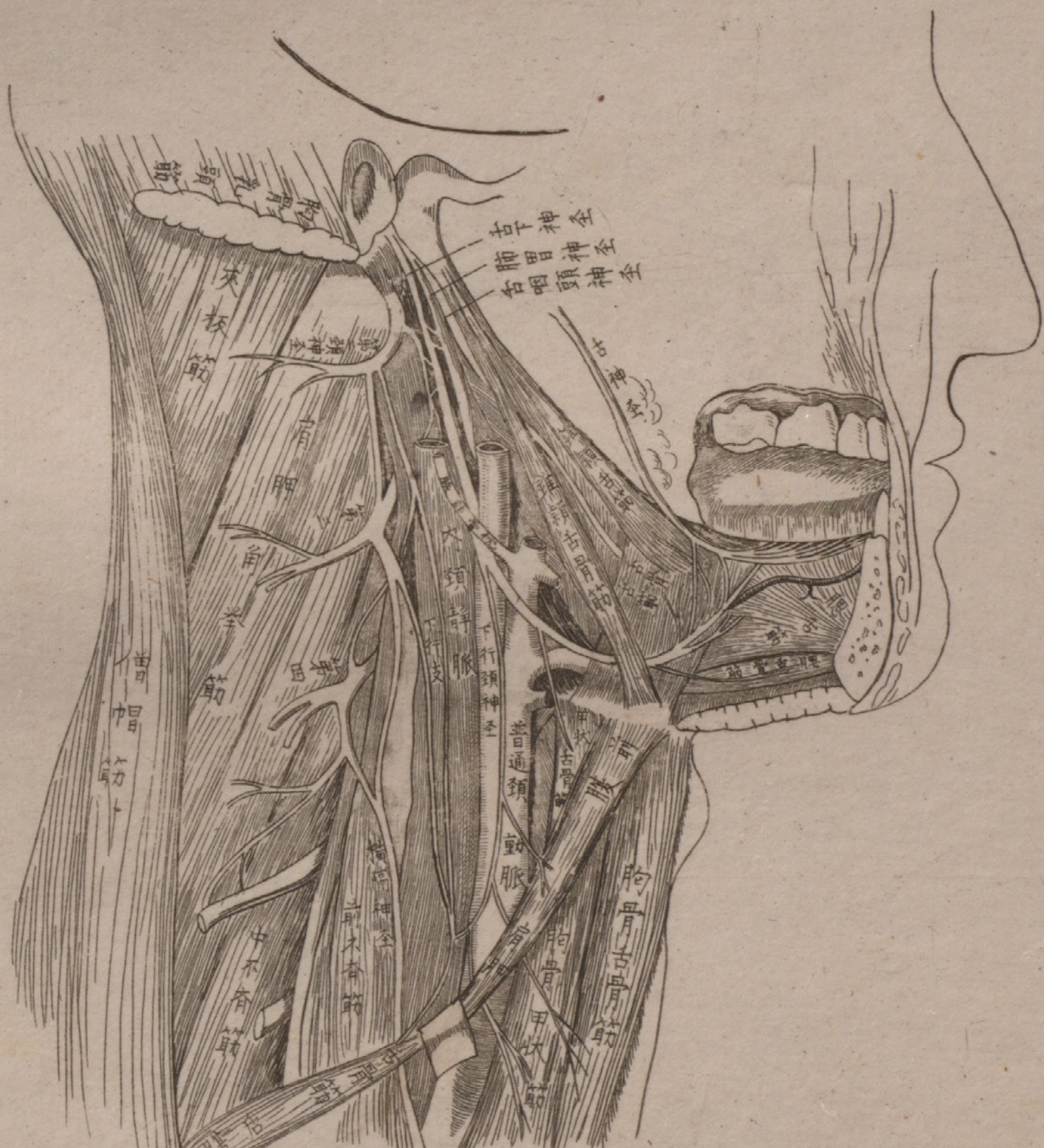


顔面神経之顳顬骨内之行路及其関係之圖

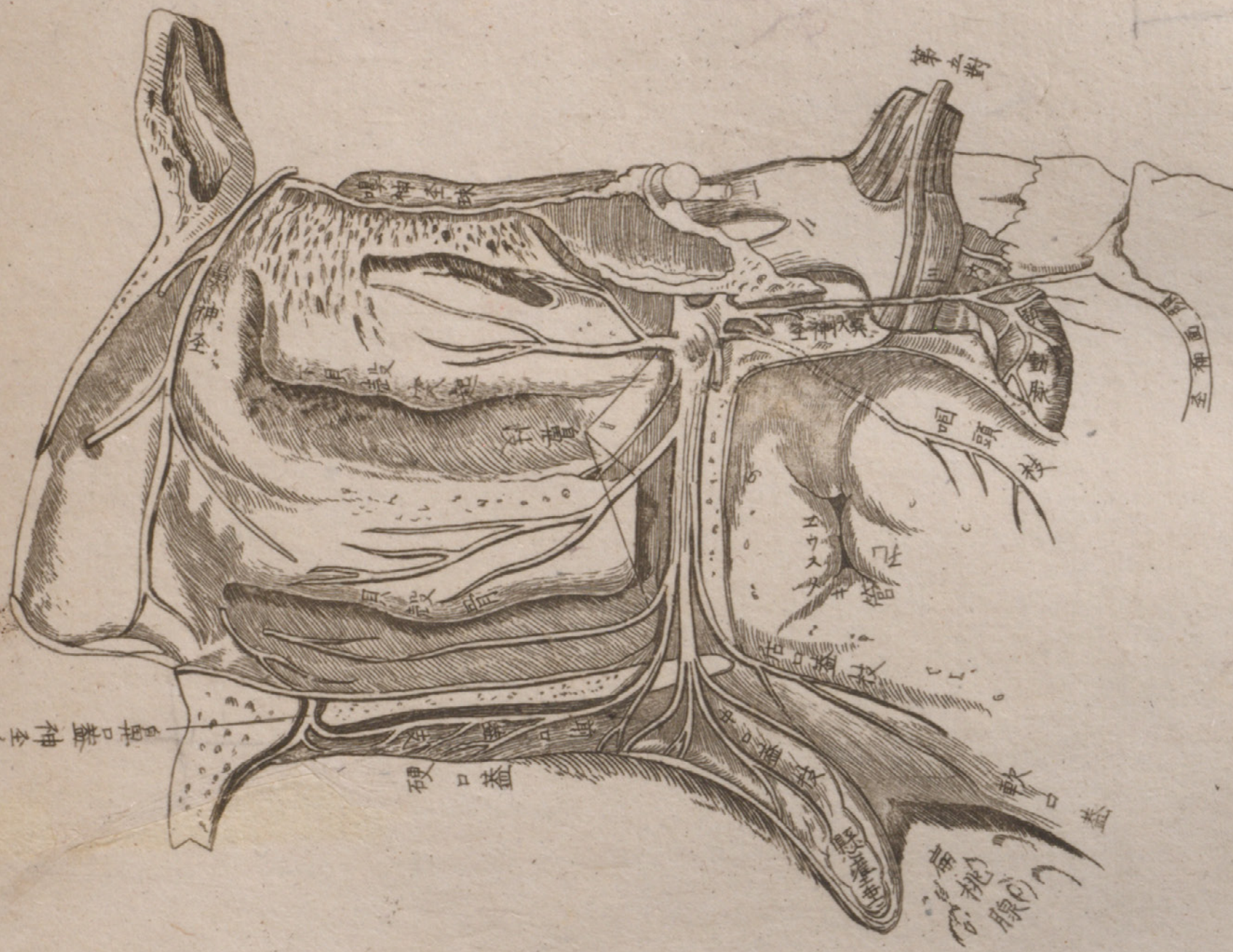
頭皮顔面及頸側之諸神経之圖



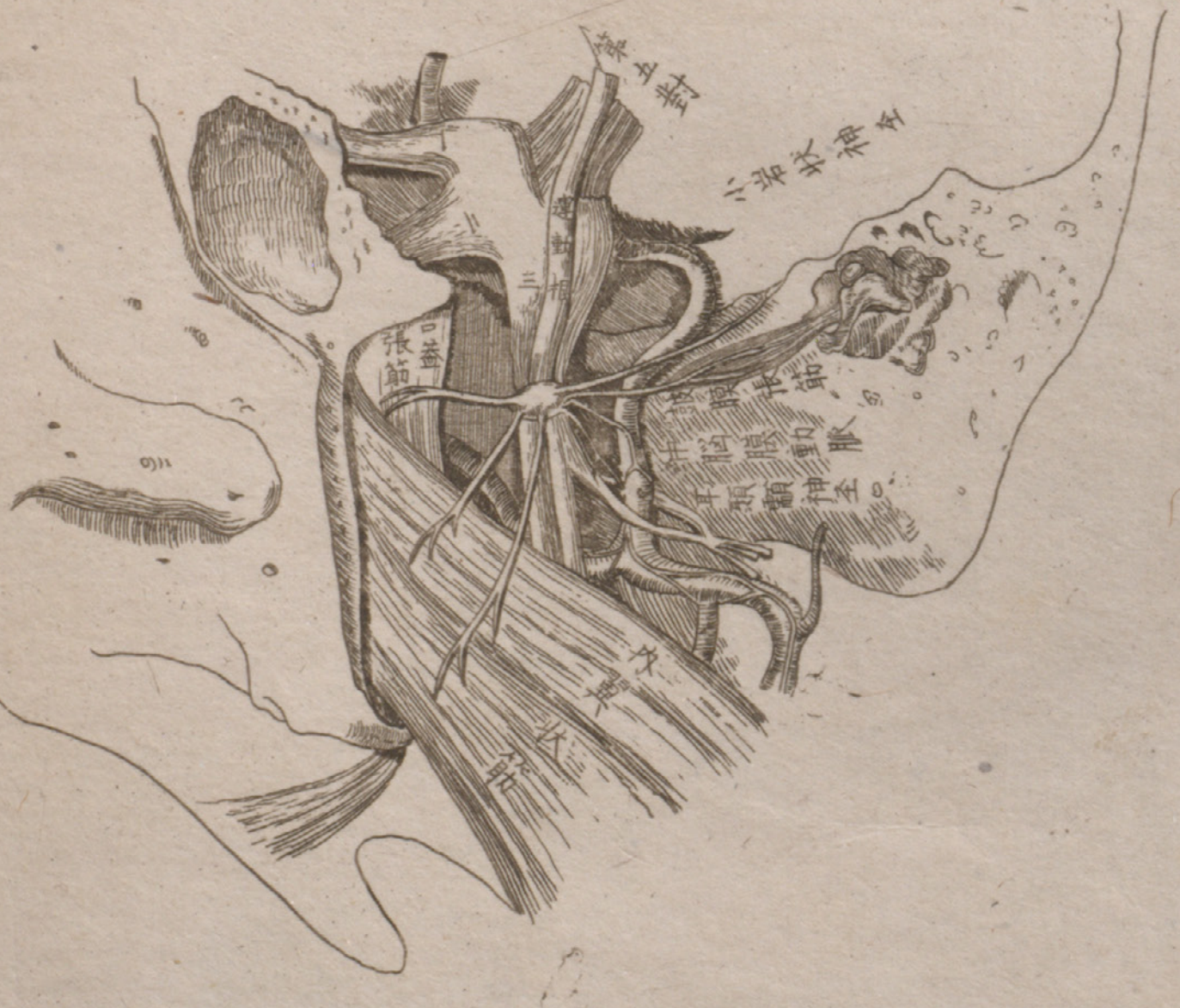
舌下神経頸神経蘂及其枝別之圖



蝴蝶口蓋神経節及其枝別之圖



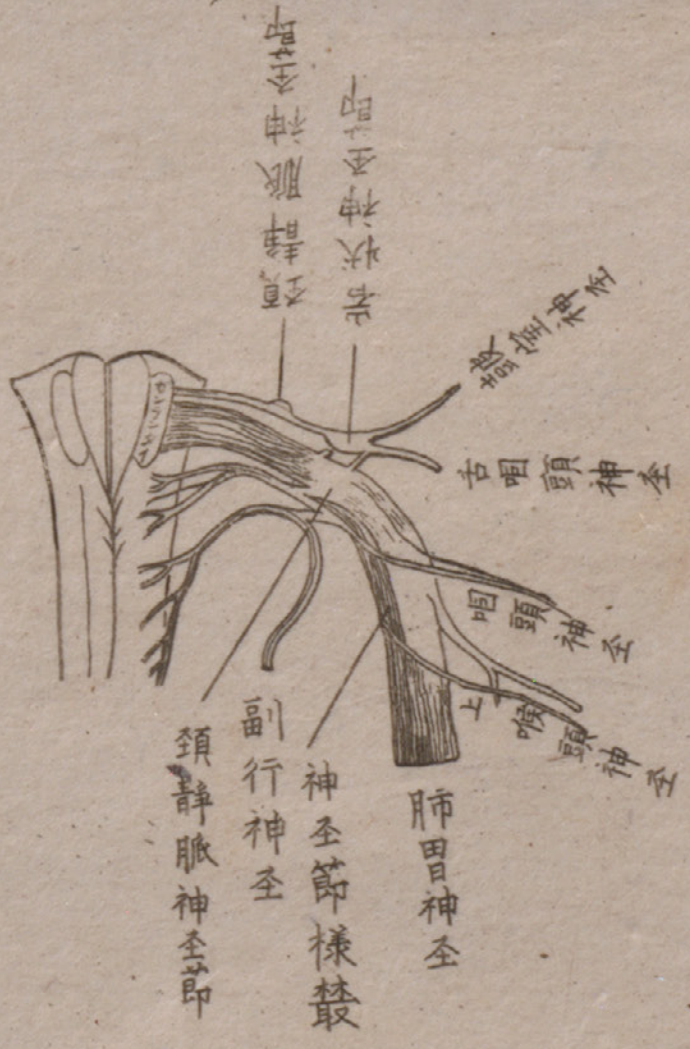
耳神経節及其枝別之圖



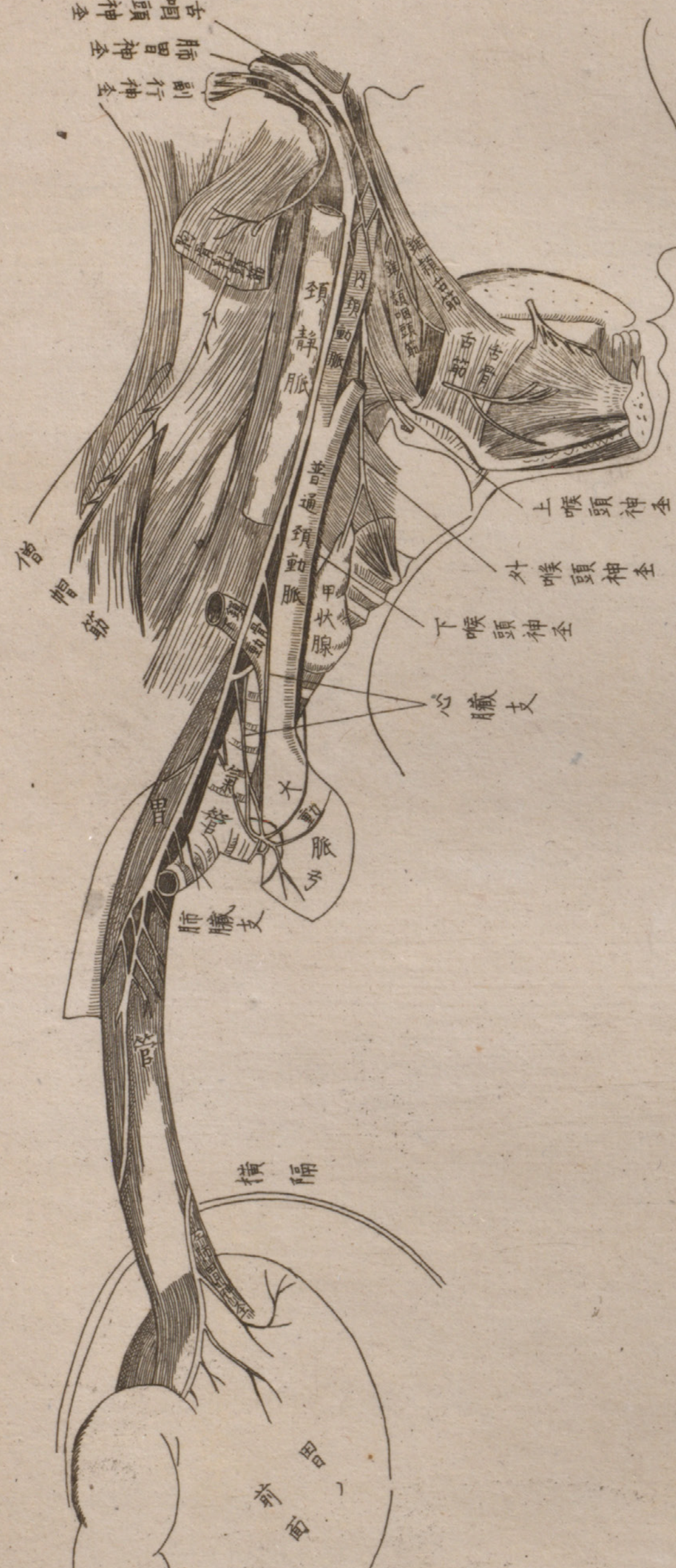
第五對神経之第二第三枝之分布及腭下神経節之圖



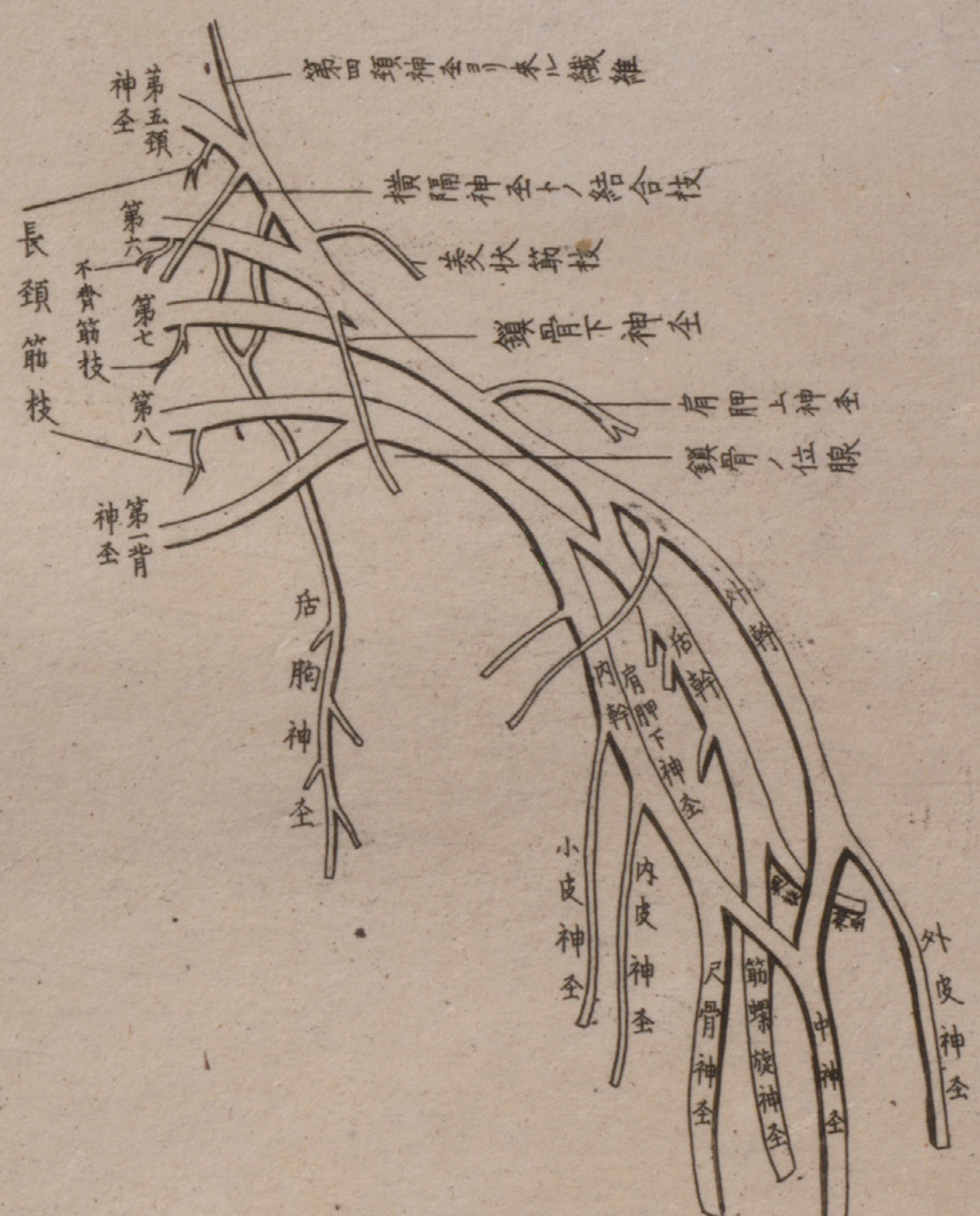
第九對第十對第十一對神経及其起源其神経節其結合之圖



第十對神経之行路及分布之圖



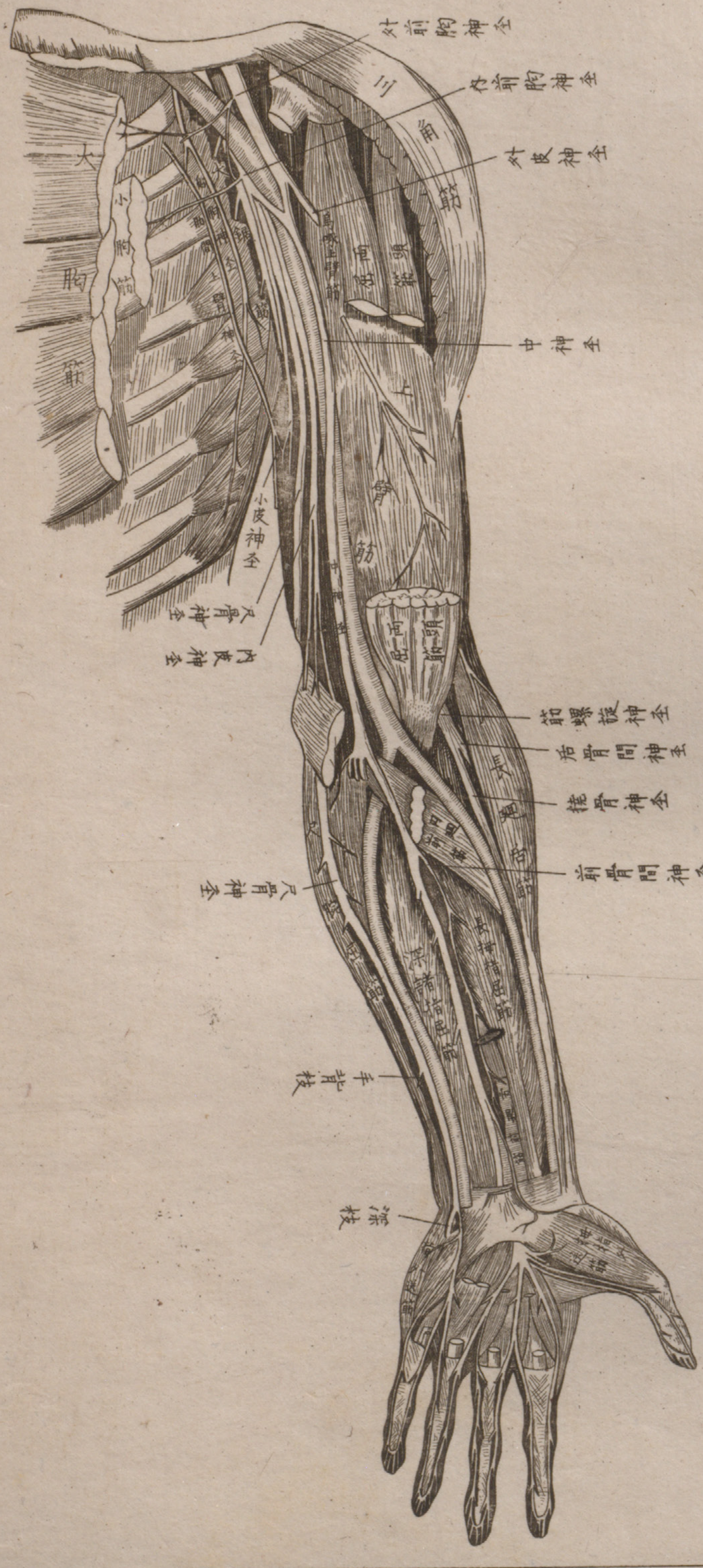
上臂叢之圖



右手前面之皮神圣之圖



左手前面之諸神経之圖


外前胸神経
内前胸神経
外皮神経
中神経
小皮神経
尺骨神経
内皮神経
前螺旋神経
后骨間神経
橈骨神経
前骨間神経
尺骨神経
手背枝
深枝

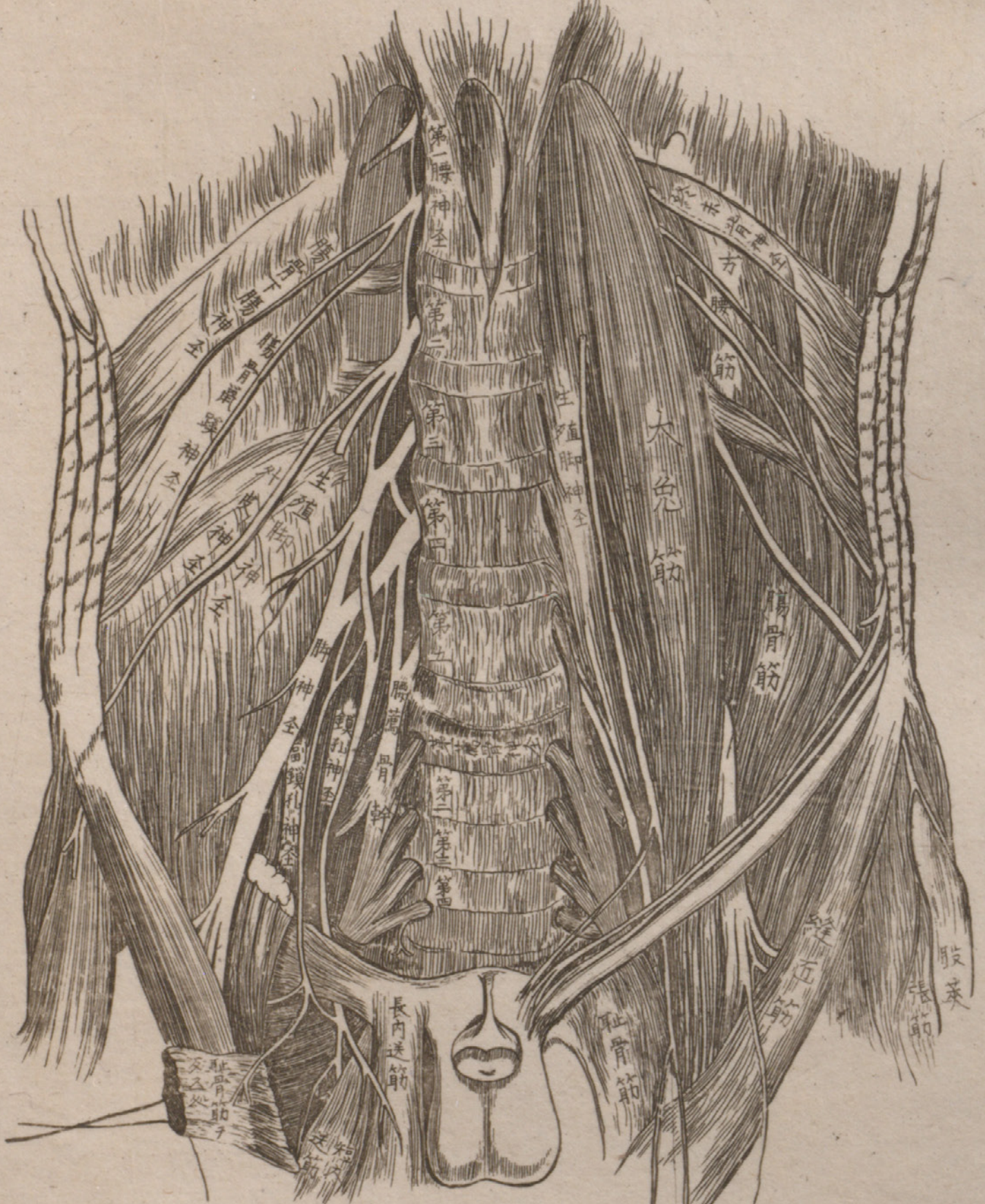
右手後面之皮神経之圖

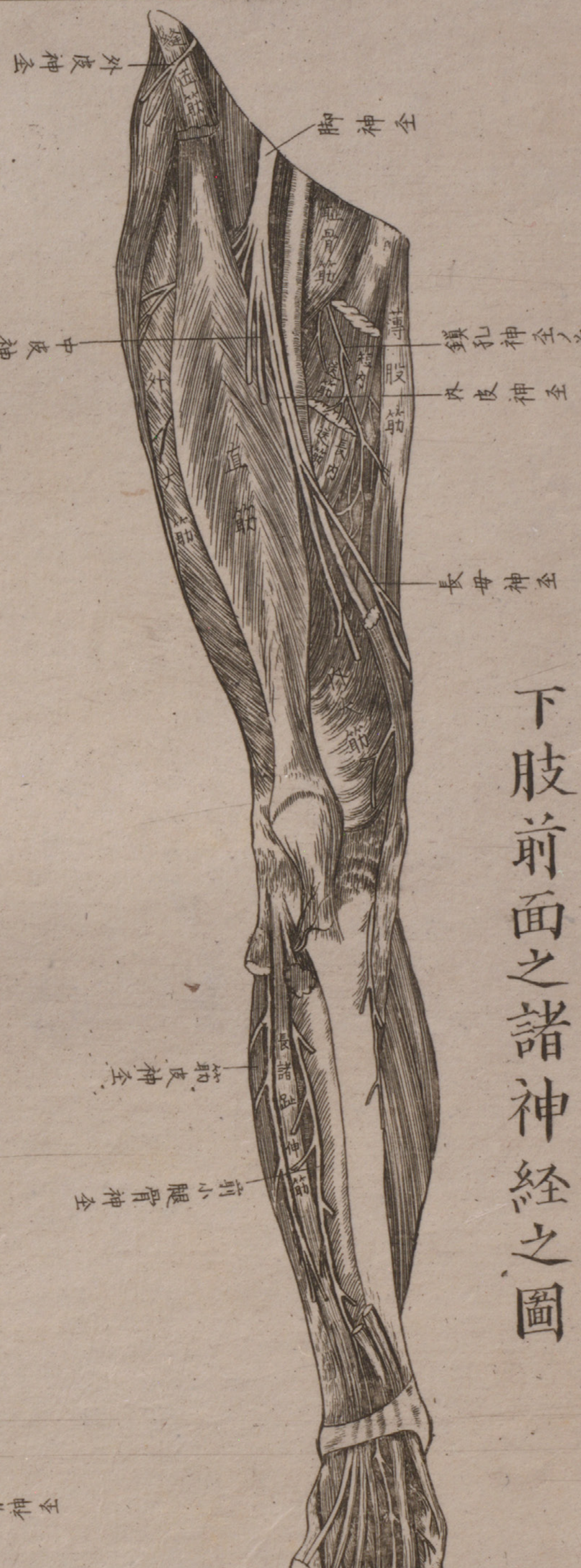


肩胛上神経廻旋神経及筋螺旋神経之圖

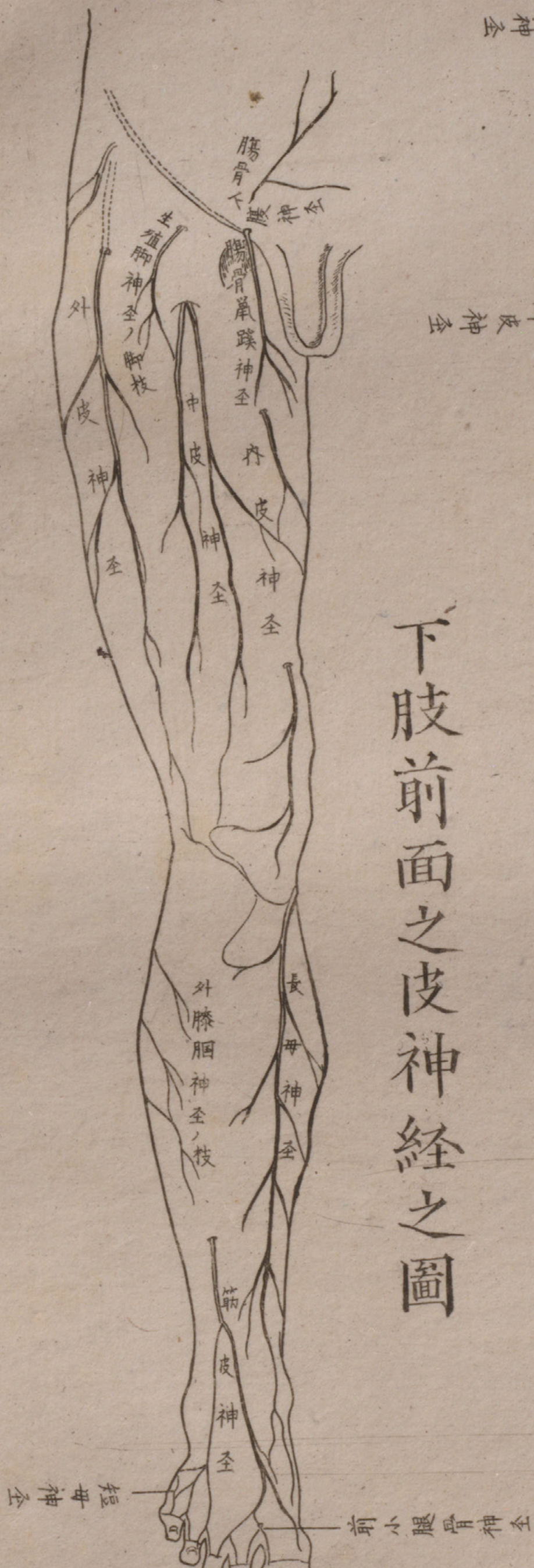


腰神経叢及其枝別之圖


第一腰神経
第二
第三
第四
第五
腸骨下腹神経
腸骨鼠蹊神経
外皮神経
生殖脚神経
脚神経
腰薦骨幹
閉鎖孔神経
副閉鎖孔神経
第一
第二
第三
大腰筋
方腰筋
腸骨筋
縫匠筋
股張筋
恥骨筋
長内迯筋

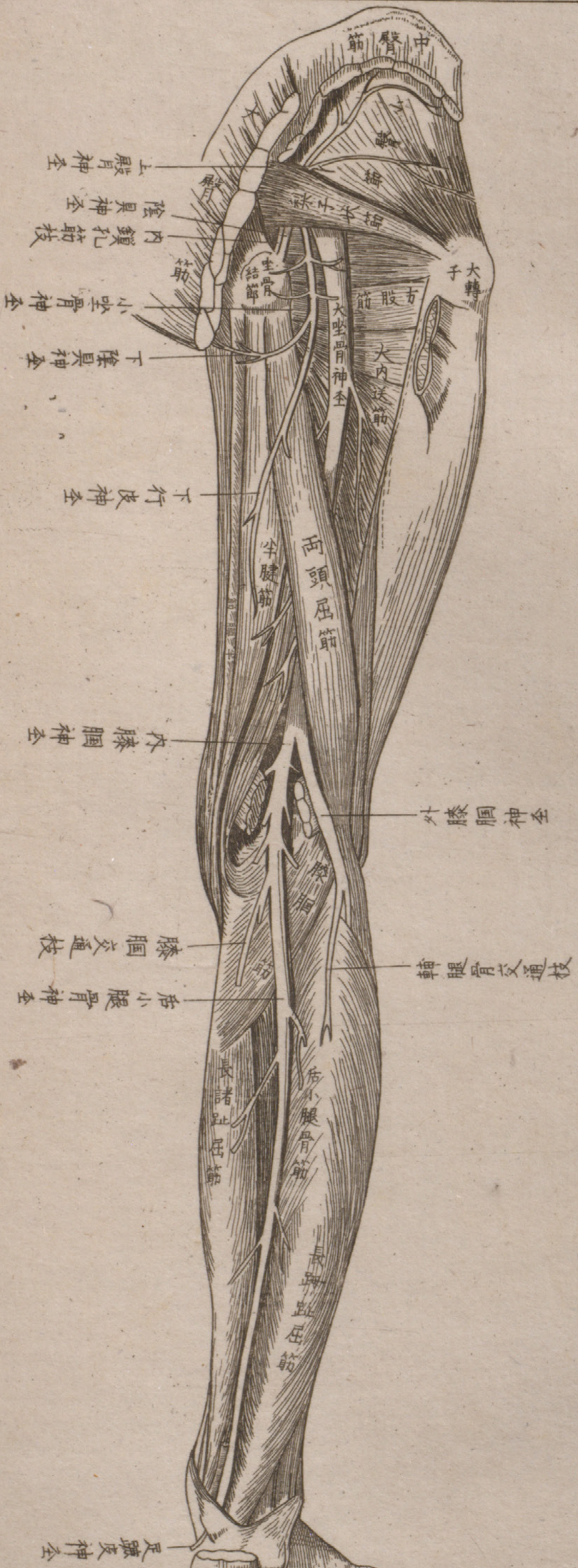


下肢前面之諸神経之圖



下肢前面之皮神経之圖

下肢后面之諸神経之圖


中臀筋
上臀神経
陰具神経
内鑽孔筋枝
坐骨結節
大轉子
方股筋
小坐骨神経
下陰具神経
大坐骨神経
下行皮神経
半腱筋
内膝膕神経
外膝膕神経
膝膕交通枝
后小腿骨神経
長諸趾屈筋
后小腿骨筋
足蹠皮神経

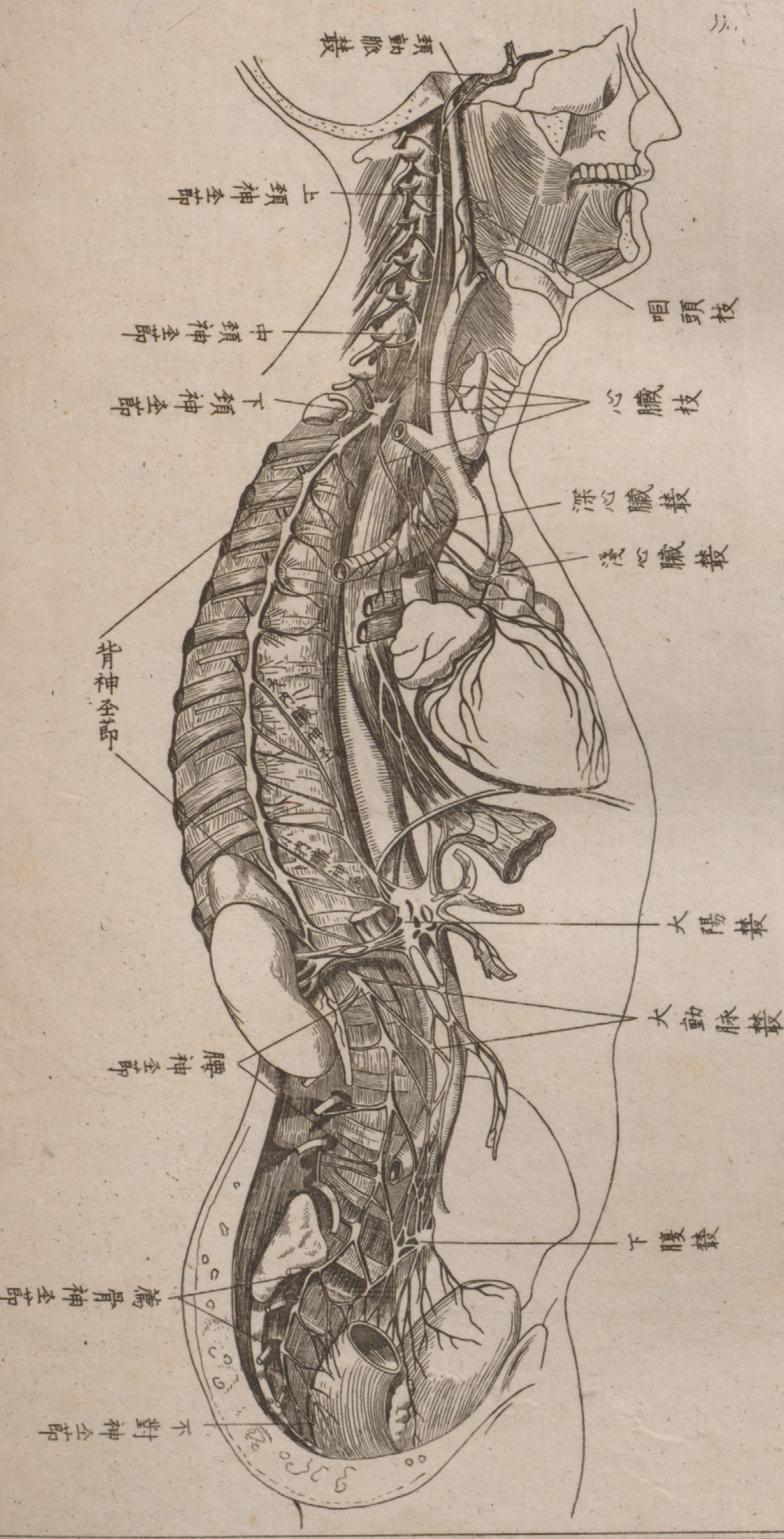
下肢后面之皮神経之圖



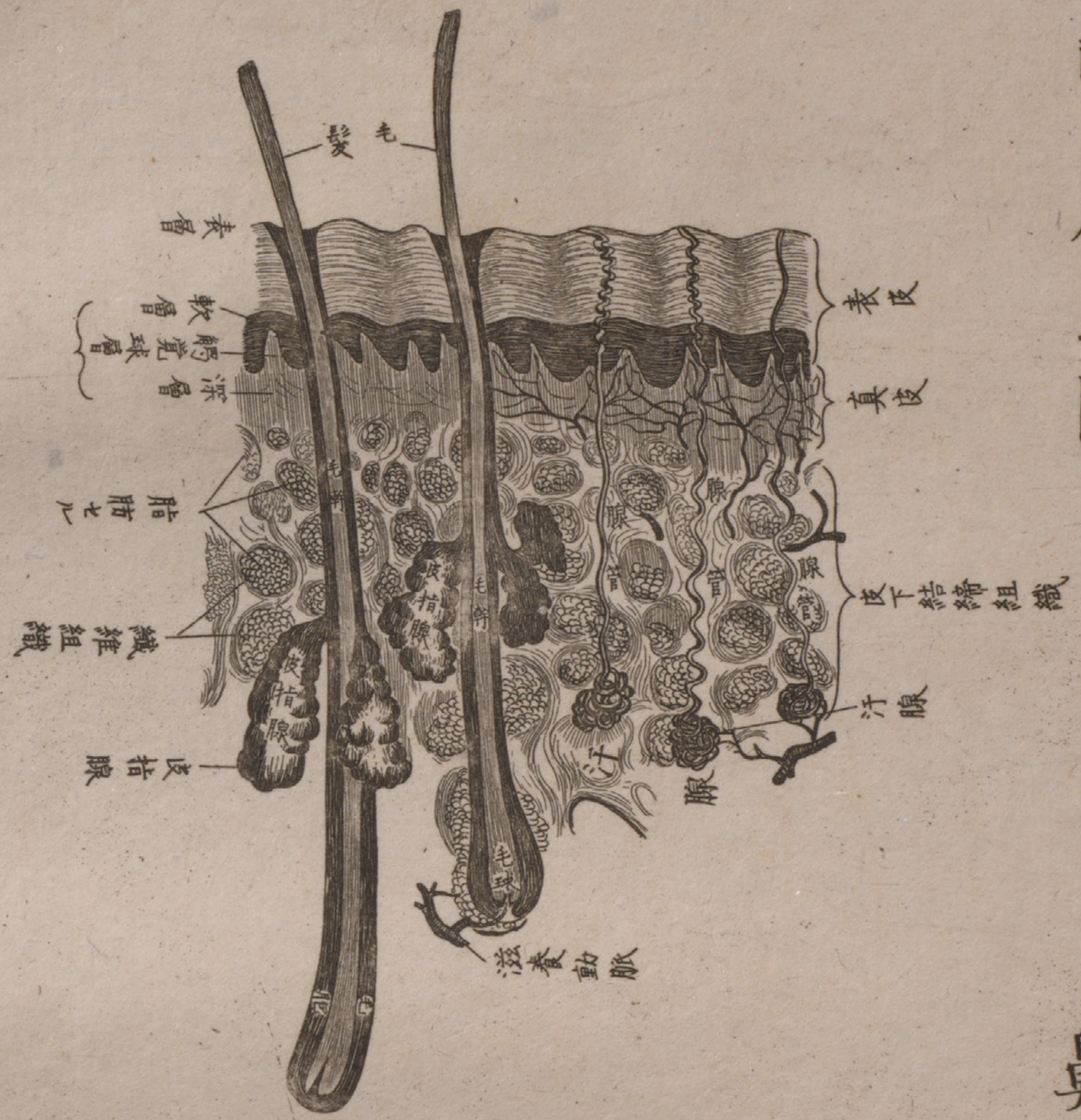
足蹠神経之圖



交感神経之圖


頸動脈枝叢
上頸神経節
中頸神経節
下頸神経節
咽頭枝
心臓枝
深心臓叢
浅心臓叢
背神経節
太陽叢
大動脈叢
腰神経節
下腹叢
薦骨神経節
不對神経節

縦断皮膚之圖

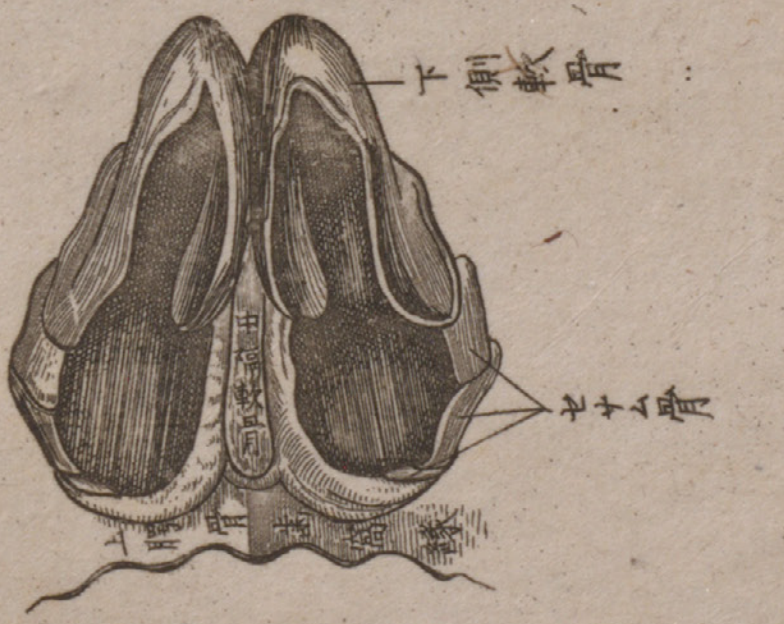


鼻軟骨之圖

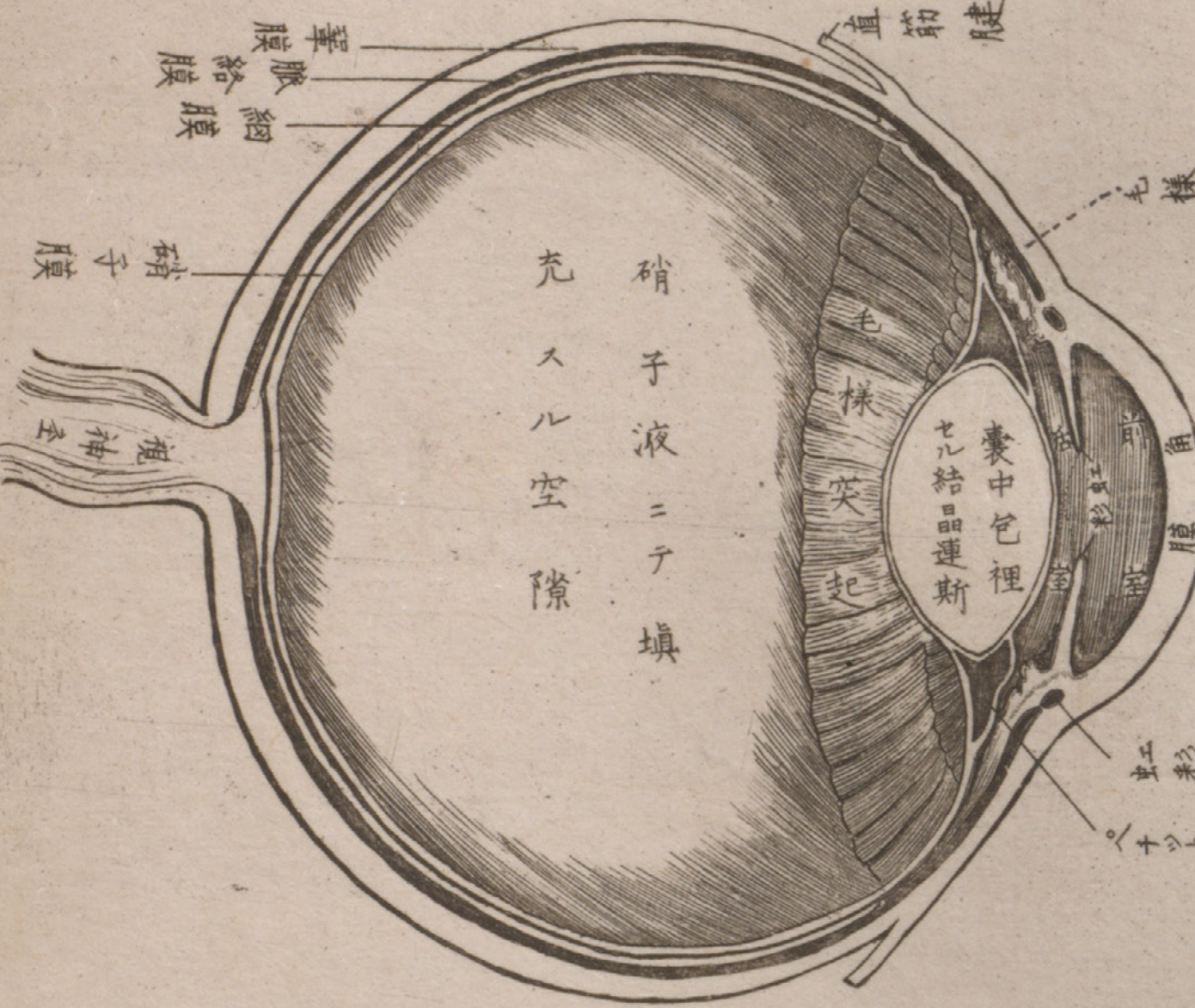
側面ヨリ見ル処



下方ヨリ見ル処



縦断眼球之圖

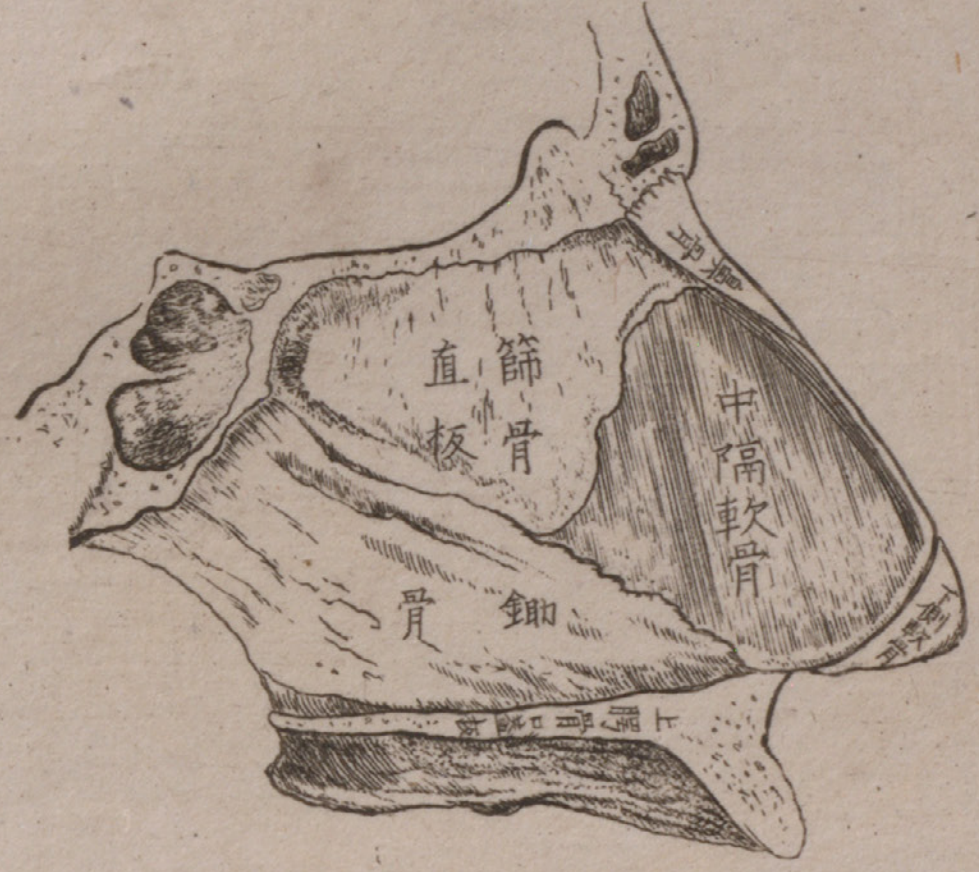


脈絡膜及虹彩之圖



鼻骨及中隔軟骨之圖

右側ヨリ見ル

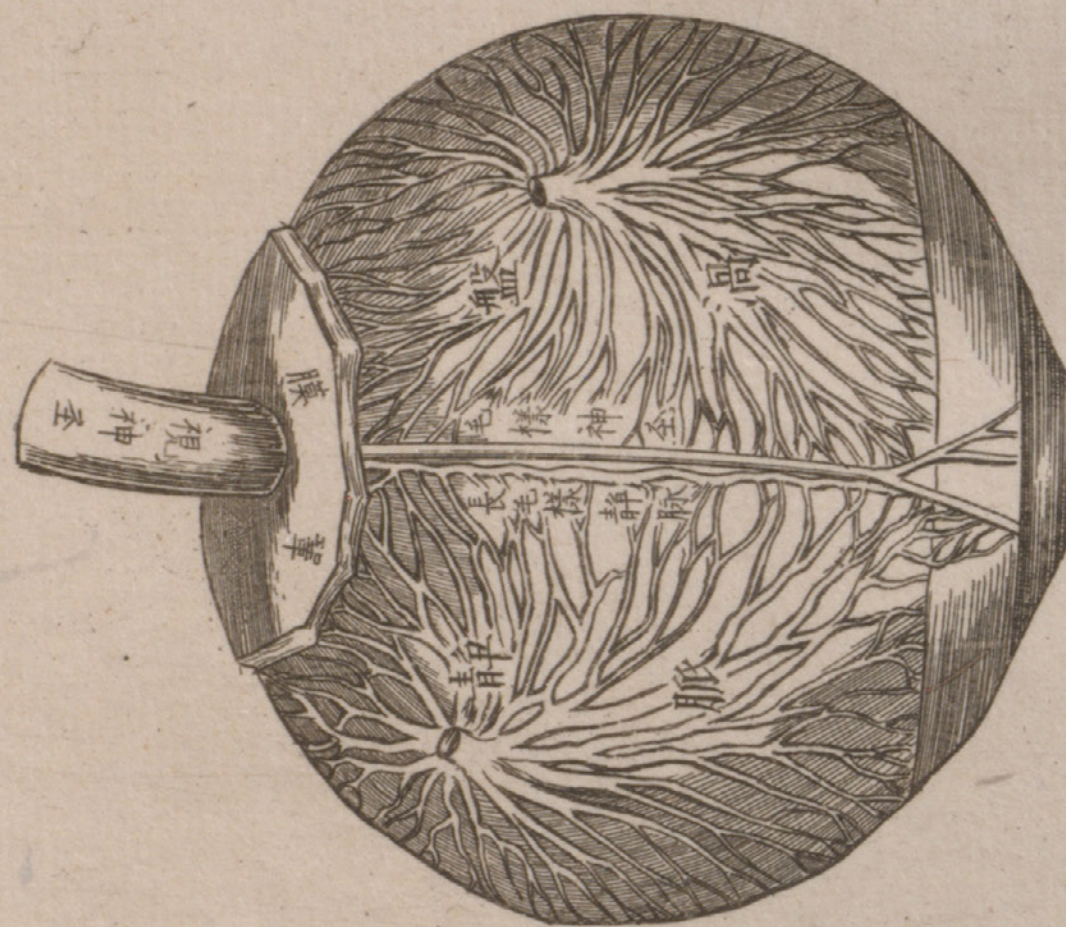


鼻中隔之神経之圖

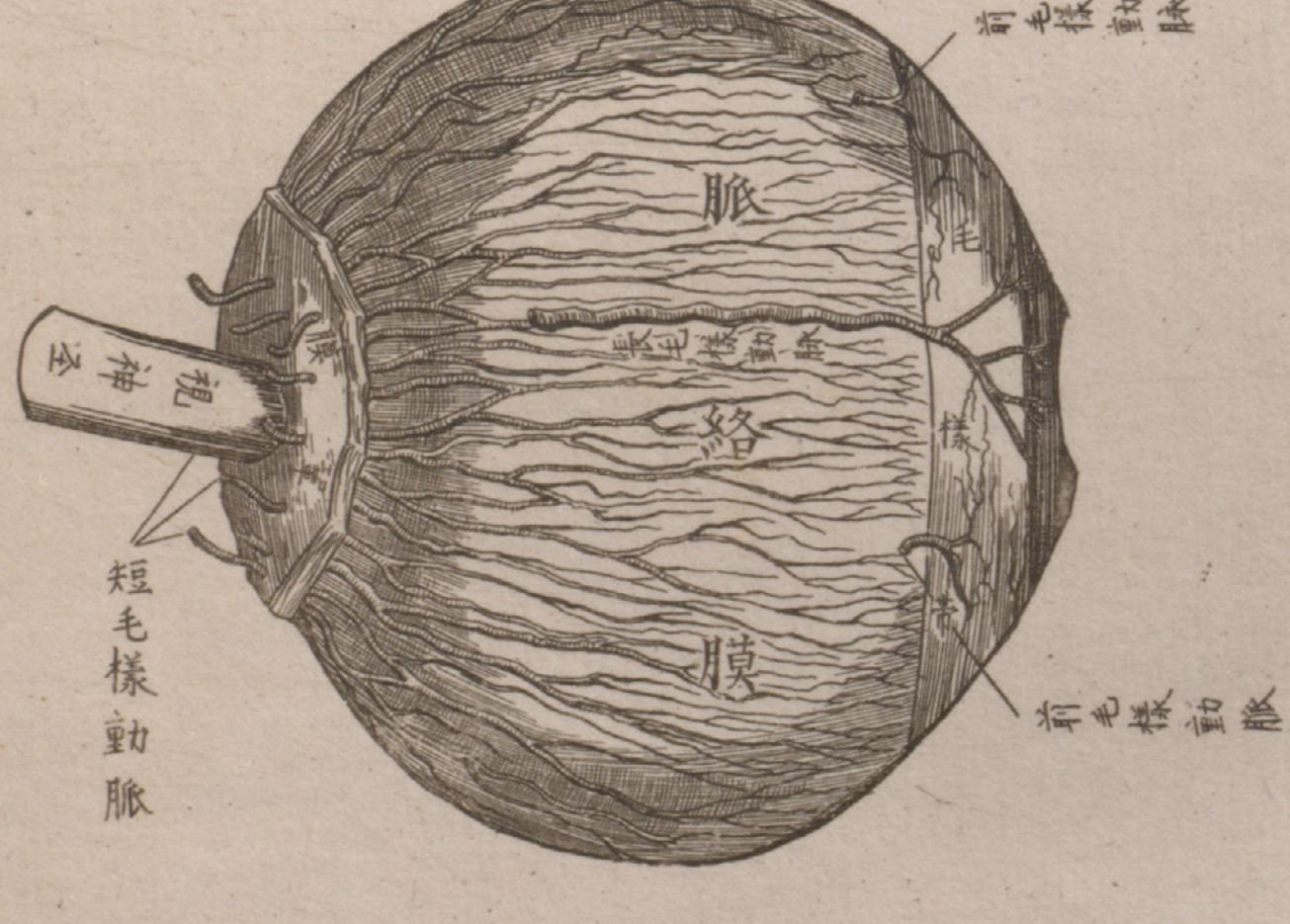
右側ヨリ見ル



脈絡膜靜脈之圖

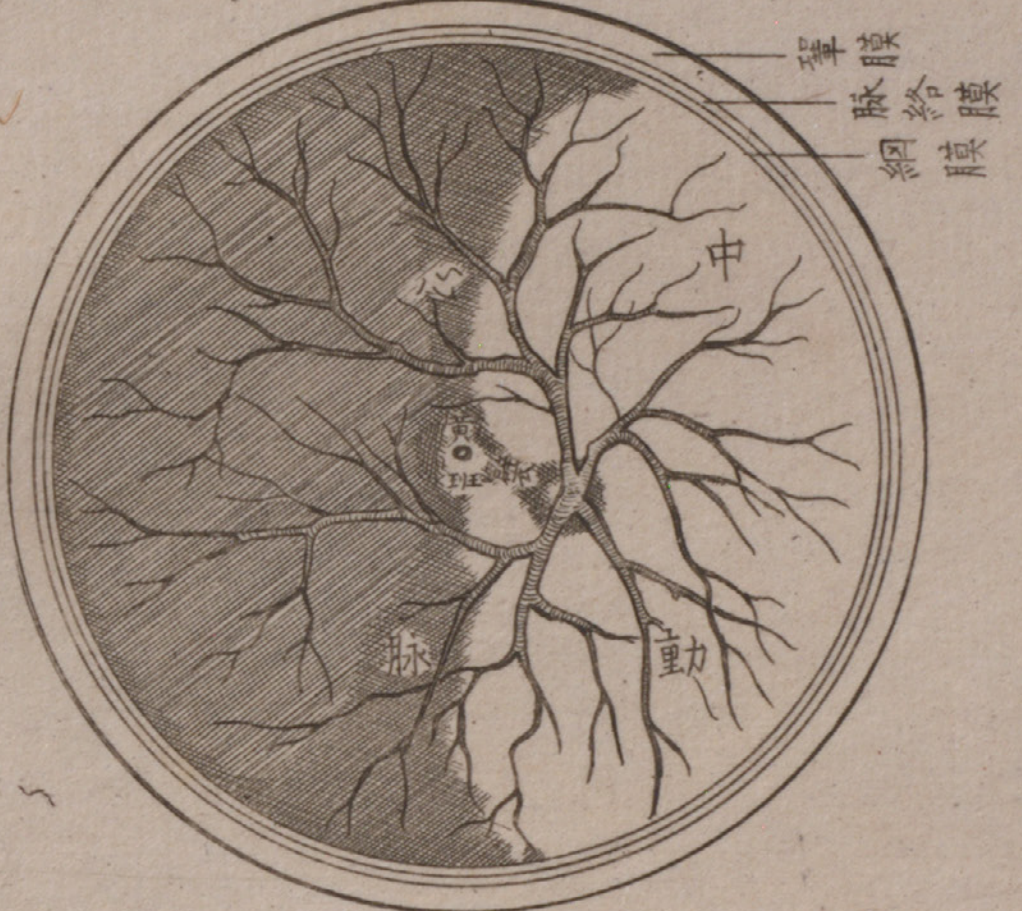


脉絡脈及虹彩動脉之圖



網膜之中心動脉及黄斑之圖

前方半球ヲ除キ示ス



結晶連斯之圖

硬固ニシ分断スルヲ示ス



眼瞼腺之圖

眼瞼ノ內面ヨリ見ルヲ示ス



淚涕機器之圖

右側



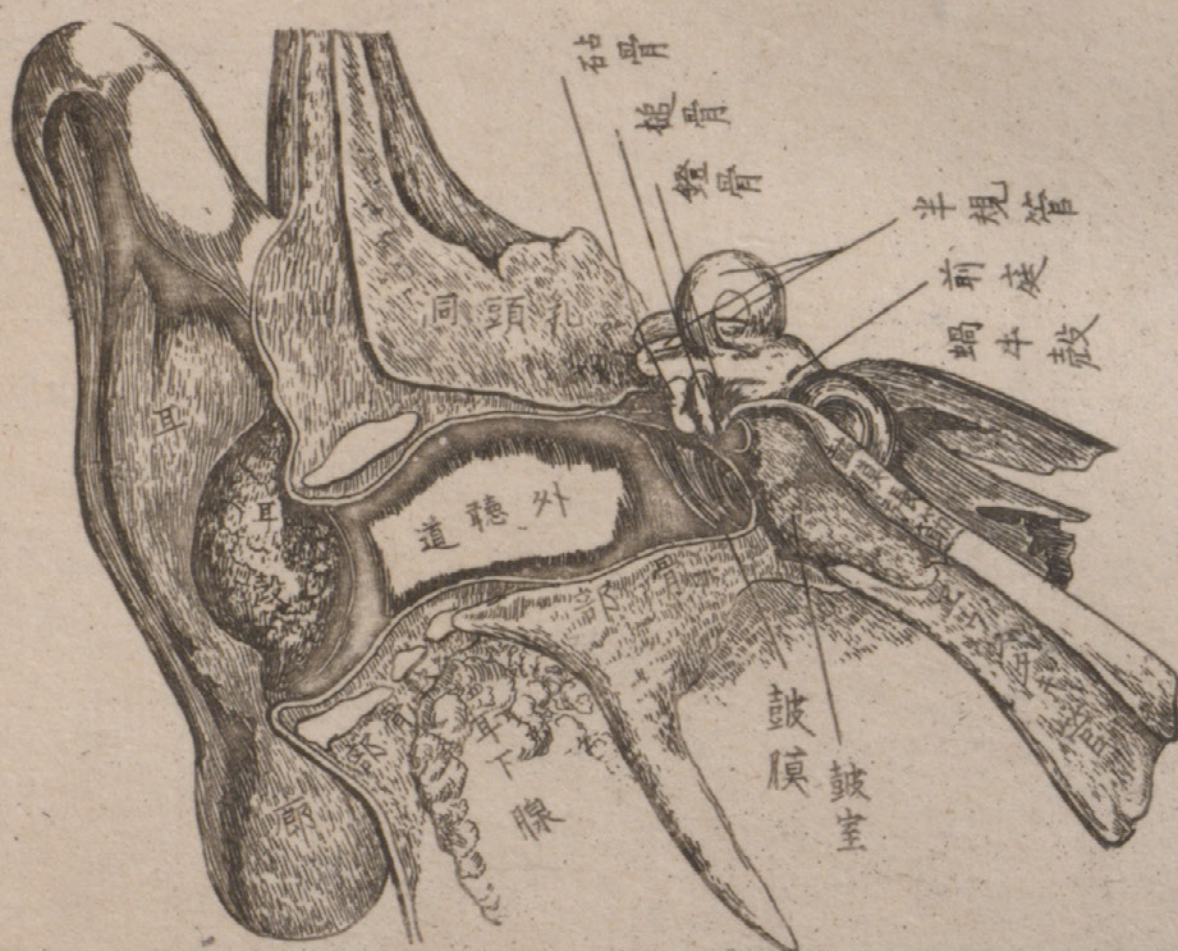
耳廓外面之圖



耳廓筋之圖



聽具前面之圖 右側



鼓室內壁之圖



耳小骨之圖 外側ヨリ見ルヲ示ス



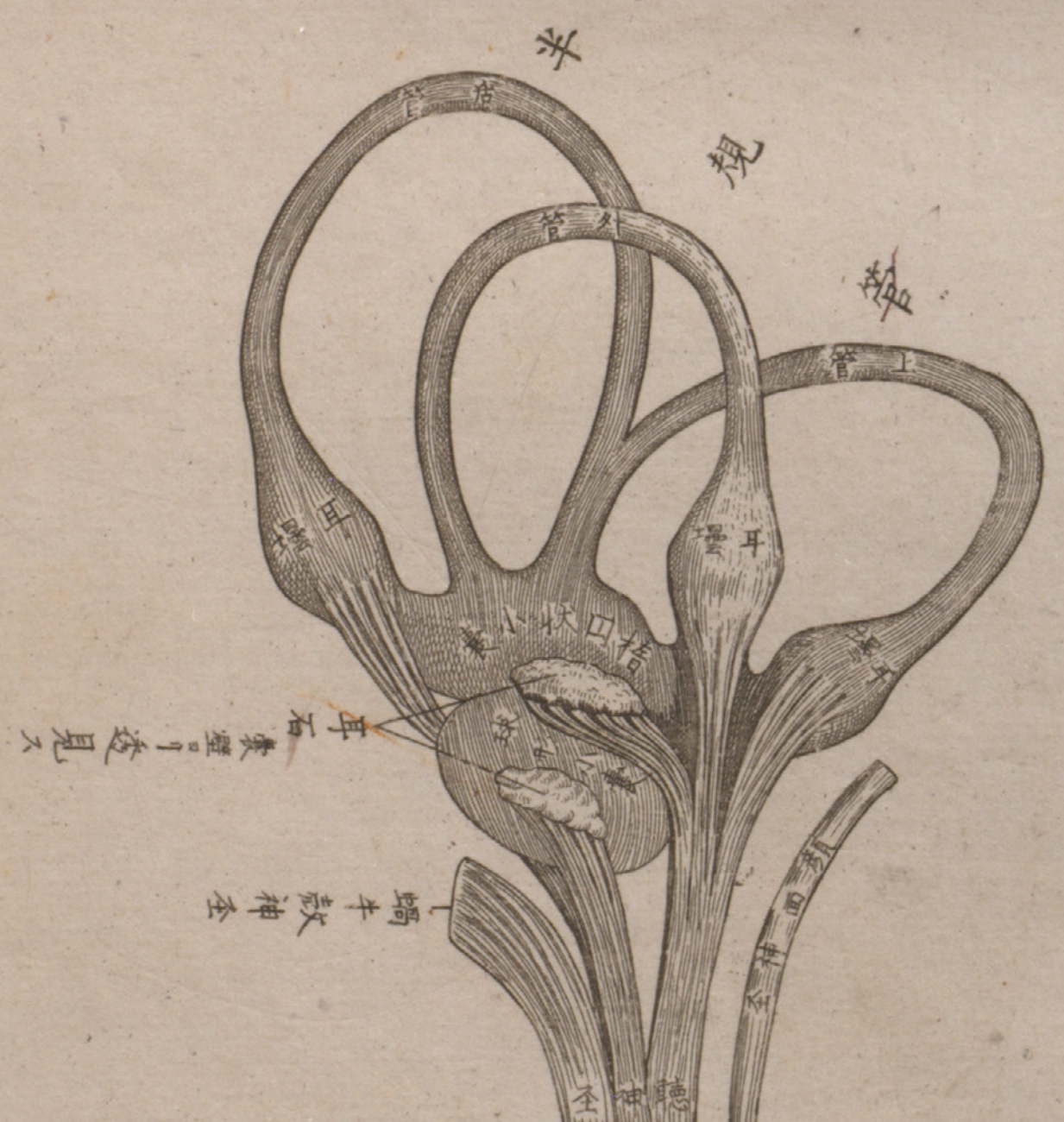
截開骨質迷路之圖



截開蝸牛殼之圖

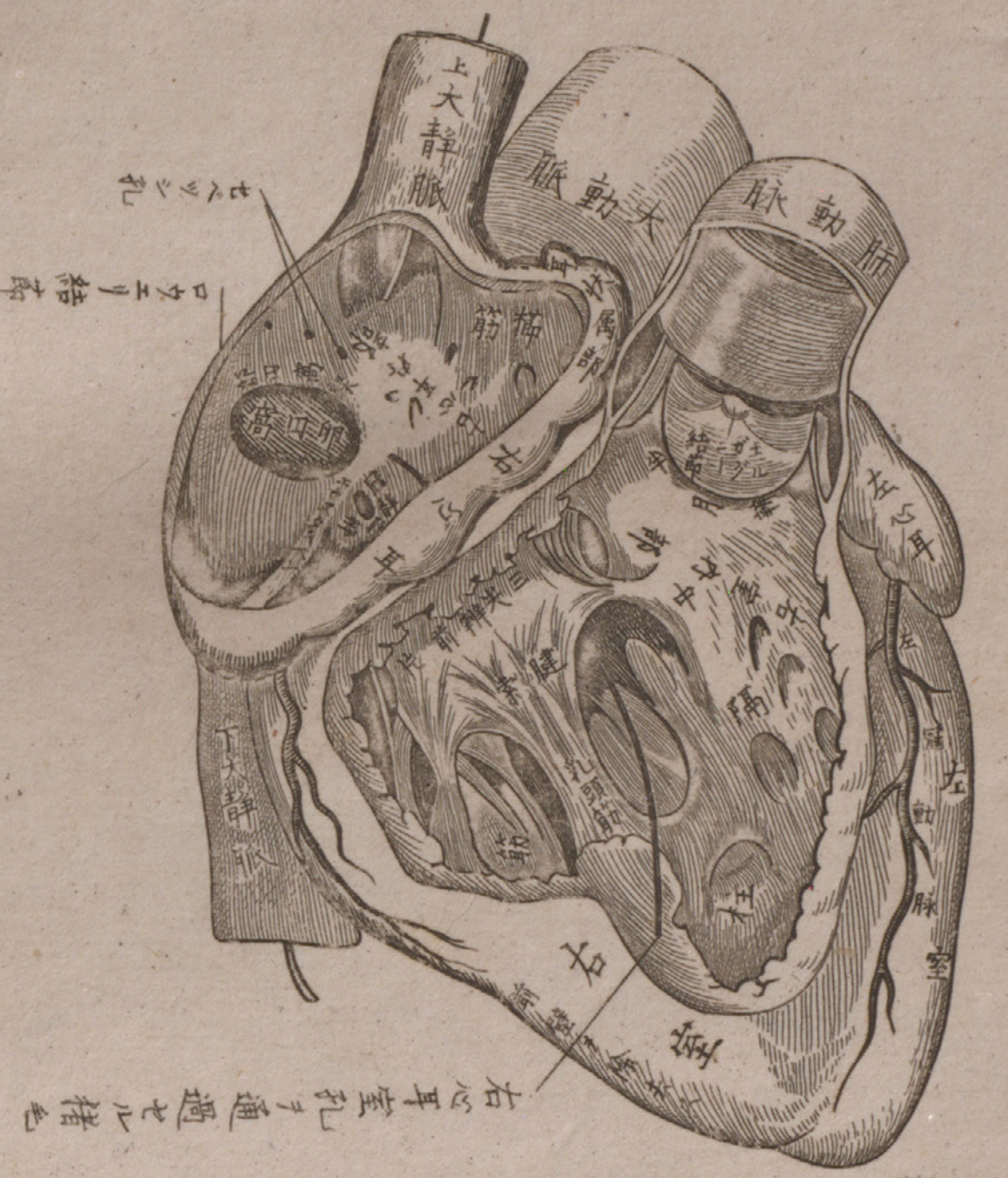


剥離膜質迷路之圖



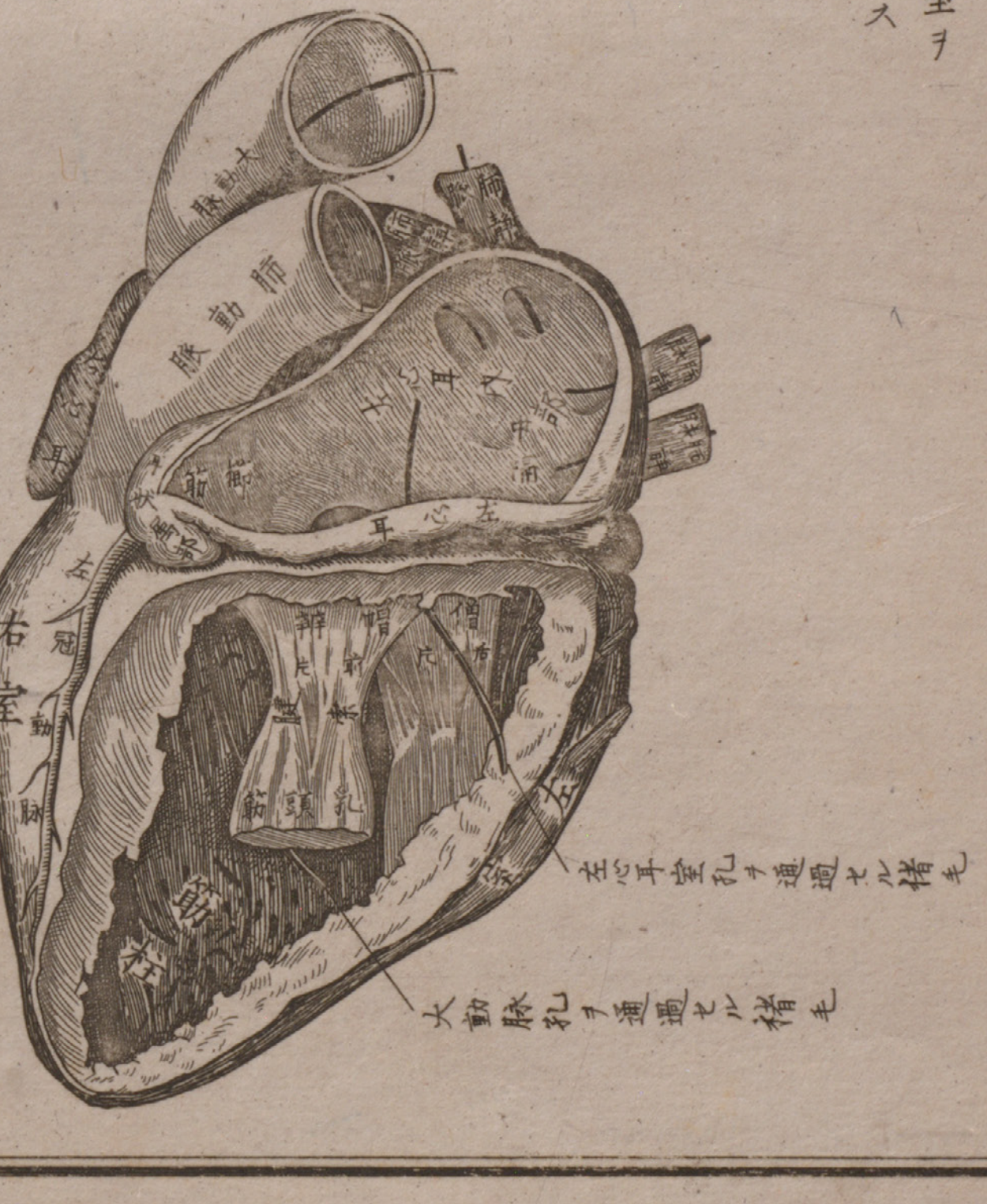
截開右心耳及右室之圖

其前壁ヲ除キ示ス

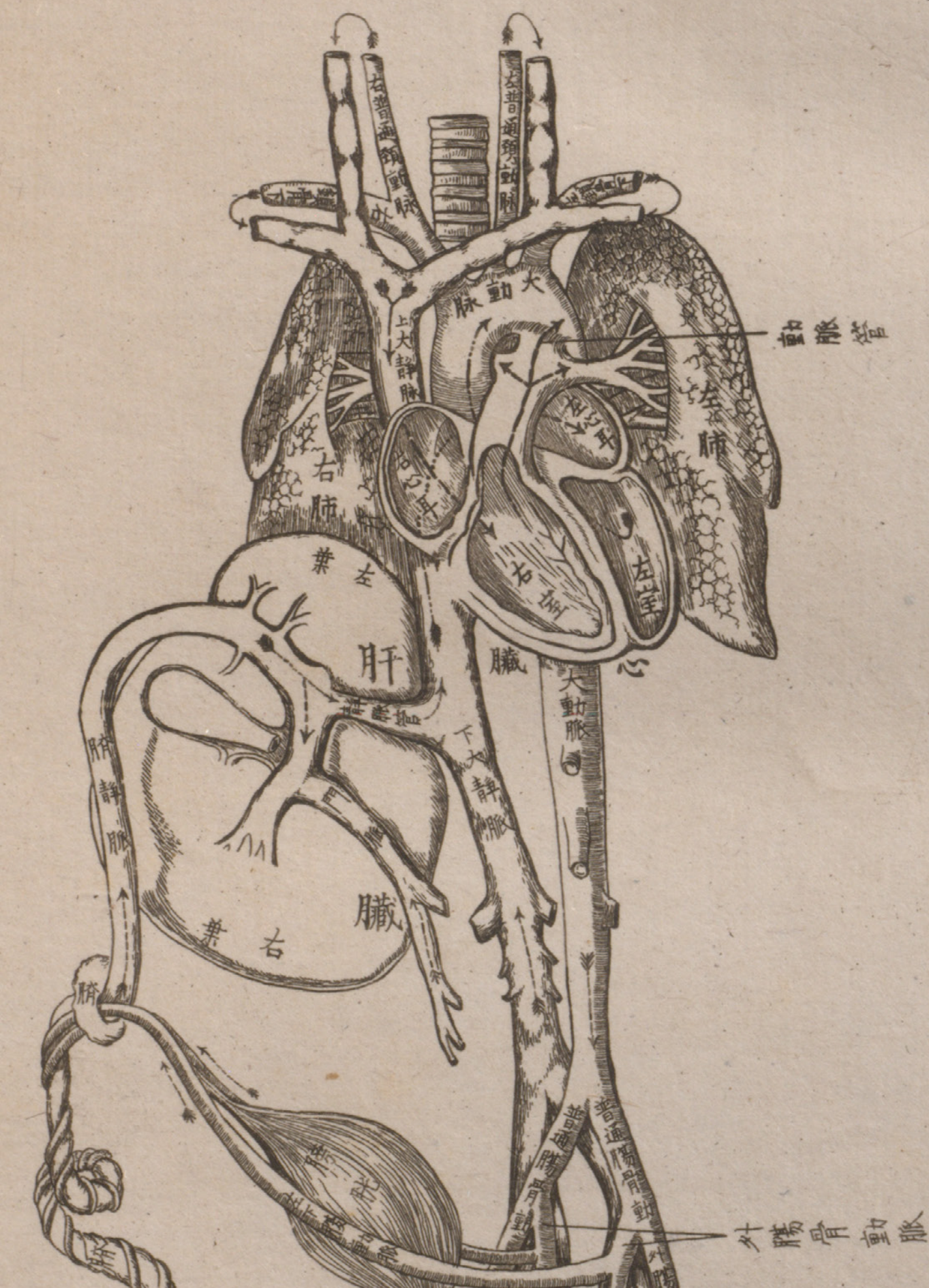


截開左心耳及左室之圖

其前壁ヲ除キ示ス

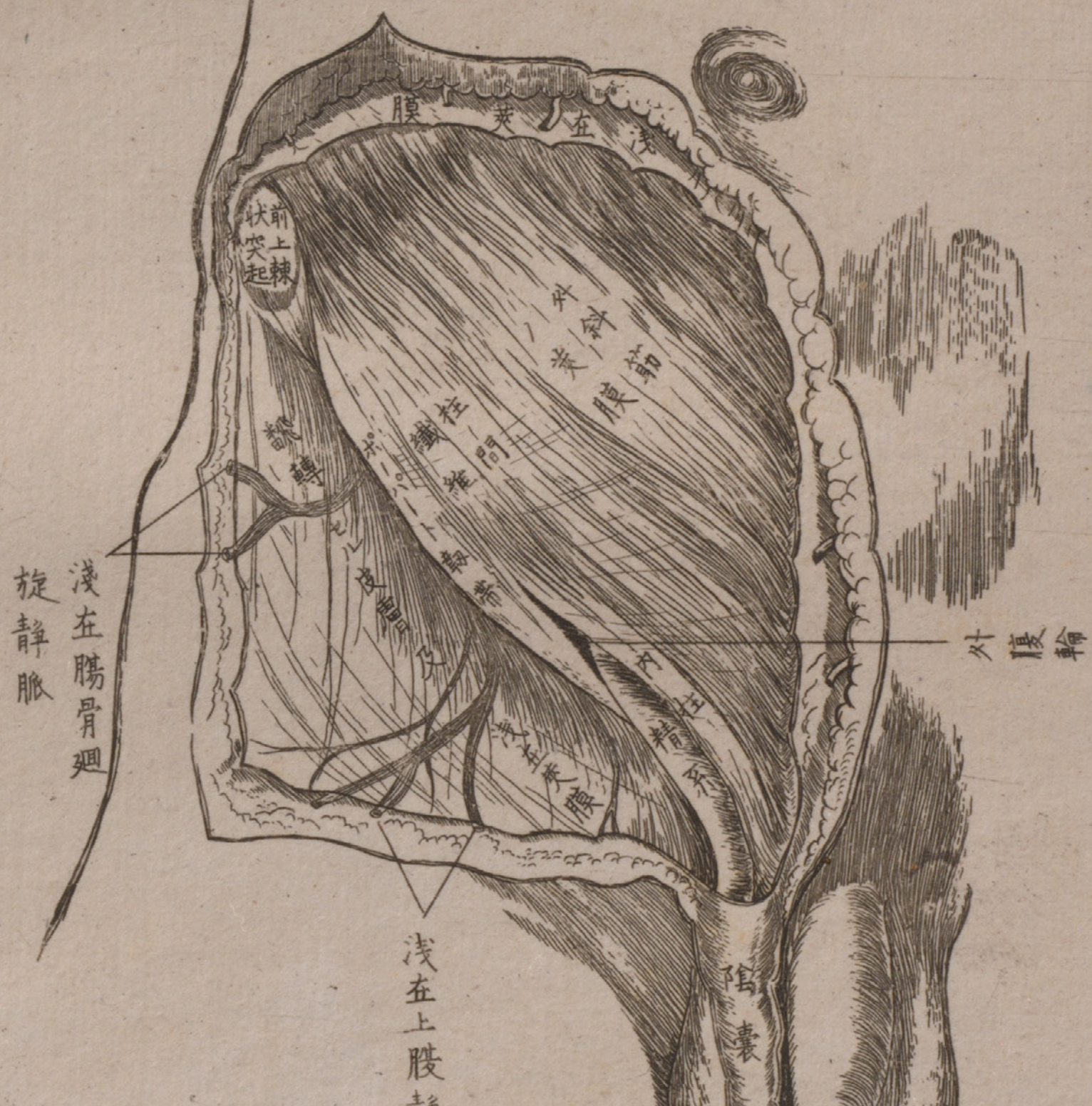


胎児血運之樣式


大動脈
上大静脈
動脈管
右肺
左肺
右室
左室
心
左葉
肝
臓
右葉
下大静脈
臍静脈
大動脈
普通腸骨動脈
外腸骨動脈
臍
帯
胎
盤

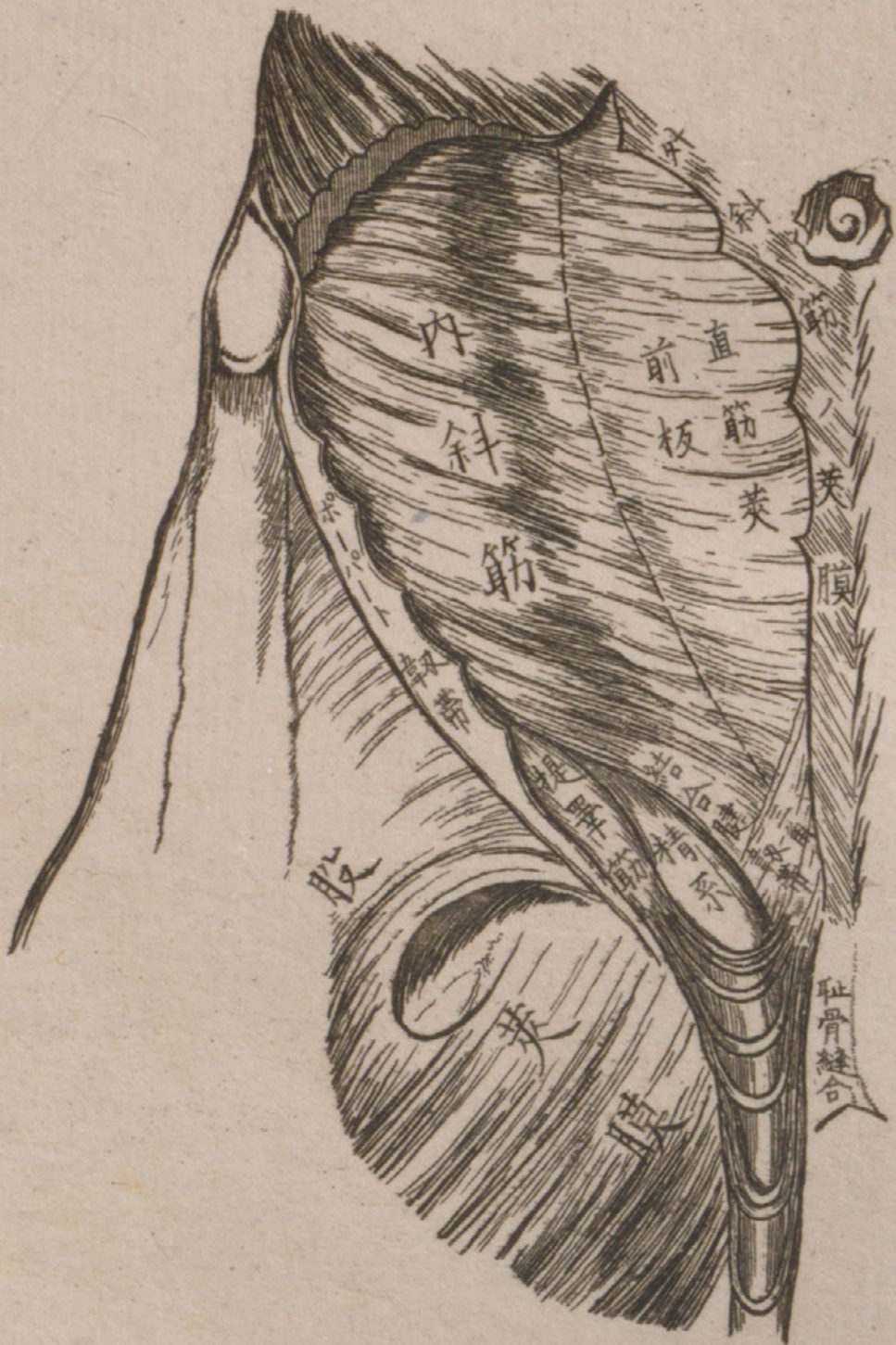
鼡蹊脫腸之圖

淺解剖



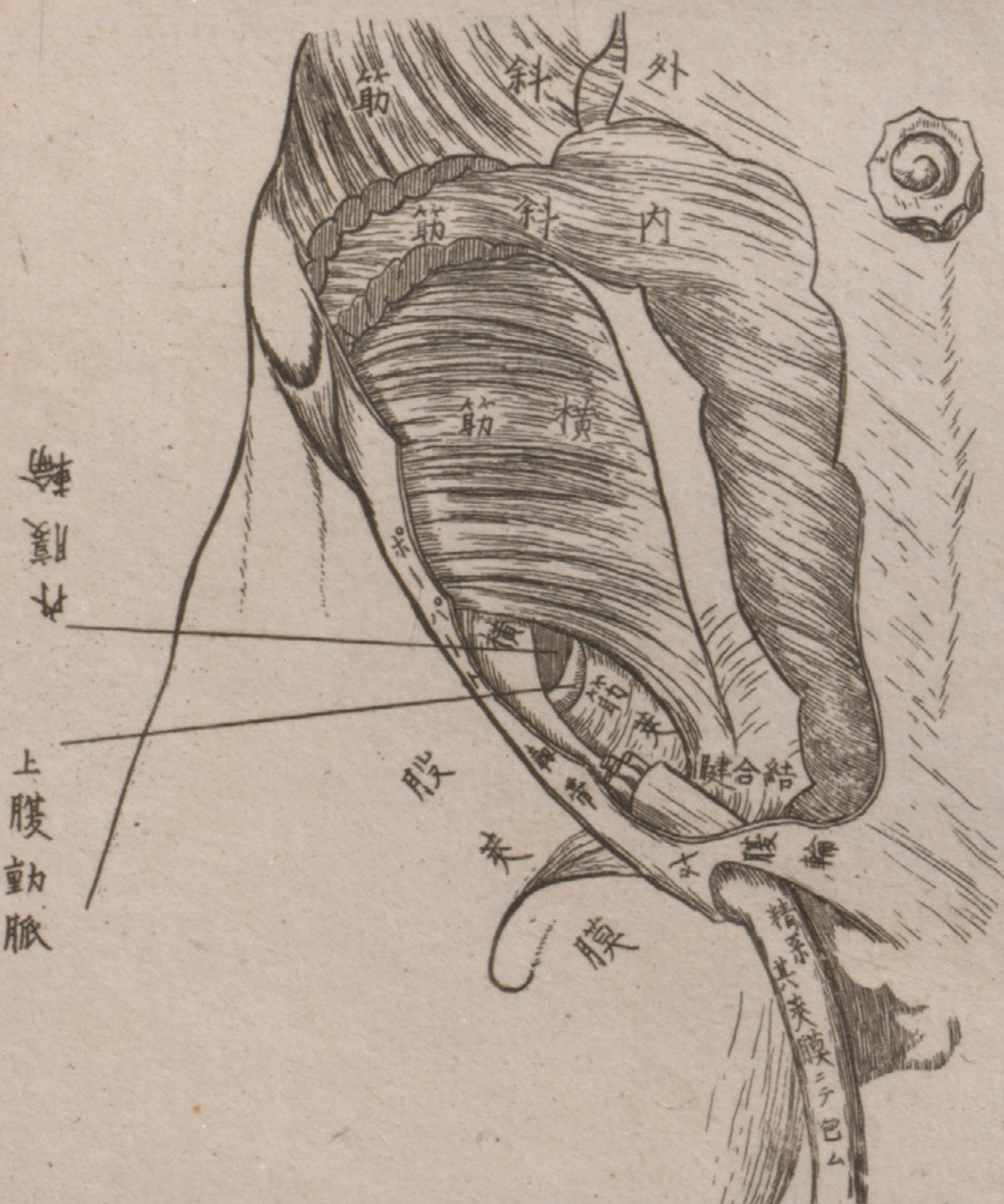
鼡蹊脫腸之圖

内斜筋提睾筋及精系ヲ示ス



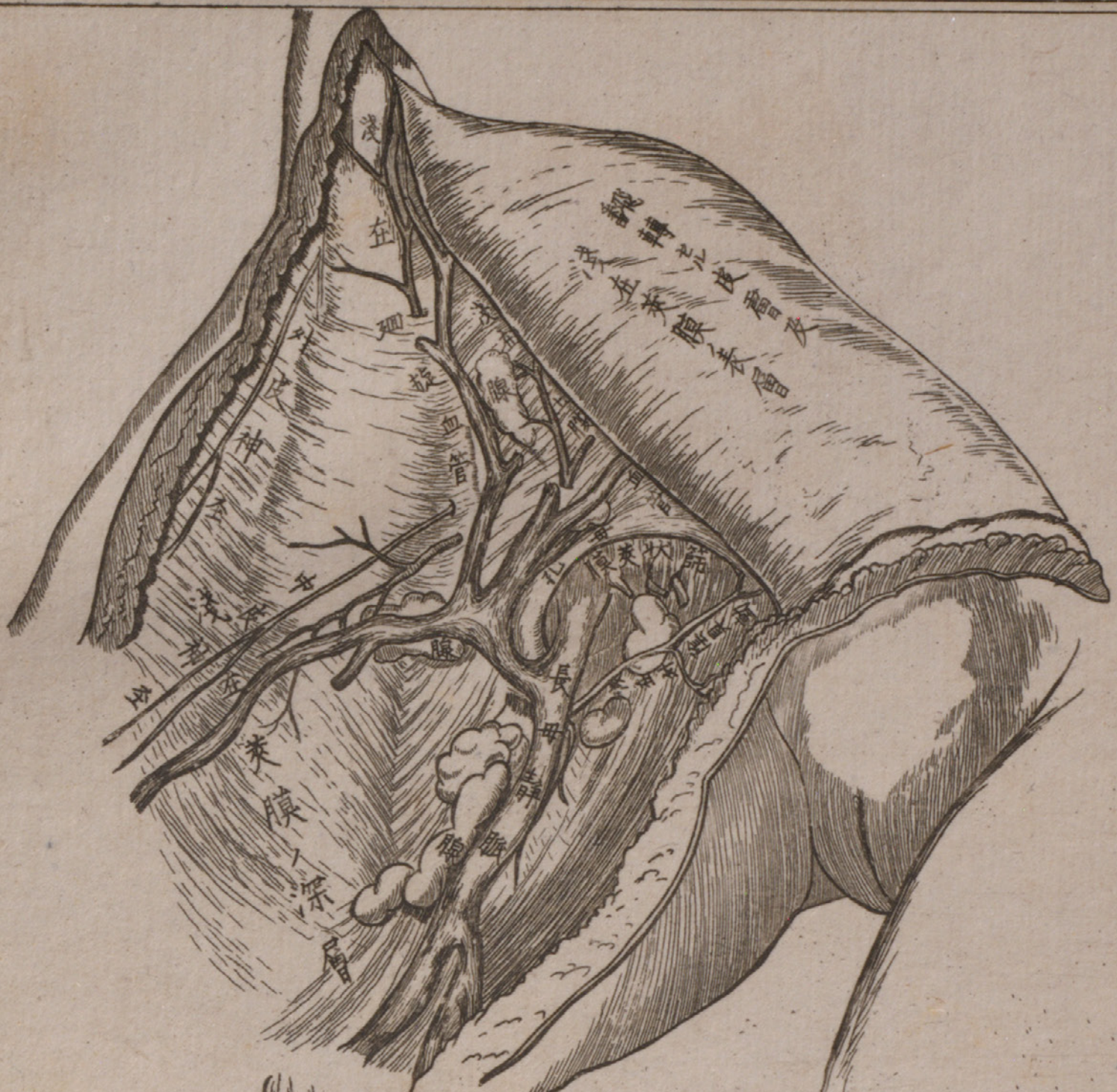
同圖

横筋横筋莢内膜輪ヲ示ス



股脫腸之圖

浅解剖



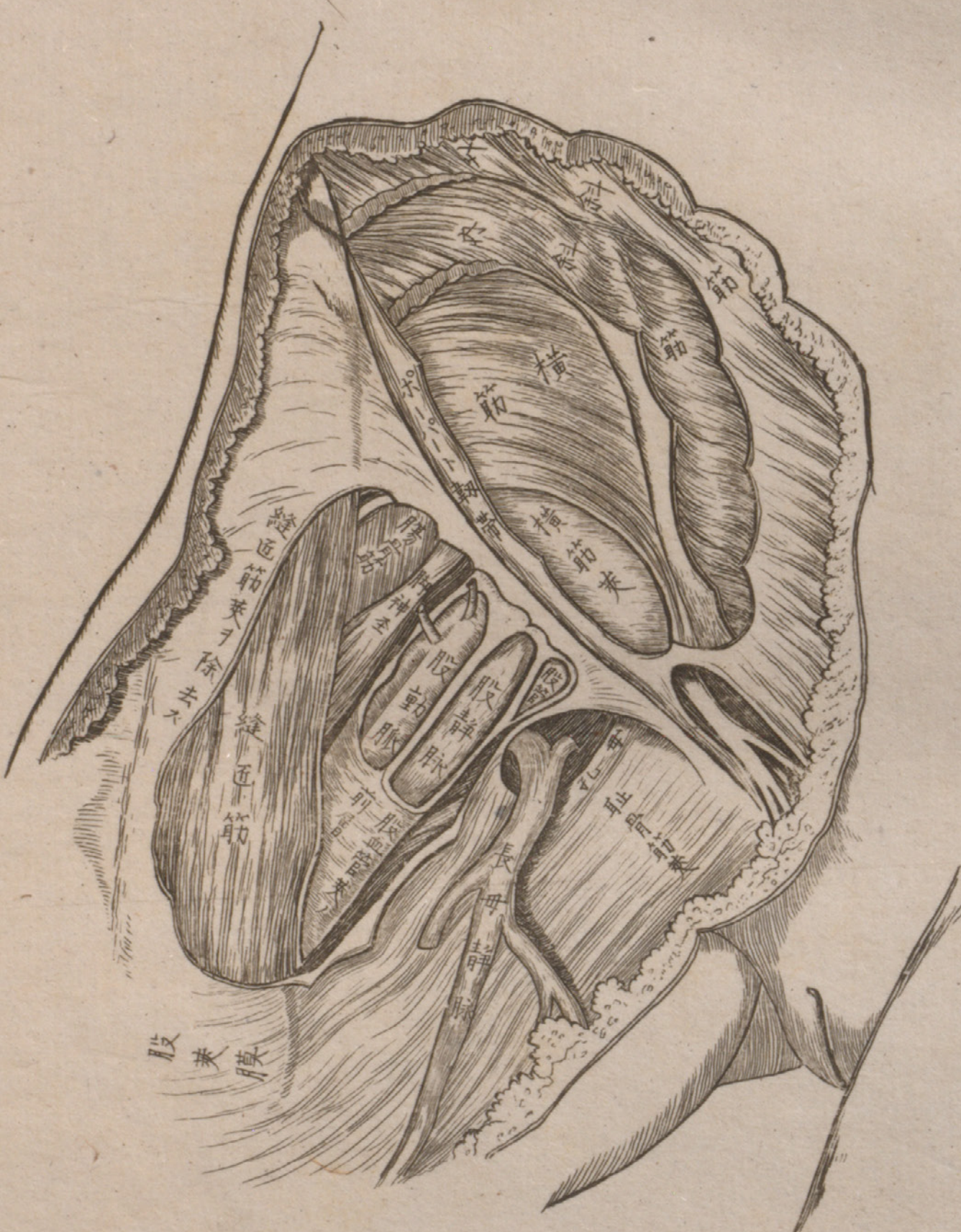
同圖

股莢膜及毋孔ヲ示ス



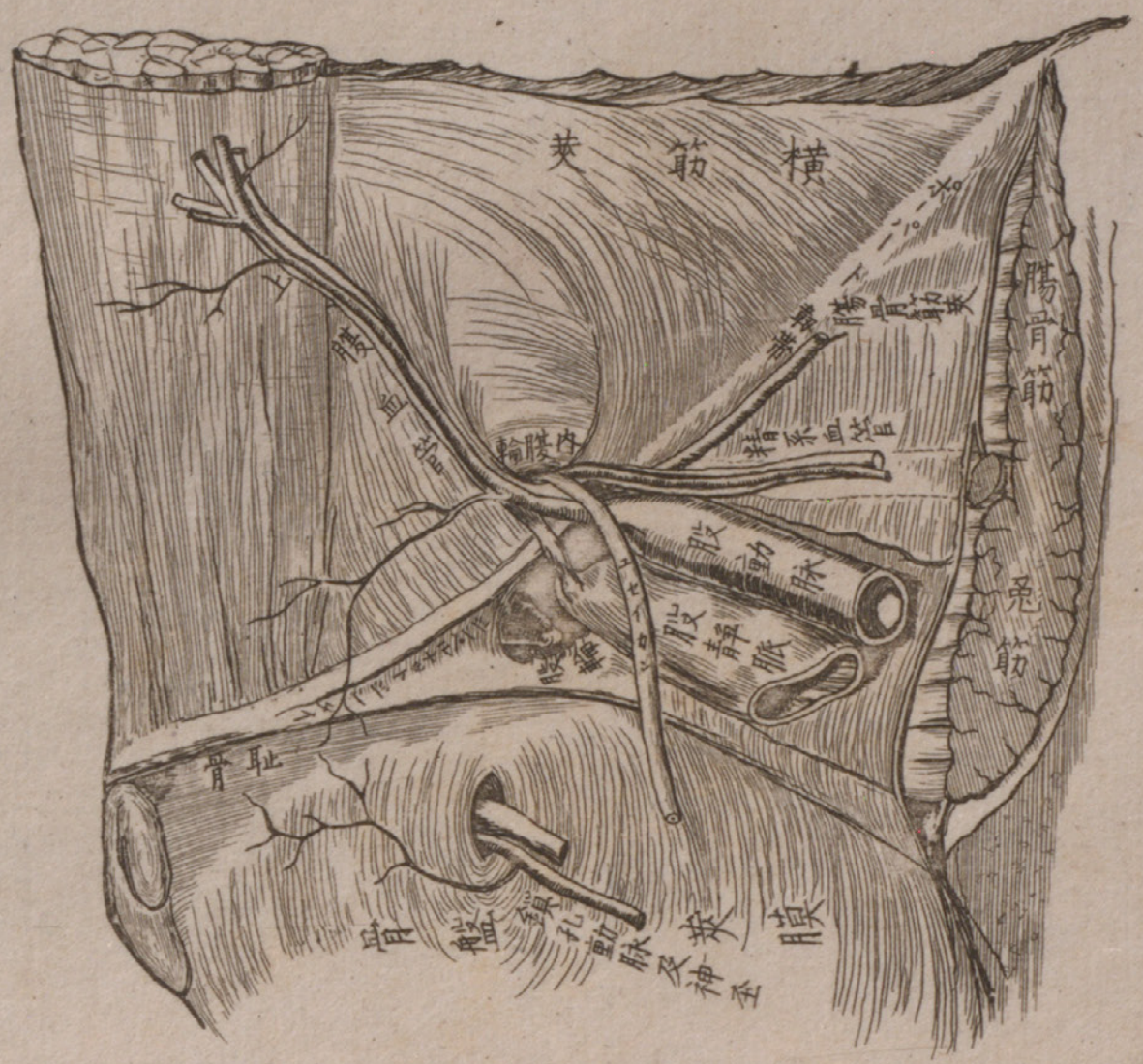
股脱腸之圖

縫匠筋莢ヲ除キ股血管莢及股管ヲ示ス



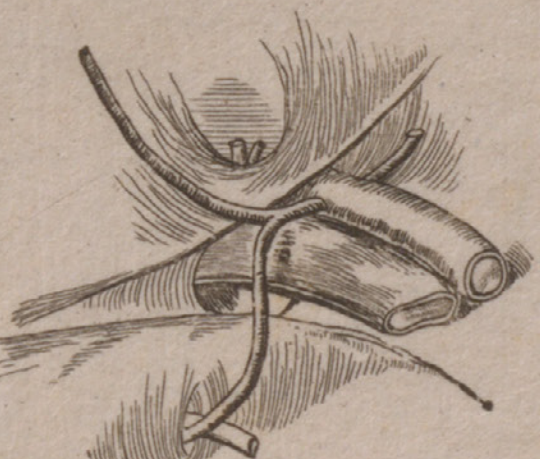
脱腸之圖

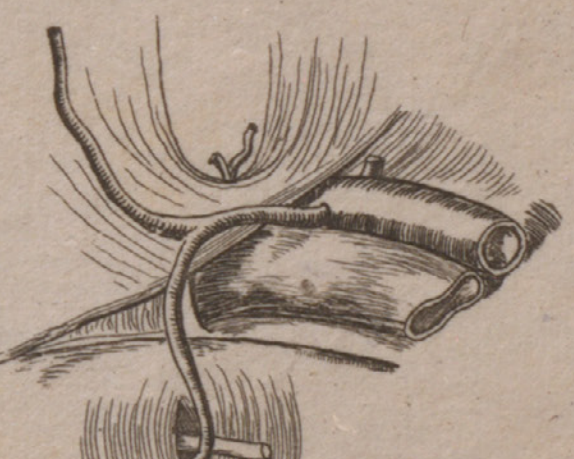
股輪及内腰輪ノ関係ヲ腰内ノ右側ヨリ見ルヲ示ス



鎖孔動脈之圖

其起根及經過ノ変異ヲ示ス





文海堂製本翻譯醫書略目録

目録

文海堂蔵

目錄

皮下注射要畧　同譯　全一冊

撿脉新法　單涅兒氏原撰　森鼻宗次先生譯補　全一冊

全體新論　森鼻宗次纂譯　一冊出板

内科全書　森鼻宗次譯　三冊出板

新藥摘要　同譯　改正全四冊

對症方選　高橋正純輯　横本全四冊

備急消毒表　同撰　一枚摺

文海堂藏

目録

文海堂藏

書名	著譯者	冊數
生理訓蒙	獨逸國惠美麗氏著　日本菅野虎太譯	全三冊
用藥須知	池田一松輯	全一冊
華氏解剖摘要	ハルツホウルン氏著　村上典表譯	小本全九冊　圖式一冊
華氏有機化學	同譯	全一冊
華氏化學書	同譯	全四冊
虎烈刺病論	高橋正純編輯	全一冊
體液成分篇	松尾耕三編輯	全一冊

明治九年一月十二日　版權免許

著者出版　敦賀縣大野士族　松村矩明

發兌書肆

大阪書林　前川善兵衛
同　淺井吉兵衛
同　中島德兵衛
同　松邨九兵衛
東京書林　島村利助